

Dr. FRANQUET
Img: 24
Anatomy: Boulet
View: Latéral
Lat: PD

Vet Rec:
TAYOL NICOLAS, FERRARI VH SASSENBROEK Z
Cheval
Acq Dt: 06/02/2025
Acq Tm: 17:03

PD

D



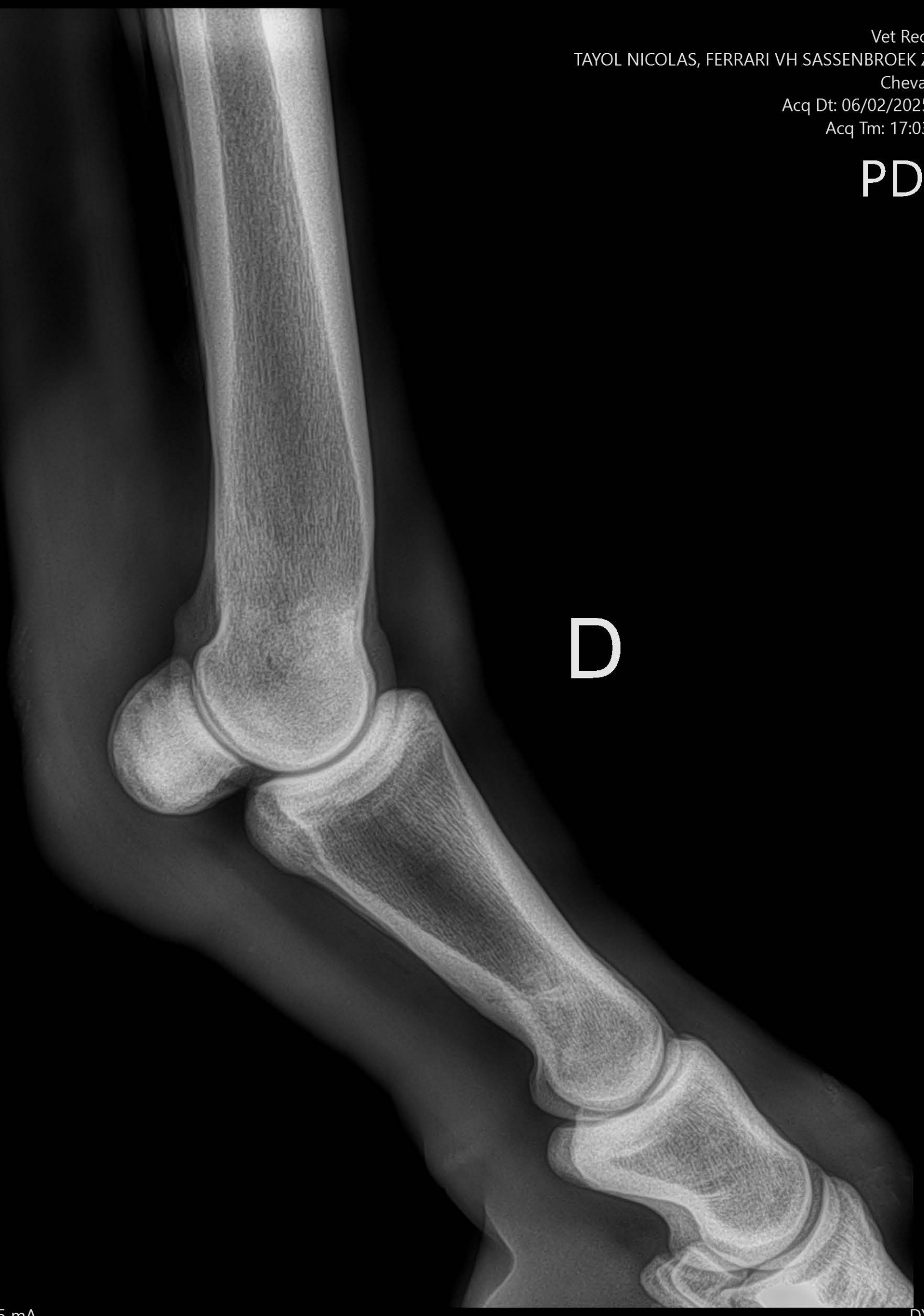

Dr. FRANQUET
Img: 25
Anatomy: Boulet
View: DP
Lat: PD

Vet Rec:
TAYOL NICOLAS, FERRARI VH SASSENBROEK Z
Cheval
Acq Dt: 06/02/2025
Acq Tm: 17:04

PD

D

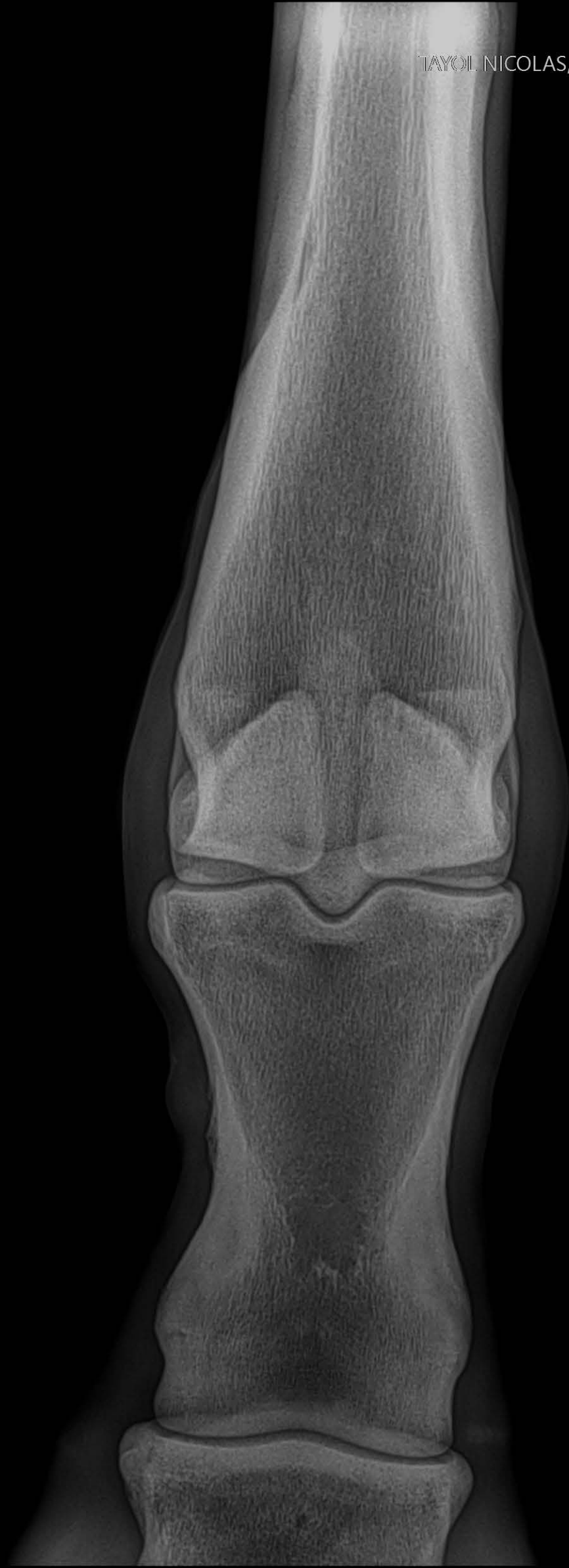

Dr. FRANQUET
Img: 26
Anatomy: Boulet
View: DLPMO
Lat: PD

Vet Rec:
TAYOL NICOLAS, FERRARI VH SASSENBROEK Z
Cheval
Acq Dt: 06/02/2025
Acq Tm: 17:05

PD

D

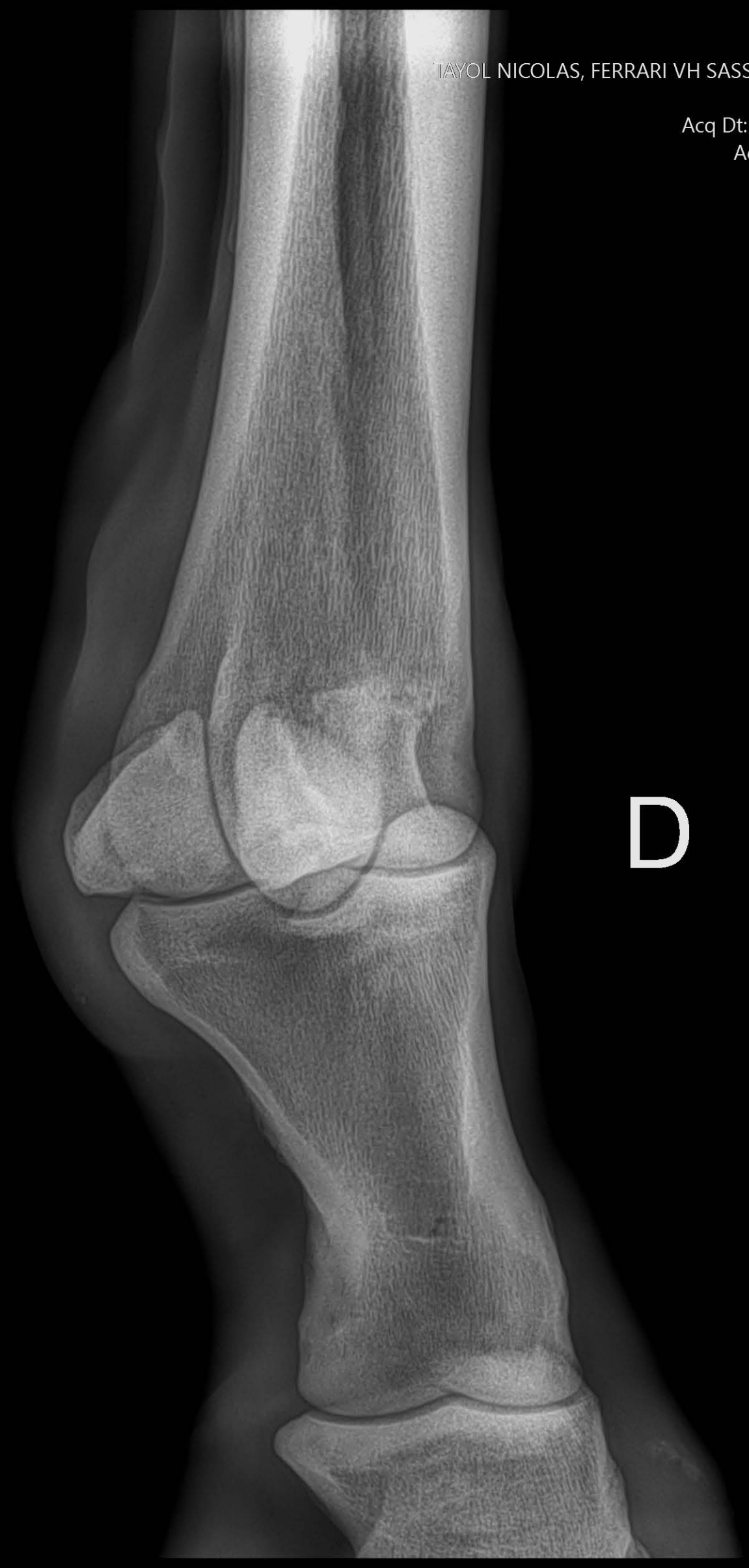

Dr. FRANQUET
Img: 27
Anatomy: Boulet
View: DMPLO
Lat: PD

Vet Rec:
TAYOL NICOLAS, FERRARI VH SASSENBROEK Z
Cheval
Acq Dt: 06/02/2025
Acq Tm: 17:05

PD

D



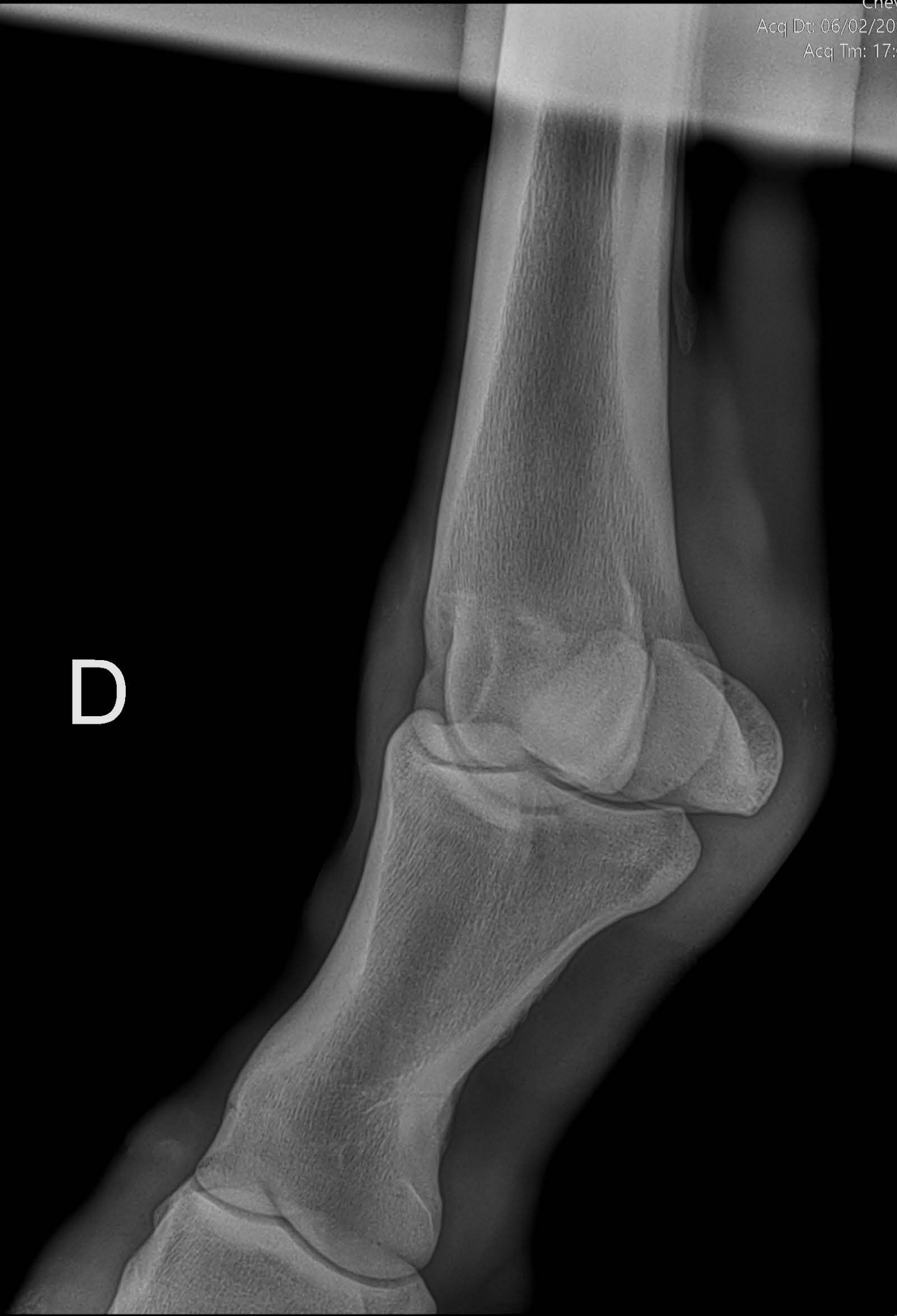

Dr. FRANQUET
Img: 28
Anatomy: Carpe
View: Latéral
Lat: AD

Vet Rec:
TAYOL NICOLAS, FERRARI VH SASSENBROEK Z
Cheval
Acq Dt: 06/02/2025
Acq Tm: 17:07

AD

D

Dr. FRANQUET
Img: 1
Anatomy: Pied
View: Latéral
Lat: AG

Vet Rec:
TAYOL NICOLAS, FERRARI VH SASSENBROEK Z
Cheval
Acq Dt: 06/02/2025
Acq Tm: 16:48

G



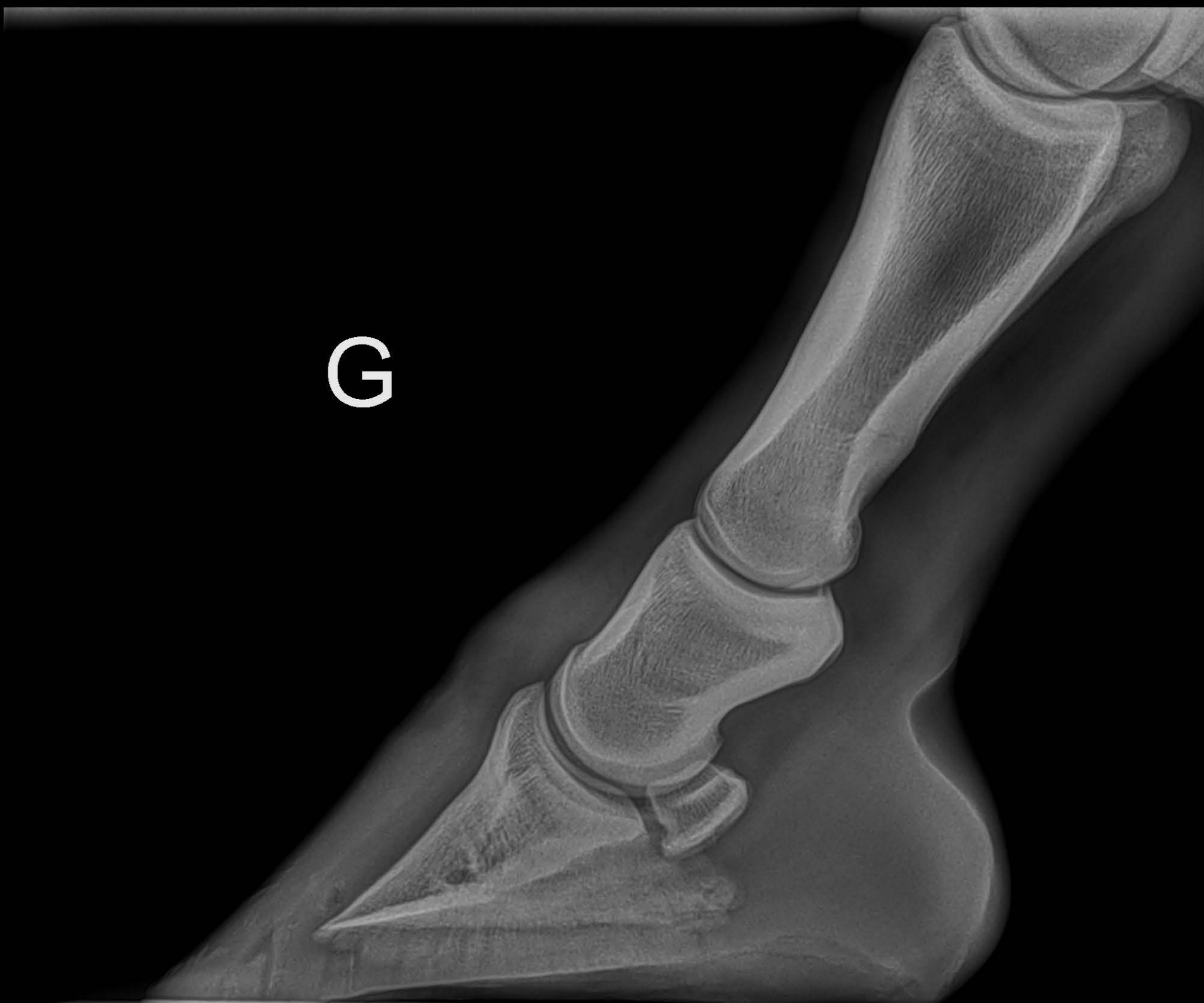

76 kVp 1,6 mAs 15 mA

DX

Dr. FRANQUET
Img: 2
Anatomy: Pied
View: DP
Lat: AG

Vet Rec:
TAYOL NICOLAS, FERRARI VH SASSENBROEK Z
Cheval
Acq Dt: 06/02/2025
Acq Tm: 16:50



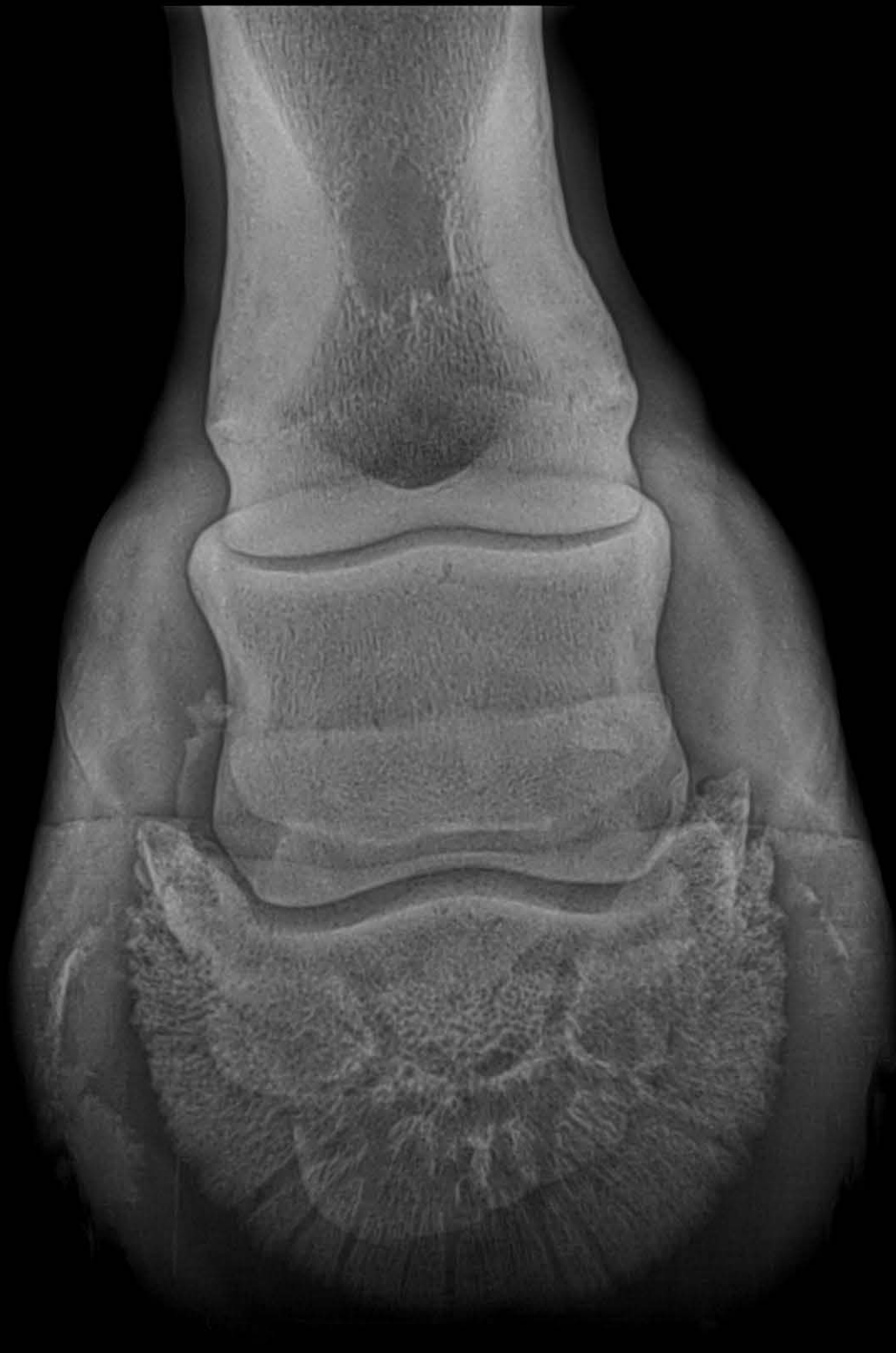

G

Dr. FRANQUET
Img: 3
Anatomy: Boulet
View: Latéral
Lat: AG

Vet Rec:
TAYOL NICOLAS, FERRARI VH SASSENBROEK Z
Cheval
Acq Dt: 06/02/2025
Acq Tm: 16:51

AG

G

Dr. FRANQUET
Img: 4
Anatomy: Boulet
View: DP
Lat: AG

Vet Rec:
TAYOL NICOLAS, FERRARI VH SASSENBROEK Z
Cheval
Acq Dt: 06/02/2025
Acq Tm: 16:51

AG

G

Dr. FRANQUET
Img: 6
Anatomy: Carpe
View: DP
Lat: AG

Vet Rec:
TAYOL NICOLAS, FERRARI VH SASSENBROEK Z
Cheval
Acq Dt: 06/02/2025
Acq Tm: 16:52

AG

G

Dr. FRANQUET
Img: 7
Anatomy: Carpe
View: Latéral
Lat: AG

Vet Rec:
TAYOL NICOLAS, FERRARI VH SASSENBROEK Z
Cheval
Acq Dt: 06/02/2025
Acq Tm: 16:52

AG

G

Dr. FRANQUET
Img: 8
Anatomy: Boulet
View: Latéral
Lat: PG

Vet Rec:
TAYOL NICOLAS, FERRARI VH SASSENBROEK Z
Cheval
Acq Dt: 06/02/2025
Acq Tm: 16:53

G

Dr. FRANQUET
Img: 9
Anatomy: Boulet
View: DP
Lat: PG

Vet Rec:
TAYOL NICOLAS, FERRARI VH SASSENBROEK Z
Cheval
Acq Dt: 06/02/2025
Acq Tm: 16:54

PG



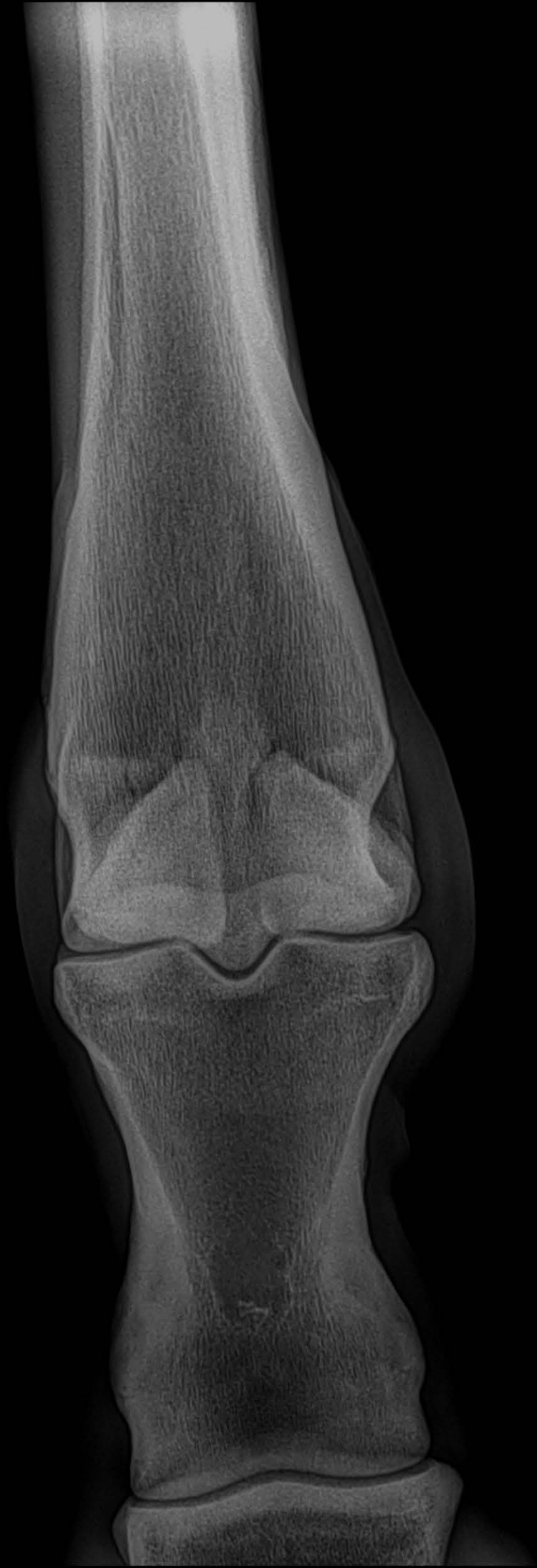

G

Dr. FRANQUET
Img: 10
Anatomy: Tarse
View: Latéral
Lat: PG

Vet Rec:
TAYOL NICOLAS, FERRARI VH SASSENBROEK Z
Cheval
Acq Dt: 06/02/2025
Acq Tm: 16:54

G

PG

80 kVp 1,6 mAs 15 mA

DX



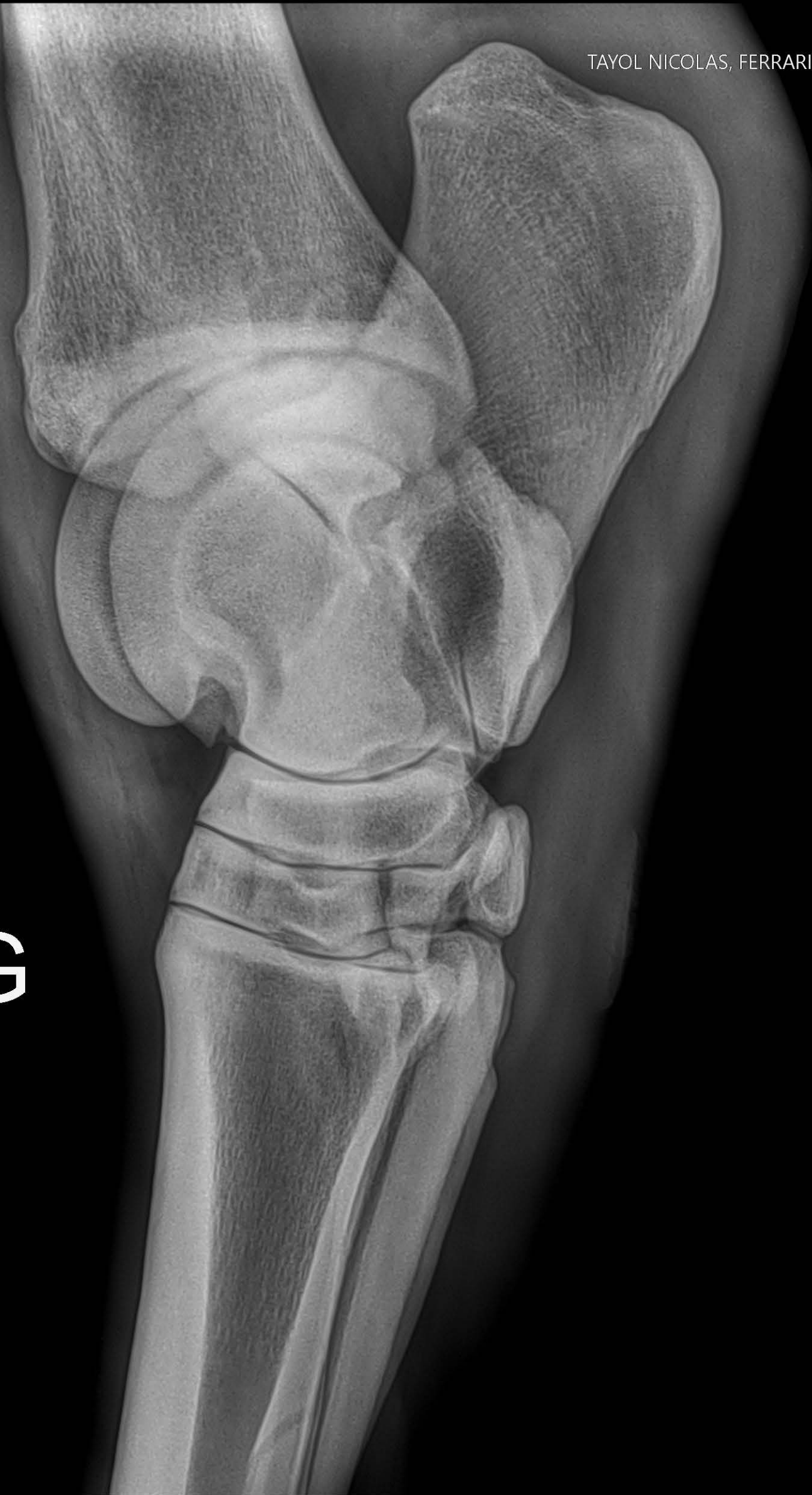

Dr. FRANQUET
Img: 11
Anatomy: Tarse
View: DP
Lat: PG

Vet Rec:
TAYOL NICOLAS, FERRARI VH SASSENBROEK Z
Cheval
Acq Dt: 06/02/2025
Acq Tm: 16:55

PG

G

Dr. FRANQUET
Img: 12
Anatomy: Grasset
View: Latéral
Lat: PG

Vet Rec:
TAYOL NICOLAS, FERRARI VH SASSENBOEK Z
Cheval
Acq Dt: 06/02/2025
Acq Tm: 16:55

G

PG

80 kVp 2 mAs 15 mA

DX

Dr. FRANQUET
Img: 15
Anatomy: Grasset
View: Caudo-crânial
Lat: PG

Vet Rec:
TAYOL NICOLAS, FERRARI VH SASSENBROEK Z
Cheval
Acq Dt: 06/02/2025
Acq Tm: 16:59



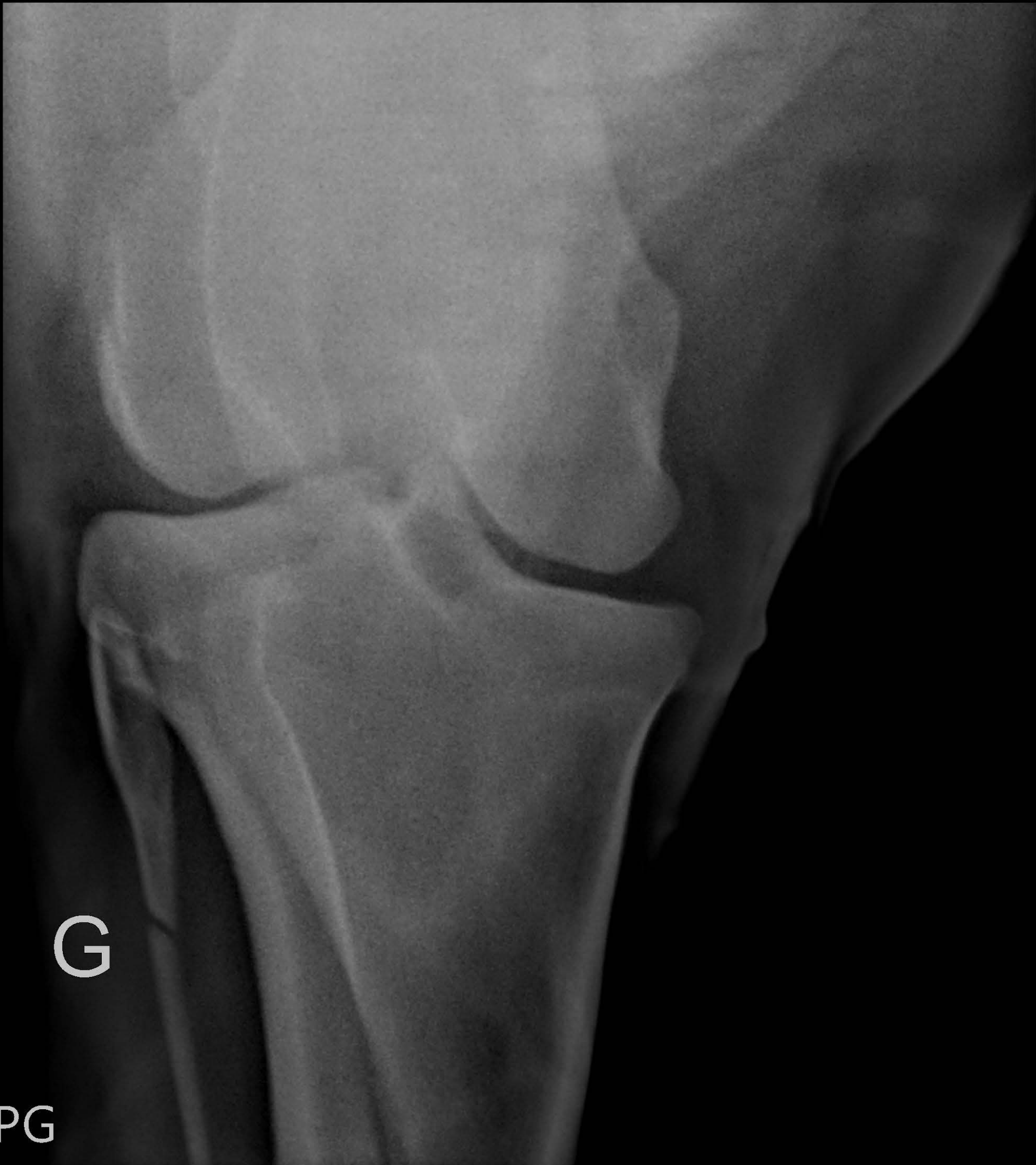

Dr. FRANQUET
Img: 16
Anatomy: Grasset
View: Caudo-crânial
Lat: PD

Vet Rec:
TAYOL NICOLAS, FERRARI VH SASSENBROEK Z
Cheval
Acq Dt: 06/02/2025
Acq Tm: 17:00



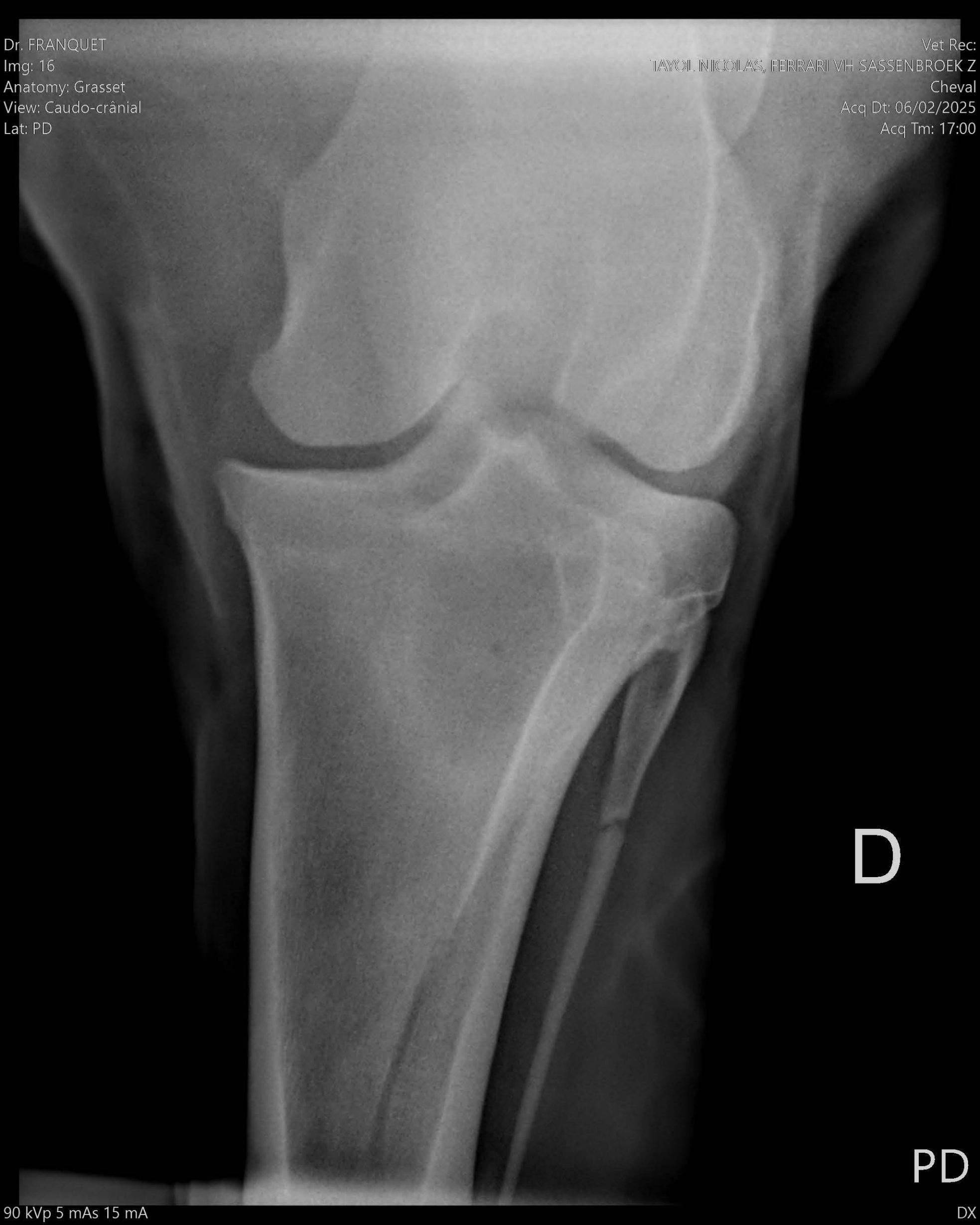

D

PD

Dr. FRANQUET
Im: 18
Anatomy: Grasset
View: Latéral
Lat PD

Vet Rec:
TAYOL NICOLAS, FERRARI VH SASSENBROEK Z
Cheval
Acq Dt: 06/02/2025
Acq Tm: 17:01



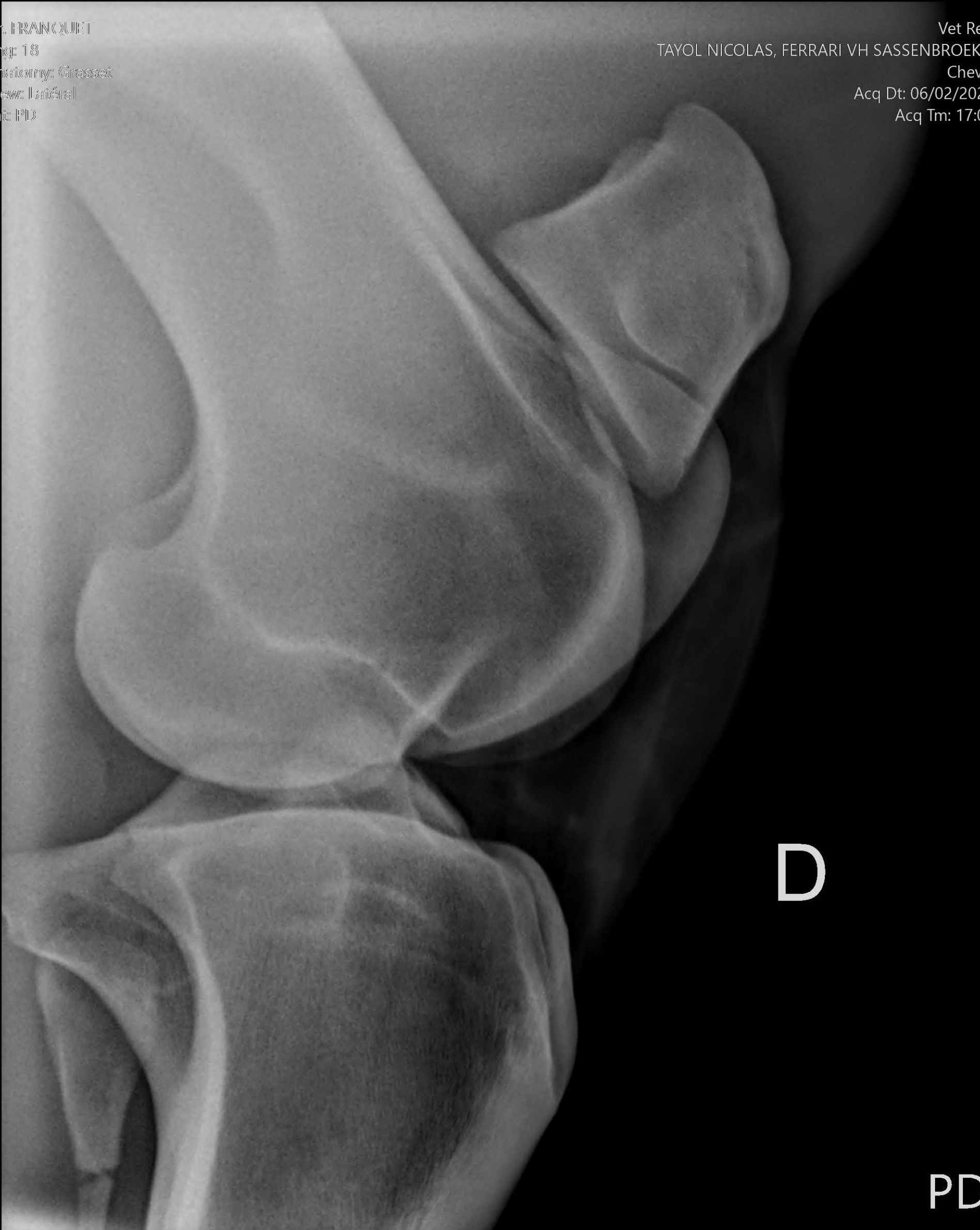

D

PD

Dr. FRANQUET
Img: 21
Anatomy: Tarse
View: Latéral
Lat: PD

Vet Rec:
TAYOL NICOLAS, FERRARI VH SASSENBOEK Z
Cheval
Acq Dt: 06/02/2025
Acq Tm: 17:02



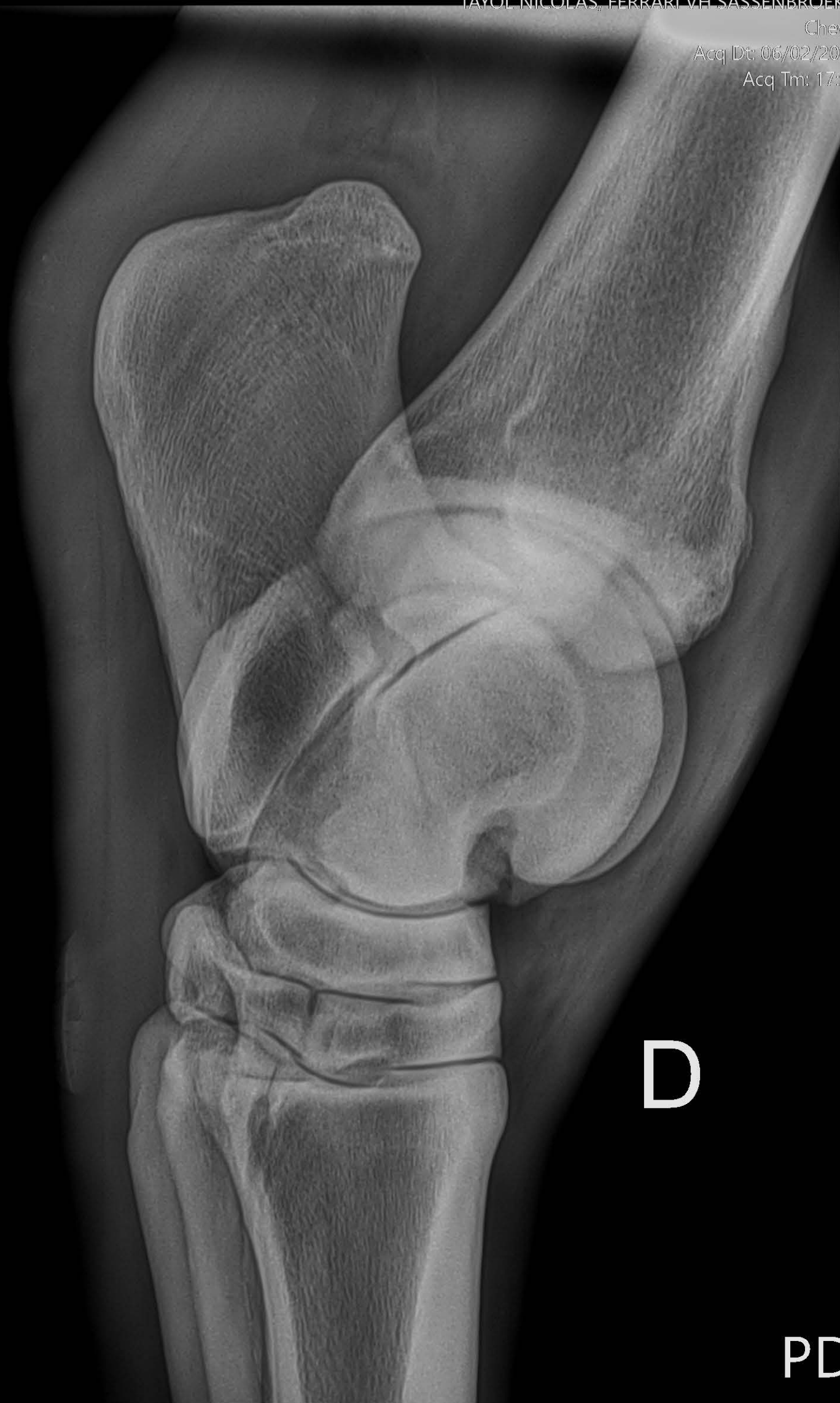

Dr. FRANQUET
Img: 23
Anatomy: Tarse
View: DP
Lat: PD

Vet Rec:
TAYOL NICOLAS, FERRARI VH SASSENBROEK Z
Cheval
Acq Dt: 06/02/2025
Acq Tm: 17:03

PD

D



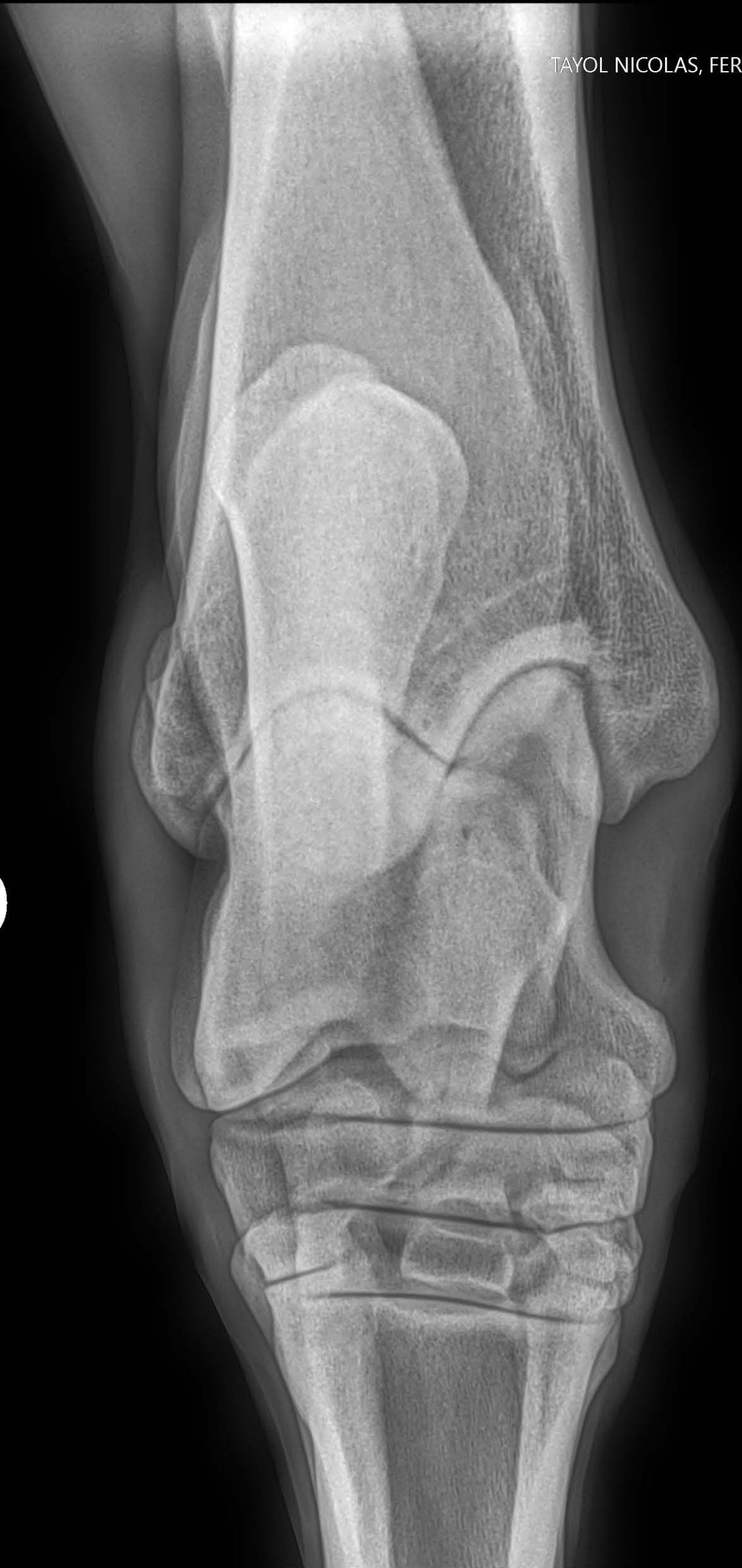

Dr. FRANQUET
Img: 34
Anatomy: Pied
View: DP
Lat: AD

Vet Rec:
TAYOL NICOLAS, FERRARI VH SASSENBROEK Z
Cheval
Acq Dt: 06/02/2025
Acq Tm: 17:13

D

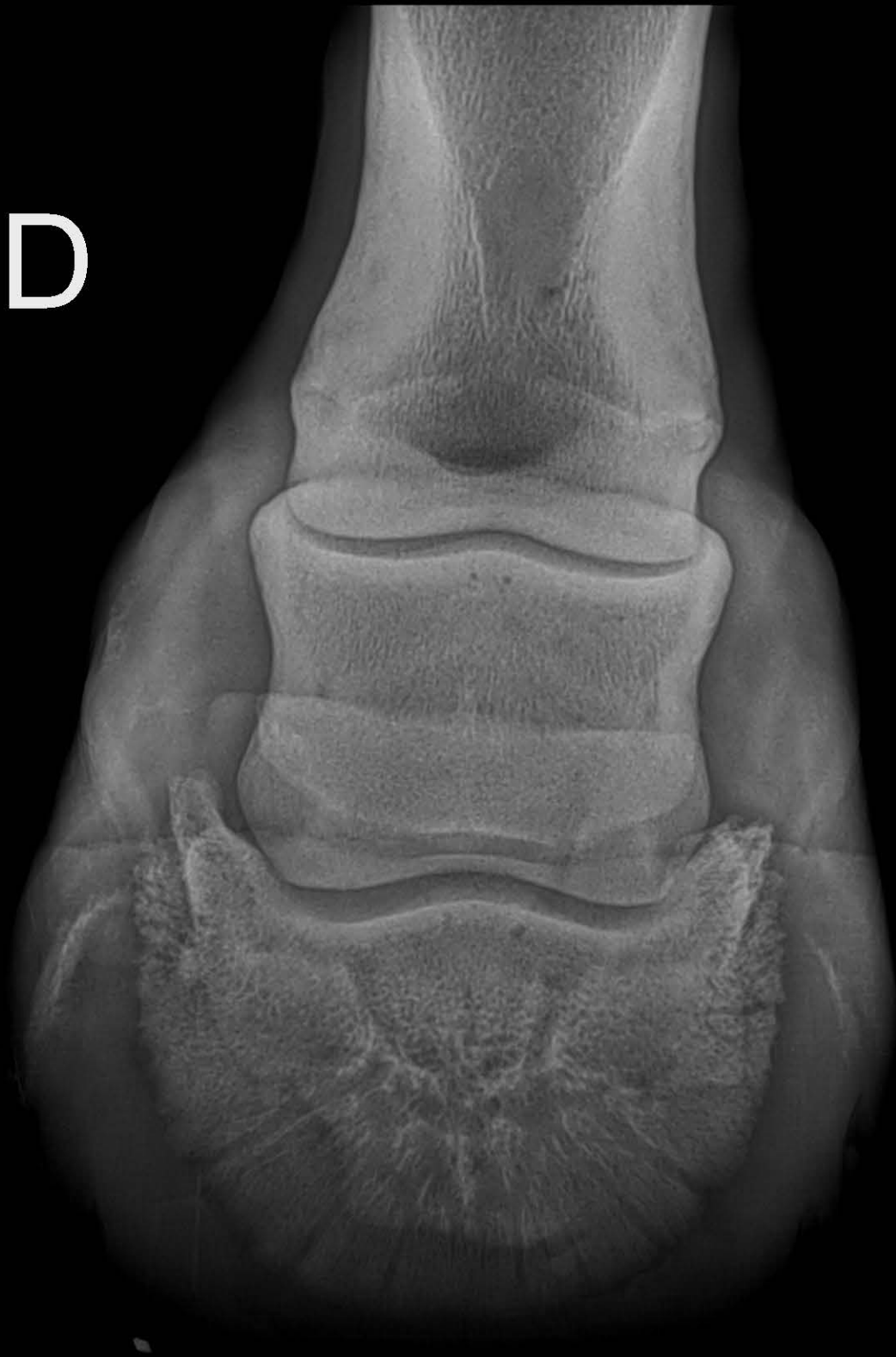

76 kVp 1,6 mAs 15 mA

DX

Dr. FRANQUET
Img: 35
Anatomy: Garrot
View: Latéral gauche
Lat: U

Vet Rec:
TAYOL NICOLAS, FERRARI VH SASSENBROEK Z
Cheval
Acq Dt: 06/02/2025
Acq Tm: 17:14



Dr. FRANQUET
Img: 36
Anatomy: Rachis thoracique
View: Latéral gauche
Lat: U

Vet Rec:
TAYOL NICOLAS, FERRARI VH SASSENBROEK Z
Cheval
Acq Dt: 06/02/2025
Acq Tm: 17:14



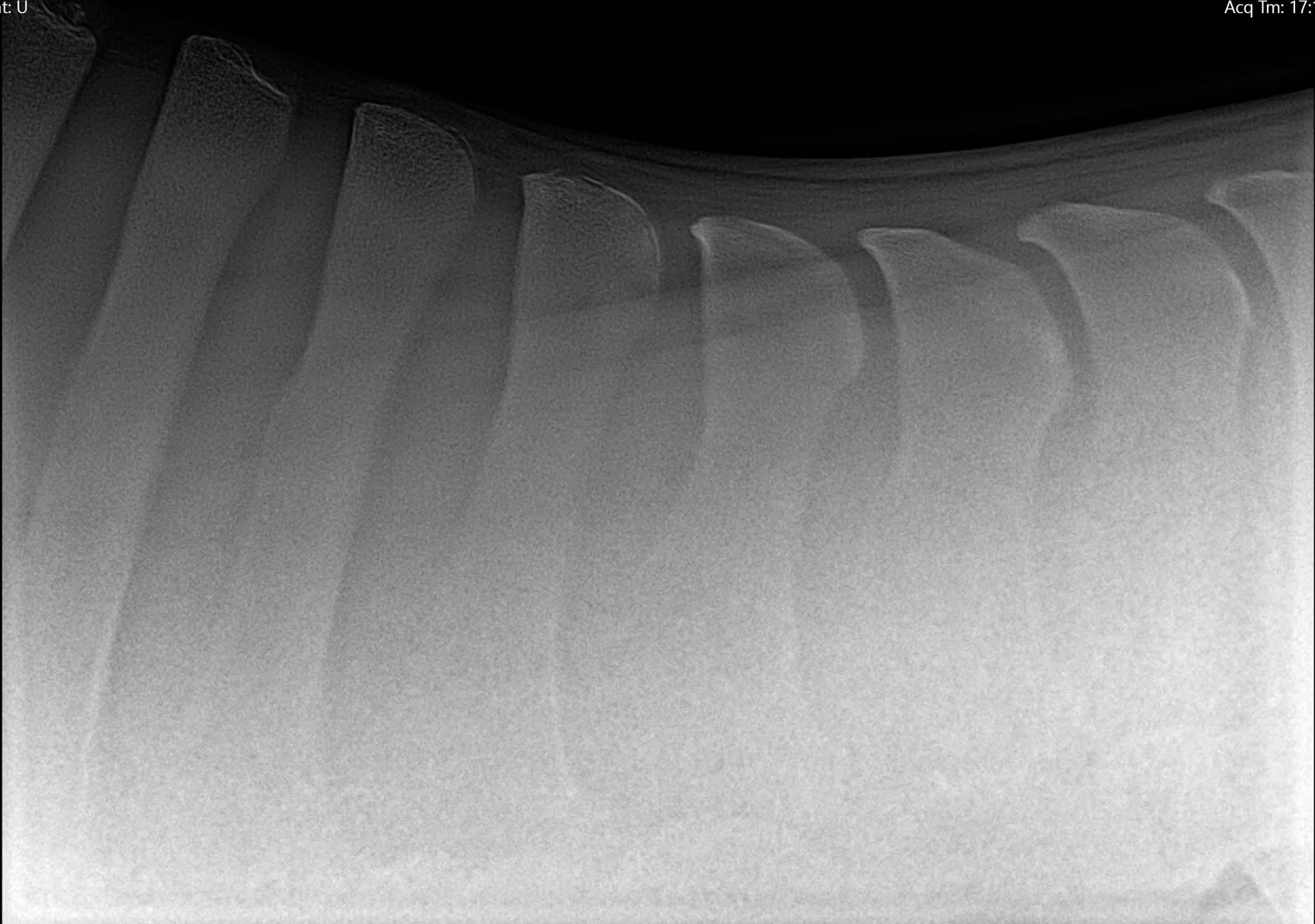

Dr. FRANQUET
Img: 37
Anatomy: Rachis thoracique
View: Latéral gauche
Lat: U

Vet Rec:
TAYOL NICOLAS, FERRARI VH SASSENBROEK Z
Cheval
Acq Dt: 06/02/2025
Acq Tm: 17:15



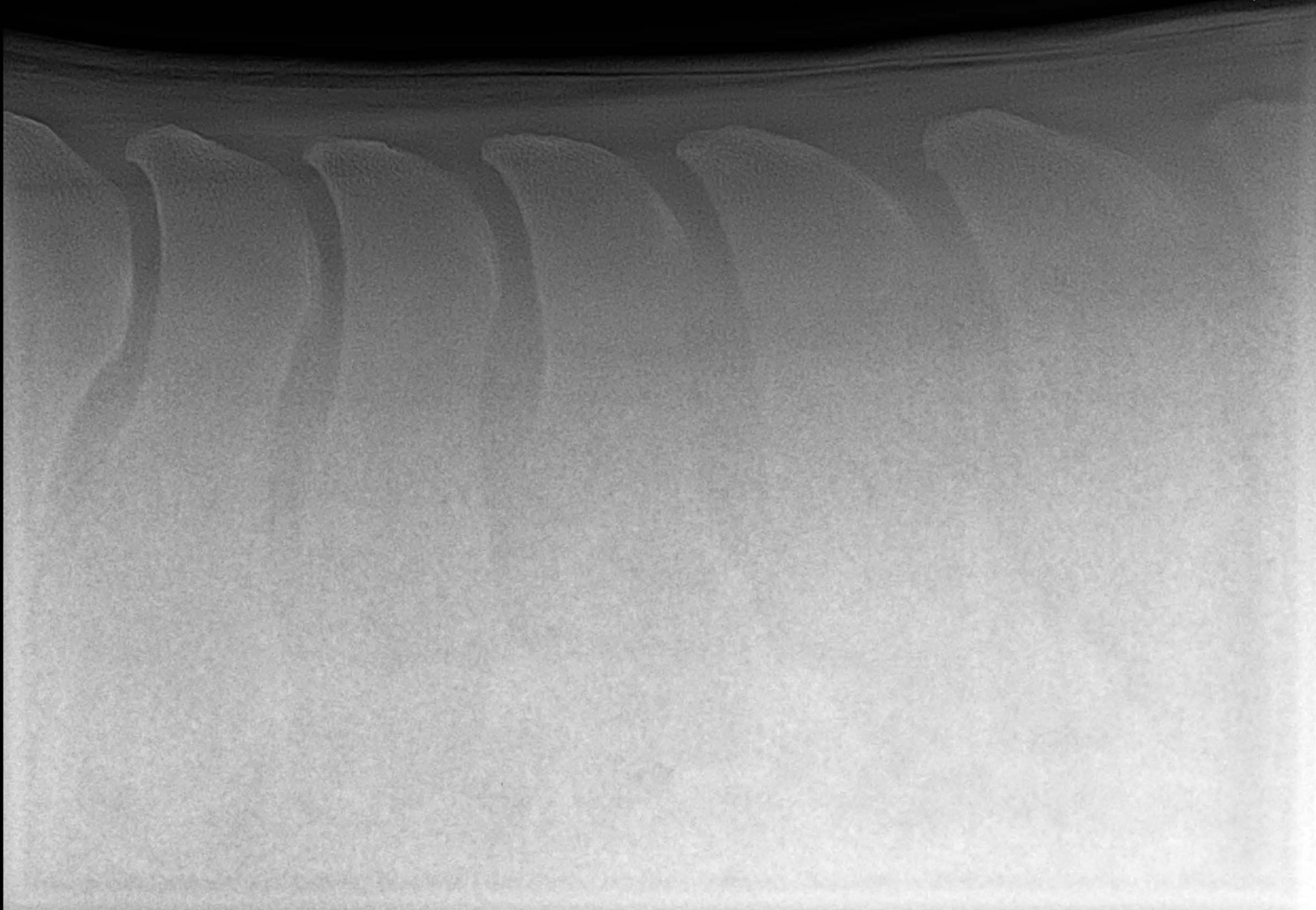

Dr. FRANQUET
Img: 38
Anatomy: Rachis lombaire
View: Latéral gauche
Lat: U

Vet Rec:
TAYOL NICOLAS, FERRARI VH SASSENBROEK Z
Cheval
Acq Dt: 06/02/2025
Acq Tm: 17:15

Dr. FRANQUET
Img: 39
Anatomy: Rachis Cervical Ant
View: latéral gauche
Lat: U

Vet Rec:
TAYOL NICOLAS, FERRARI VH SASSENBROEK Z
Cheval
Acq Dt: 06/02/2025
Acq Tm: 17:17

Dr. FRANQUET
Img: 40
Anatomy: Rachis Cervical Ant
View: Latéral gauche
Lat: U

Vet Rec:
TAYOL NICOLAS, FERRARI VH SASSENBOEK Z
Cheval
Acq Dt: 06/02/2025
Acq Tm: 17:18



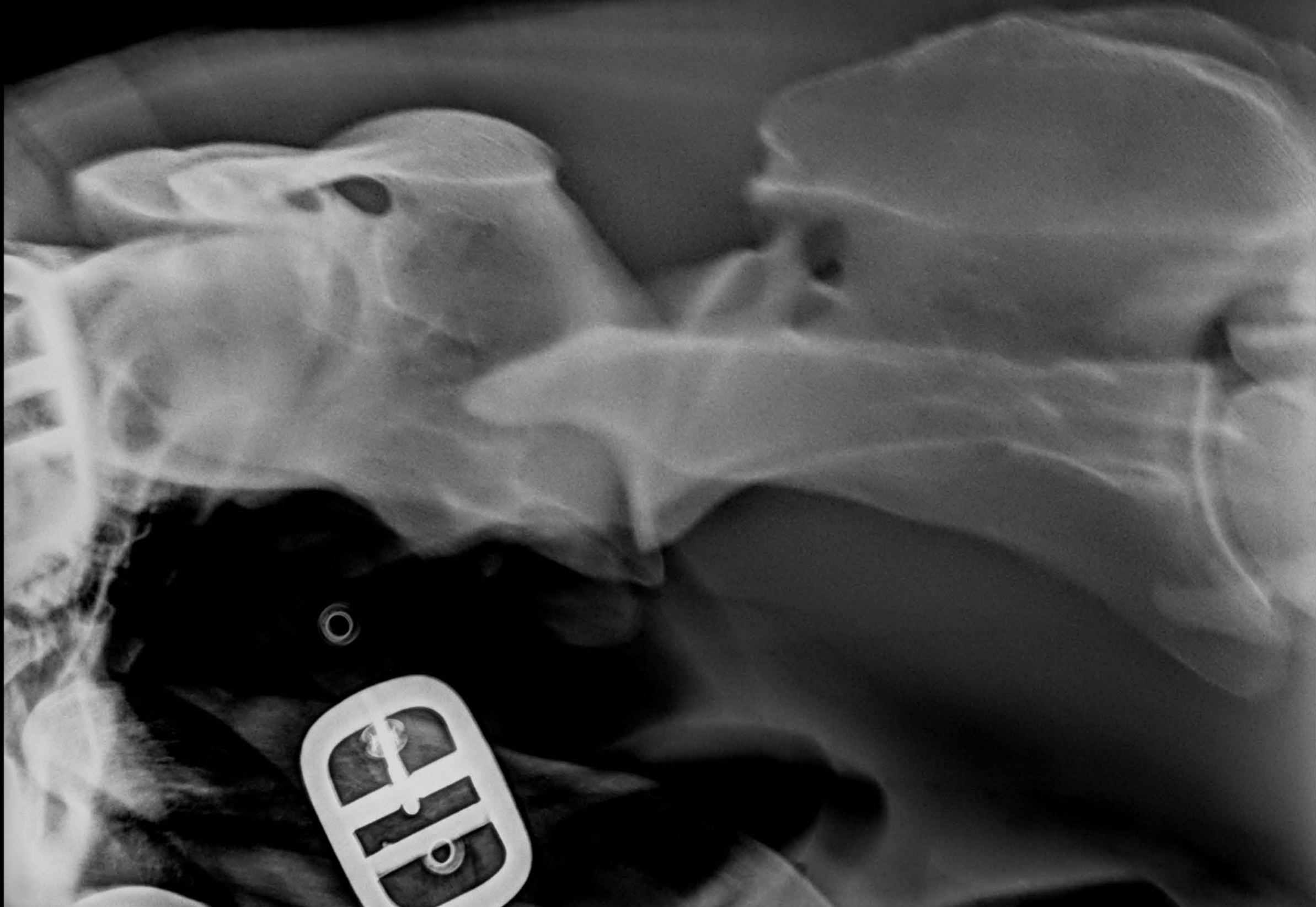

Dr. FRANQUET
Img: 41
Anatomy: Rachis Cervical Ant
View: Latéral gauche
Lat: U

Vet Rec:
TAYOL NICOLAS, FERRARI VH SASSENBROEK Z
Cheval
Acq Dt: 06/02/2025
Acq Tm: 17:18

90 kVp 1 mAs 15 mA

DX



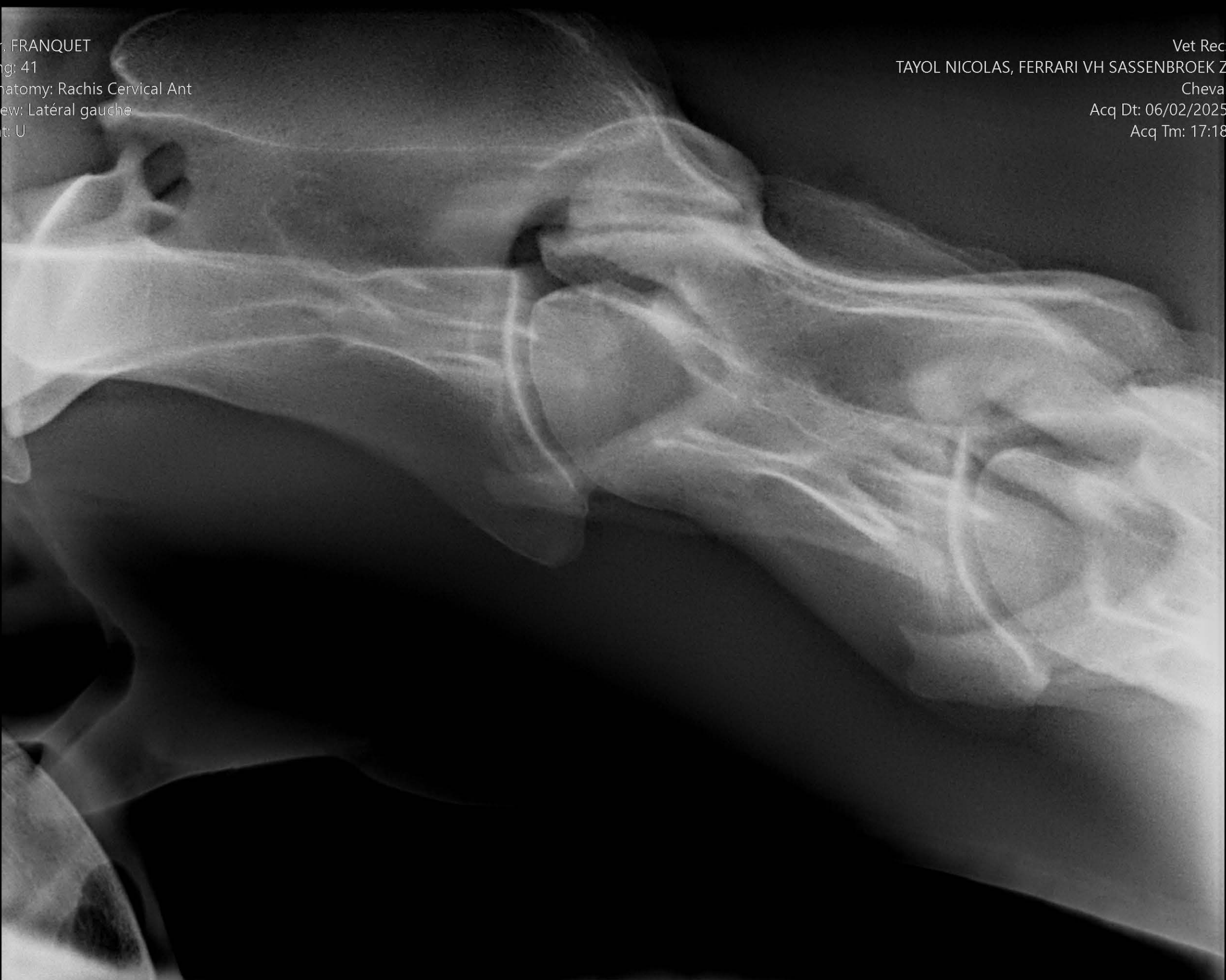

Dr. FRANQUET
Img: 42
Anatomy: Rachis Cervical Ant
View: Latéral gauche
Lat: U

Vet Rec:
TAYOL NICOLAS, FERRARI VH SASSENBROEK Z
Cheval
Acq Dt: 06/02/2025
Acq Tm: 17:19



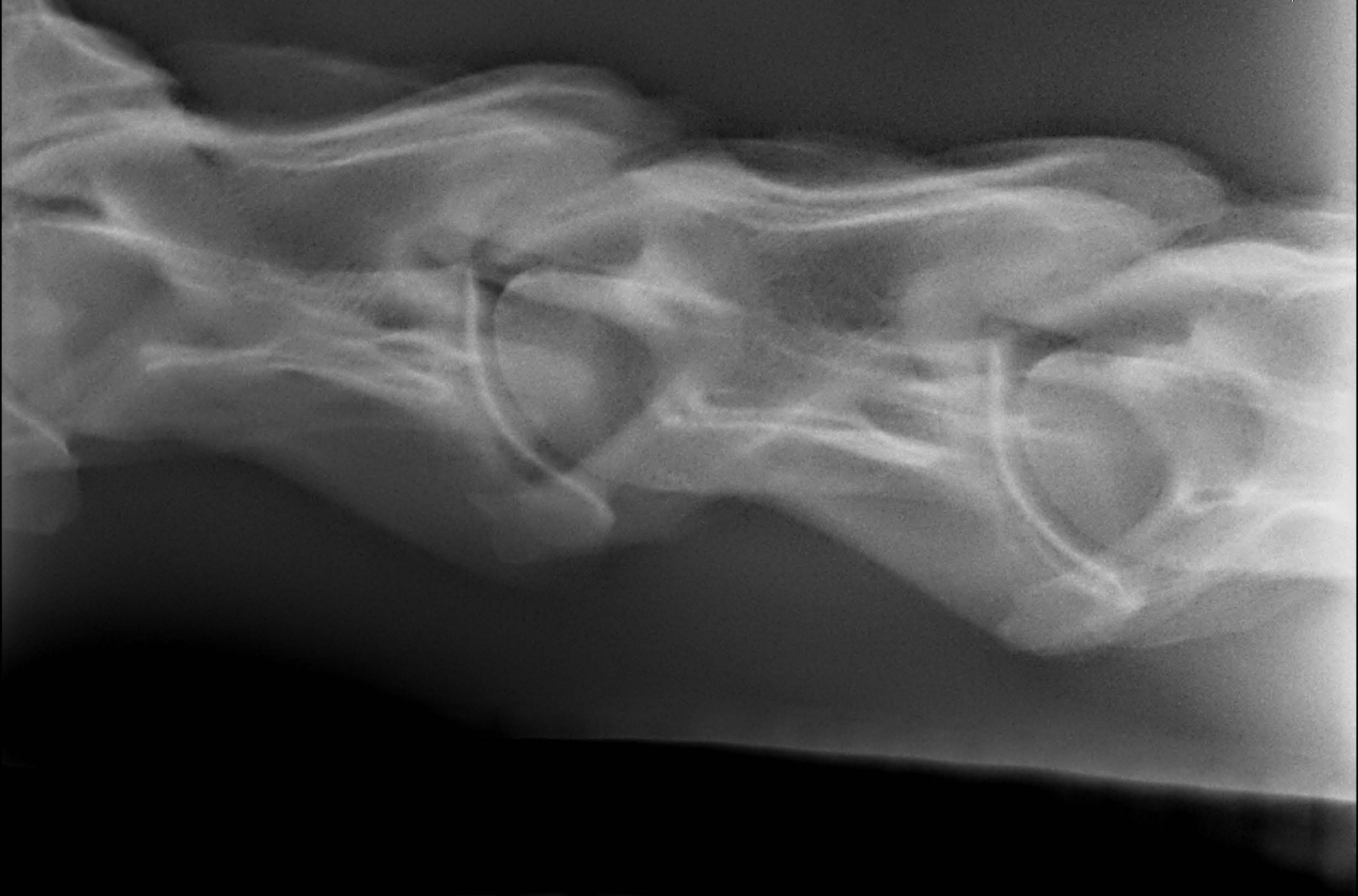

Dr. FRANQUET
Img: 43
Anatomy: Rachis Cervical Post
View: Latéral gauche
Lat: U

Vet Rec:
TAYOL NICOLAS, FERRARI VH SASSENBROEK Z
Cheval
Acq Dt: 06/02/2025
Acq Tm: 17:19



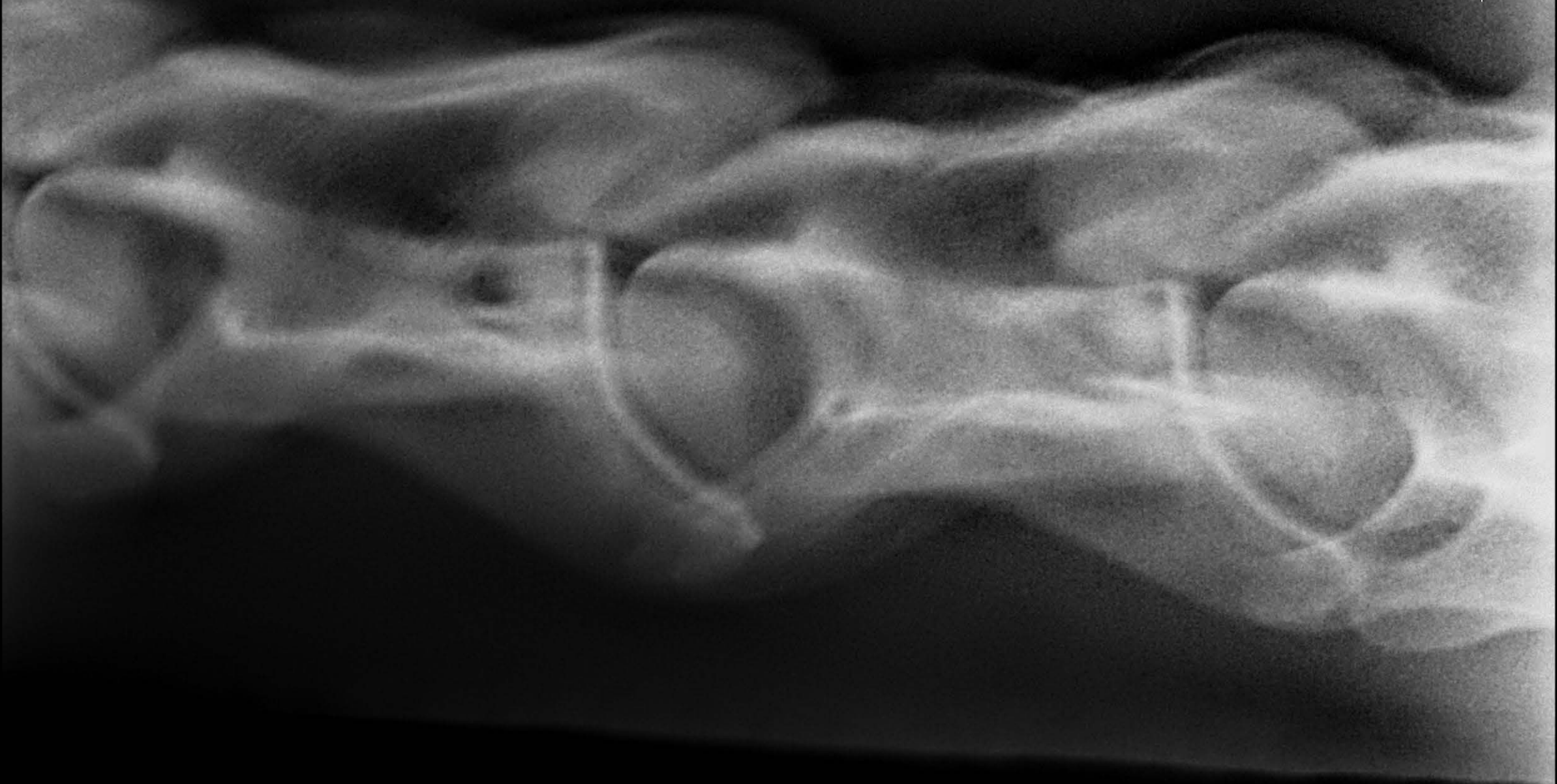

Dr. FRANQUET
Img: 44
Anatomy: Rachis Cervical Post
View: Latéral gauche
Lat: U

Vet Rec:
TAYOL NICOLAS, FERRARI VH SASSENBRONK Z
Cheval
Acq Dt: 06/02/2025
Acq Time: 17:19



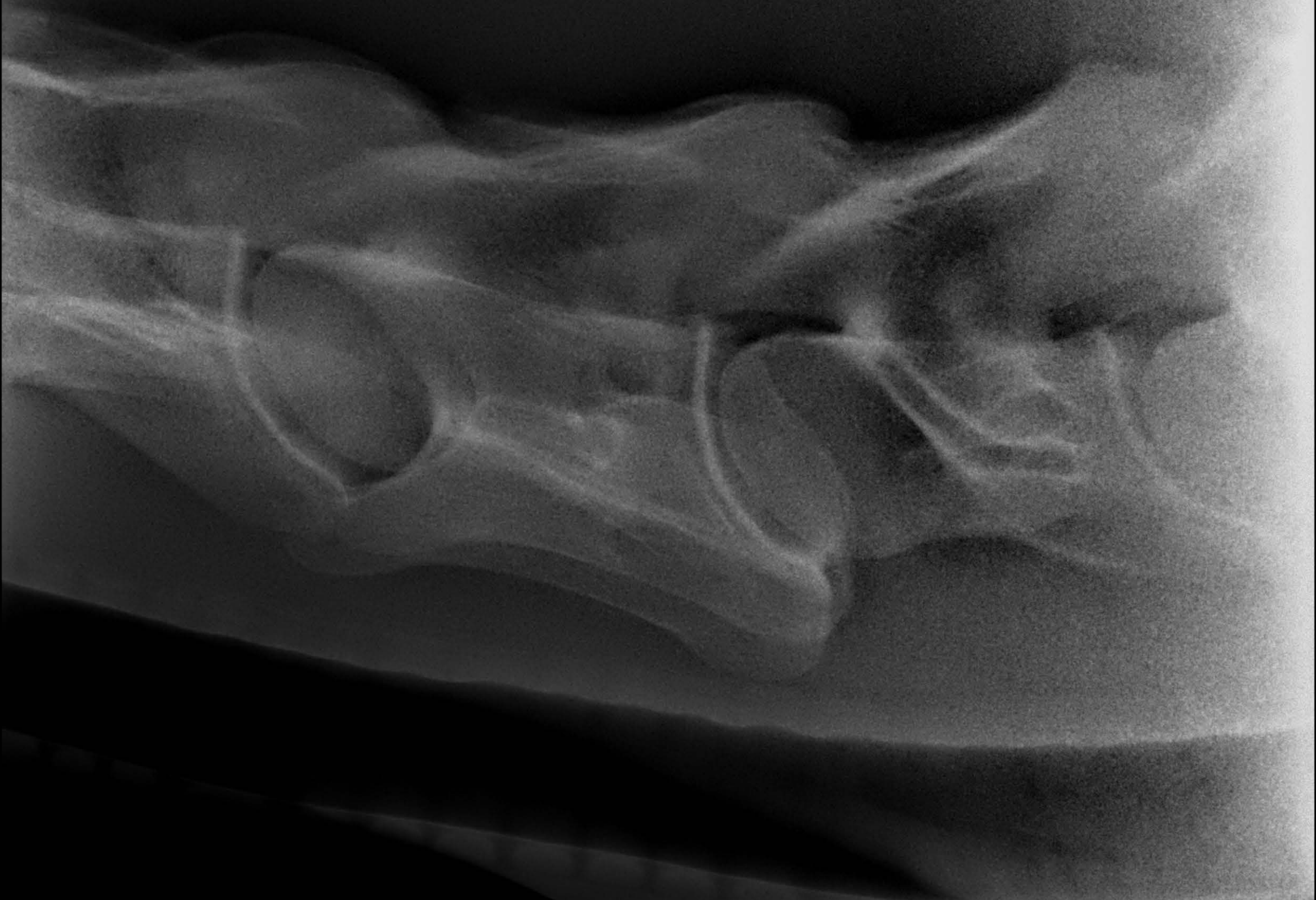

Dr. FRANQUET
Img: 30
Anatomy: Carpe
View: DP
Lat: AD

Vet Rec:
TAYOL NICOLAS, FERRARI VH SASSENBROEK Z
Cheval
Acq Dt: 06/02/2025
Acq Tm: 17:07

AD

D

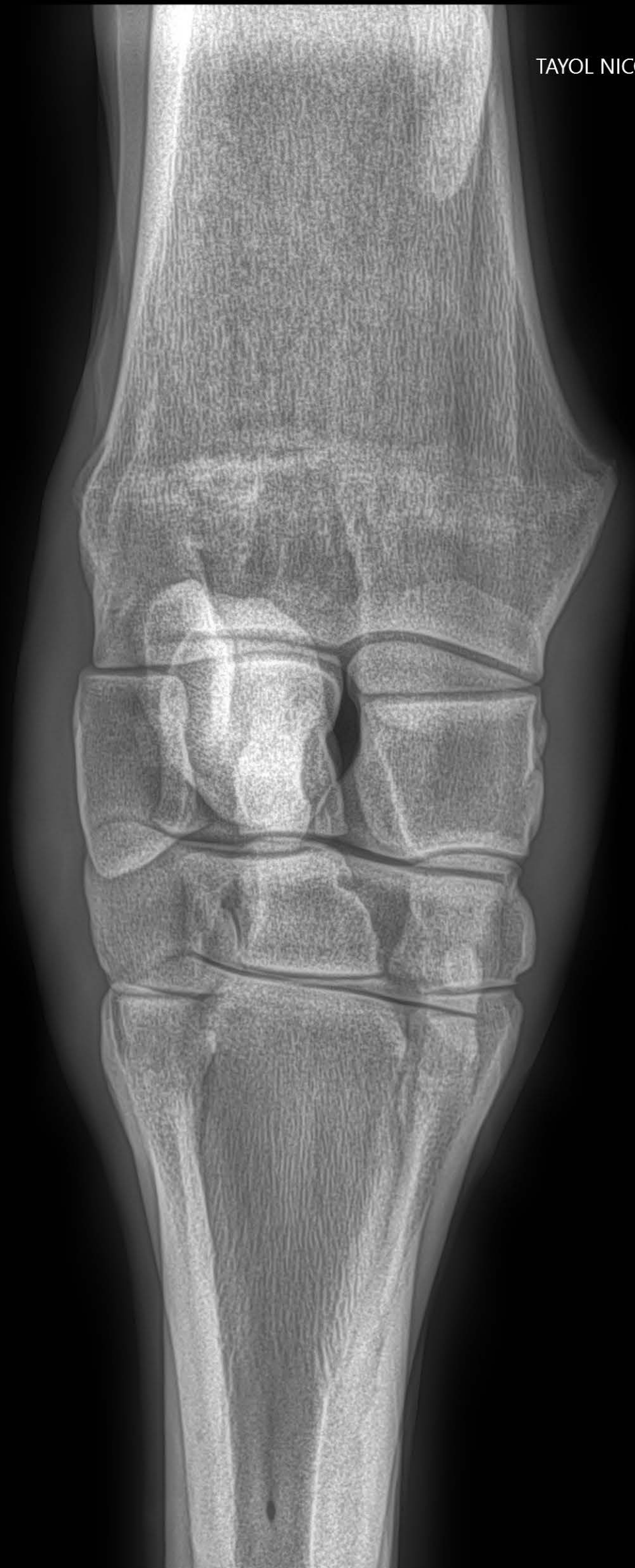

Dr. FRANQUET
Img: 31
Anatomy: Boulet
View: Latéral
Lat: AD

Vet Rec:
TAYOL NICOLAS, FERRARI VH SASSENBROEK Z
Cheval
Acq Dt: 06/02/2025
Acq Tm: 17:08

AD

D



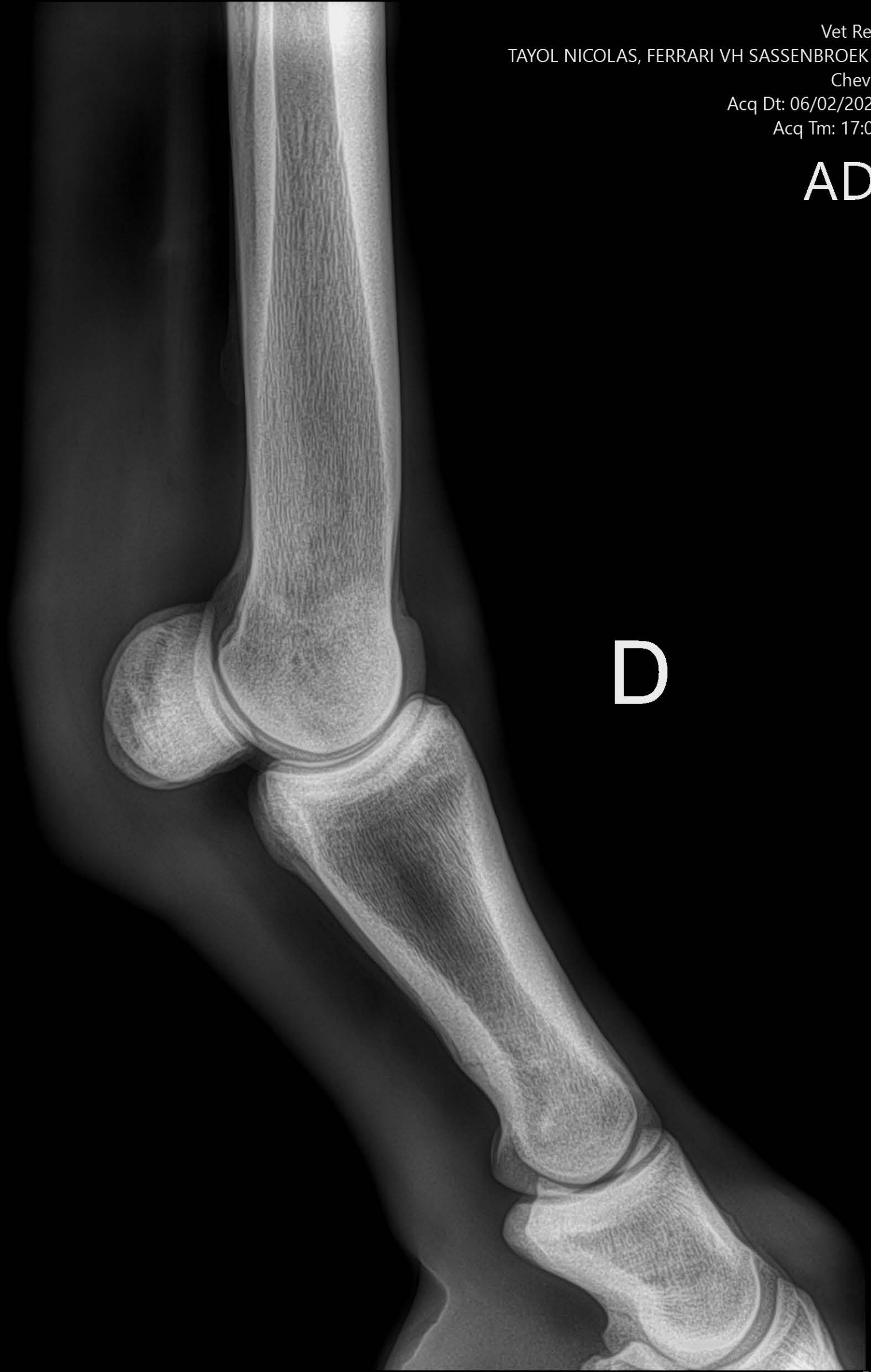

Dr. FRANQUET
Img: 32
Anatomy: Boulet
View: DP
Lat: AD

Vet Rec:
TAYOL NICOLAS, FERRARI VH SASSENBROEK Z
Cheval
Acq Dt: 06/02/2025
Acq Tm: 17:08

AD

D



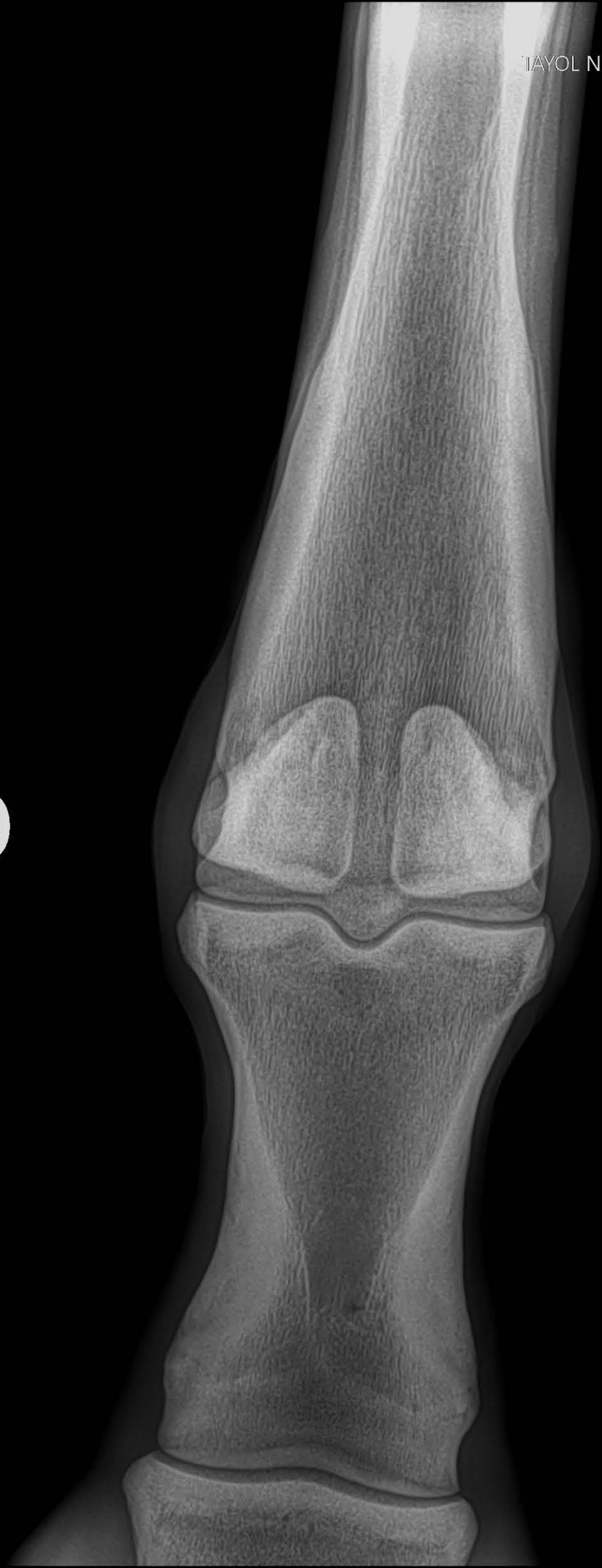

Dr. FRANQUET
Img: 33
Anatomy: Pied
View: Latéral
Lat: AD

Vet Rec:
TAYOL NICOLAS, FERRARI VH SASSENBROEK Z
Cheval
Acq Dt: 06/02/2025
Acq Tm: 17:11

D



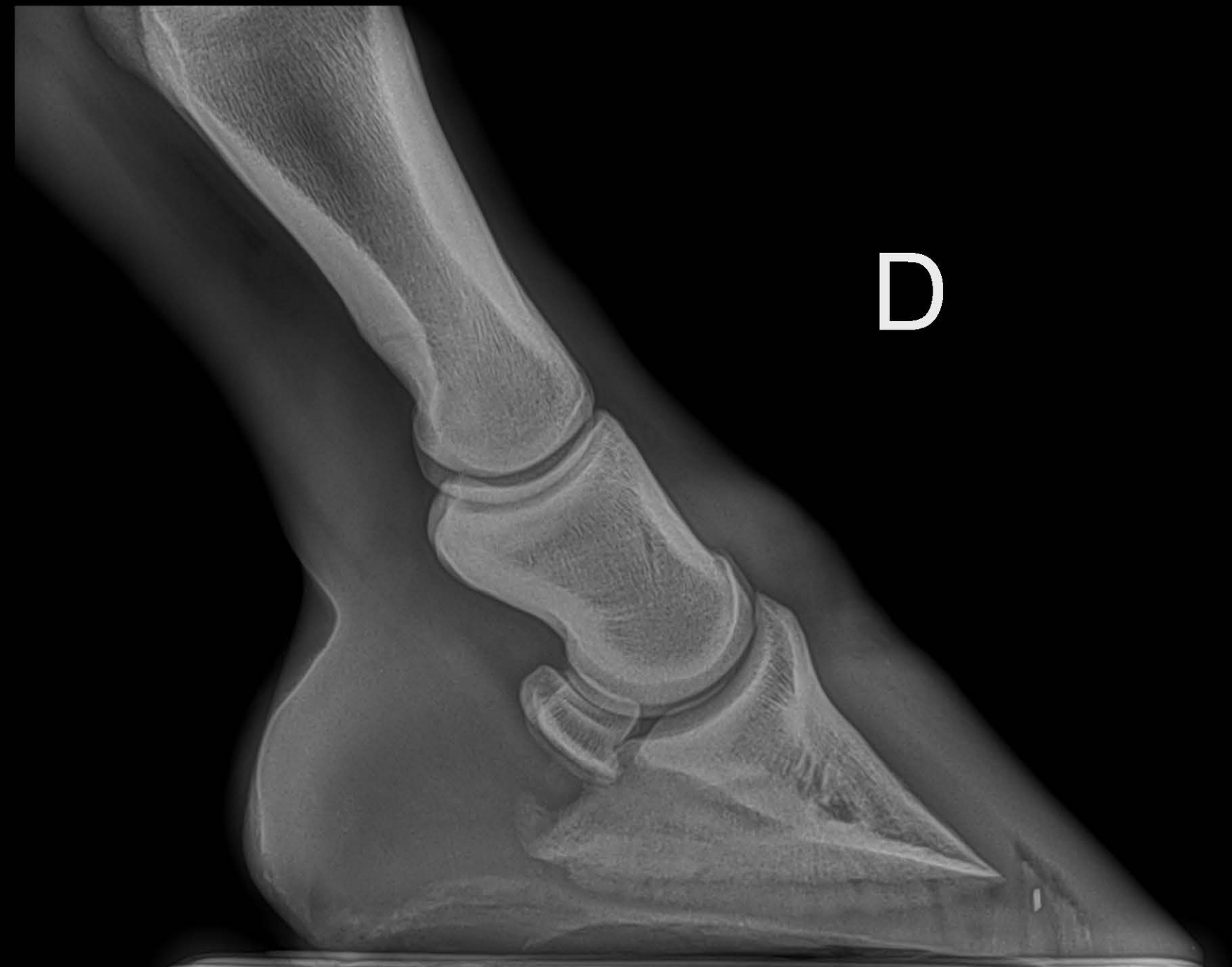

76 kVp 1,6 mAs 15 mA

DX