

Img: 8
Anatomy: Boulet
View: Latéral
Lat: LH

Vet Rec:
LITTLEDREAM DU CORDEL
Cheval
Acq Dt: 09/06/2025
Acq Tm: 09:36

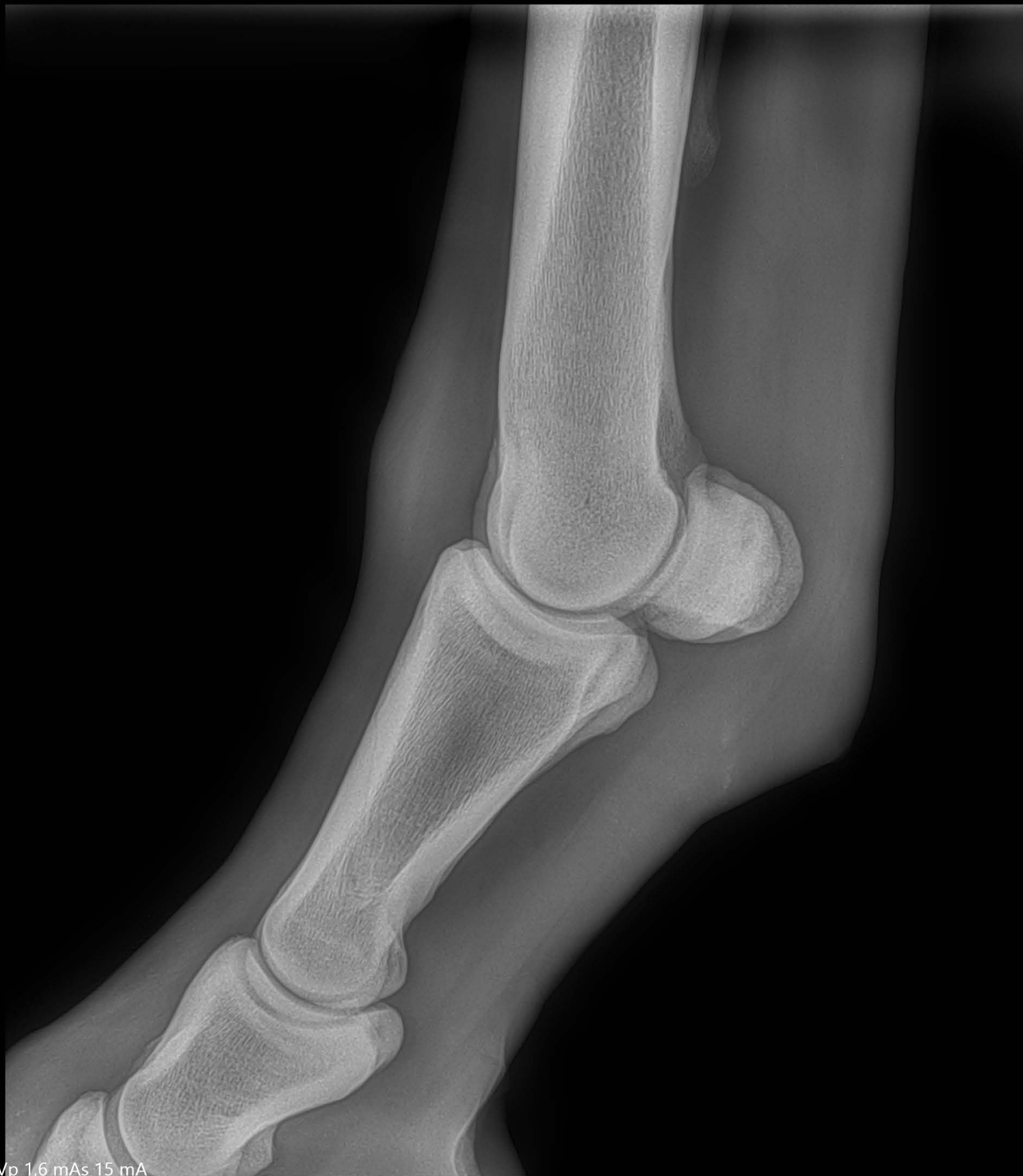

76 kVp 1.6 mAs 15 mA

DX

Img: 27
Anatomy: Garrot
View: Latéral droit
Lat: U

Vet Rec:
LITTLEDREAM DU CORDEL
Cheval
Acq Dt: 09/06/2025
Acq Tm: 09:44



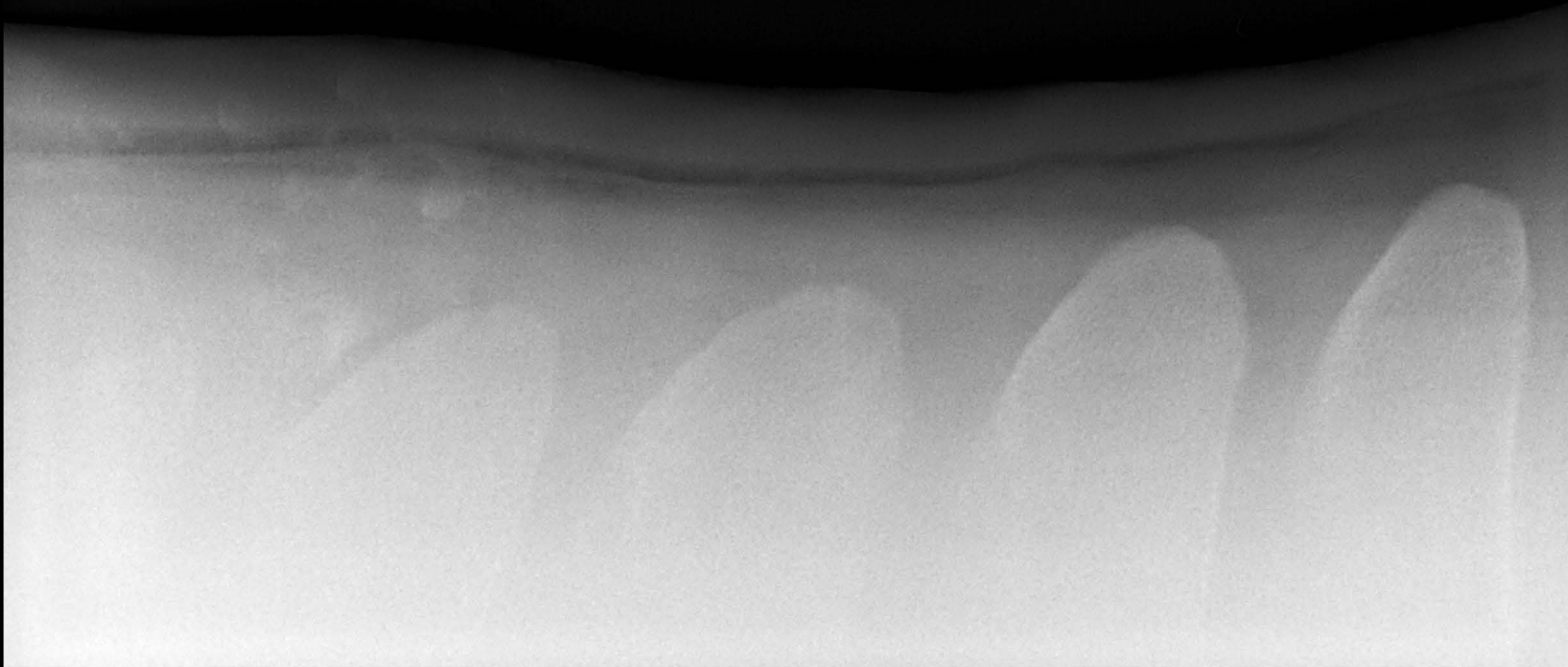

Img: 1
Anatomy: Pied
View: Latéral
Lat: LF

Vet Rec:
LITTLEDREAM DU CORDEL
Cheval
Acq Dt: 09/06/2025
Acq Tm: 09:33

76 kVp 1,6 mAs 15 mA

DX



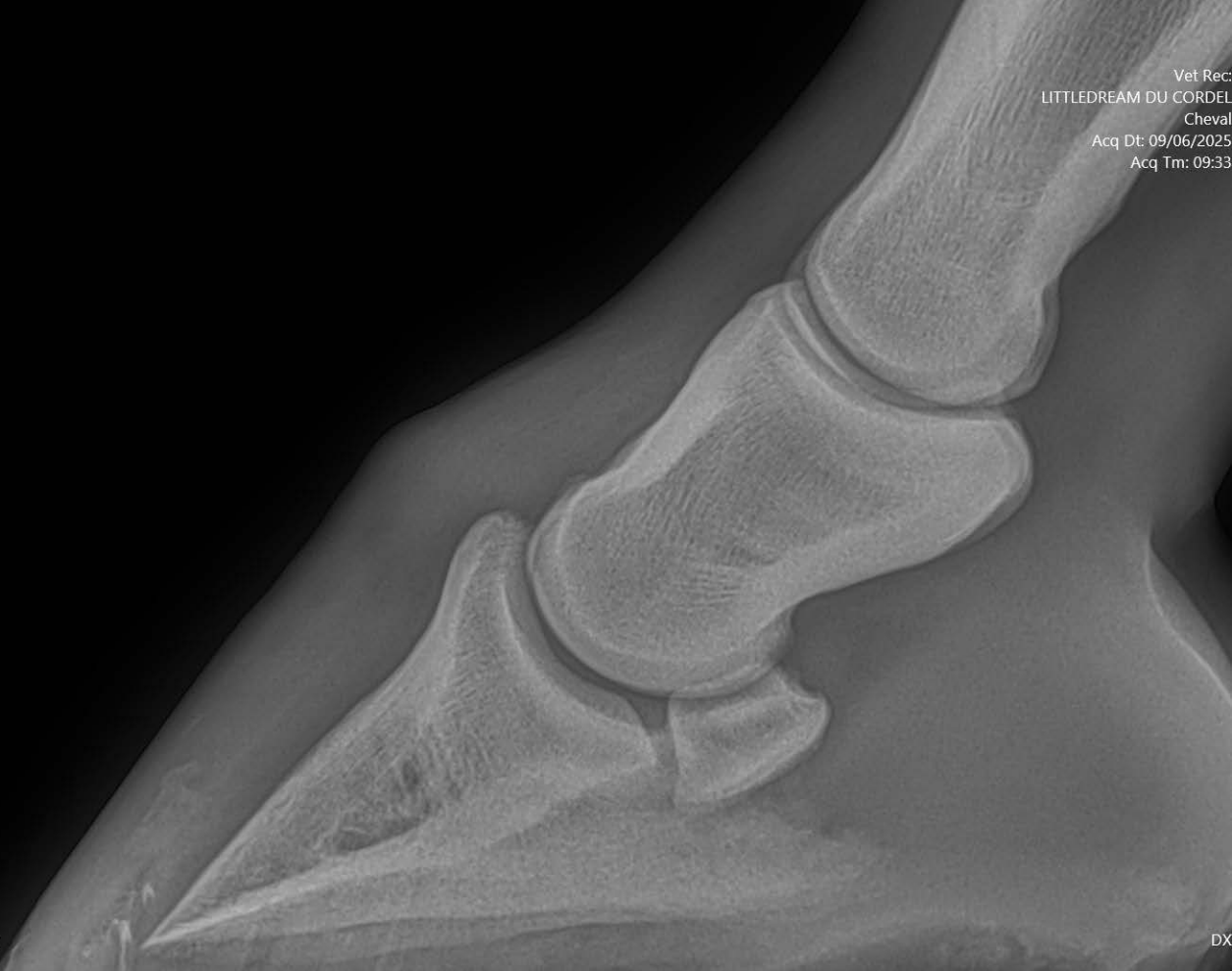

Img: 2
Anatomy: Pied
View: Latéral
Lat: LF

Vet Rec:
LITTLEDREAM DU CORDEL
Cheval
Acq Dt: 09/06/2025
Acq Tm: 09:33

76 kVp 1,6 mAs 15 mA

DX



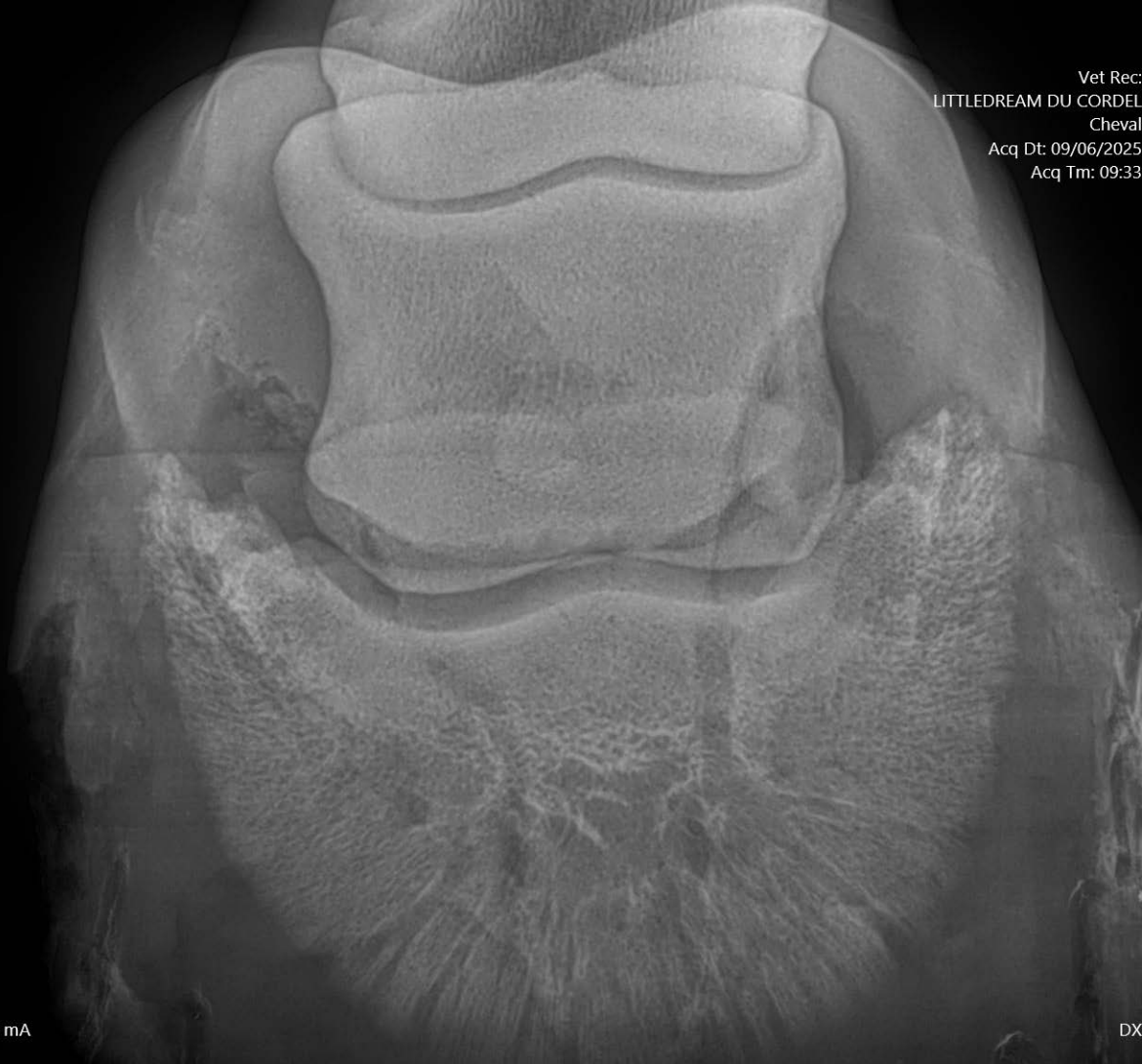

Img: 7
Anatomy: Boulet
View: Latéral
Lat: LF

Vet Rec:
LITTLEDREAM DU CORDEL
Cheval
Acq Dt: 09/06/2025
Acq Tm: 09:35

Img: 6
Anatomy: Boulet
View: Latéral
Lat: LF

Vet Rec:
LITTLEDREAM DU CORDEL
Cheval
Acq Dt: 09/06/2025
Acq Tm: 09:35



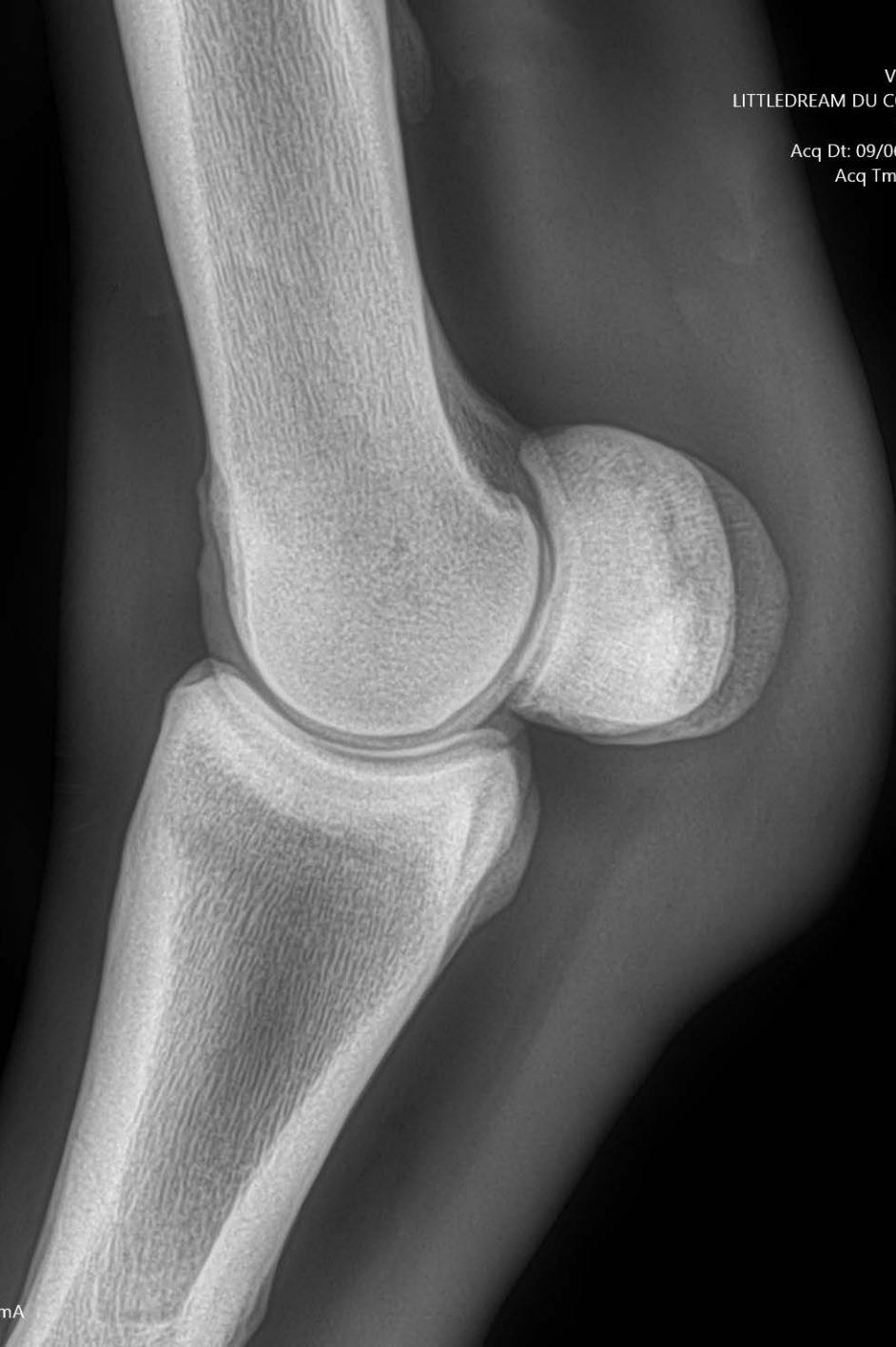

Img: 25
Anatomy: Garrot
View: Latéral droit
Lat: U

Vet Rec:
LITTLEDREAM DU CORDEL
Cheval
Acq Dt: 09/06/2025
Acq Tm: 09:44



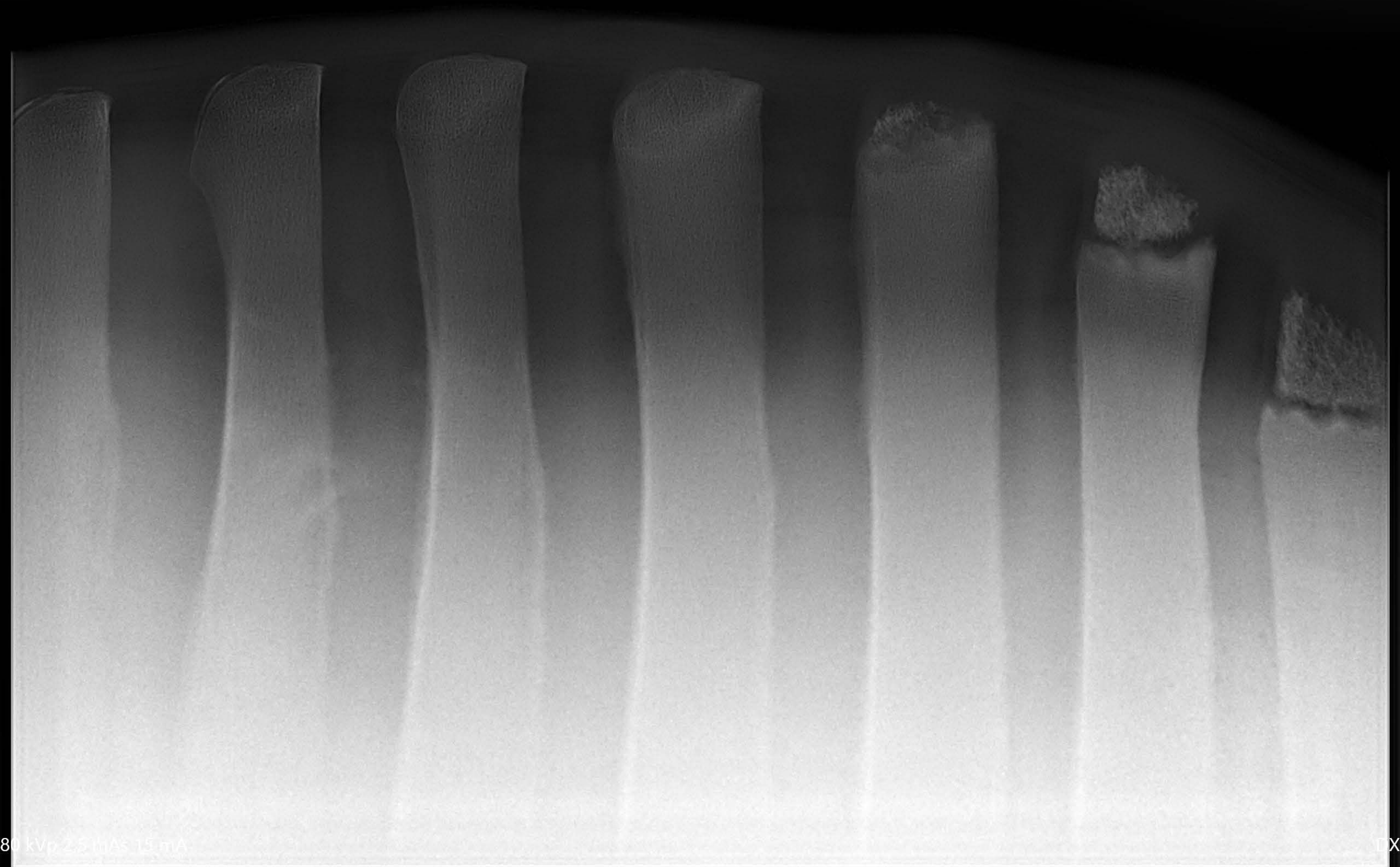

Img: 26
Anatomy: Garrot
View: Latéral droit
Lat: U

Vet Rec:
LITTLEDREAM DU CORDEL
Cheval
Acq Dt: 09/06/2025
Acq Tm: 09:44



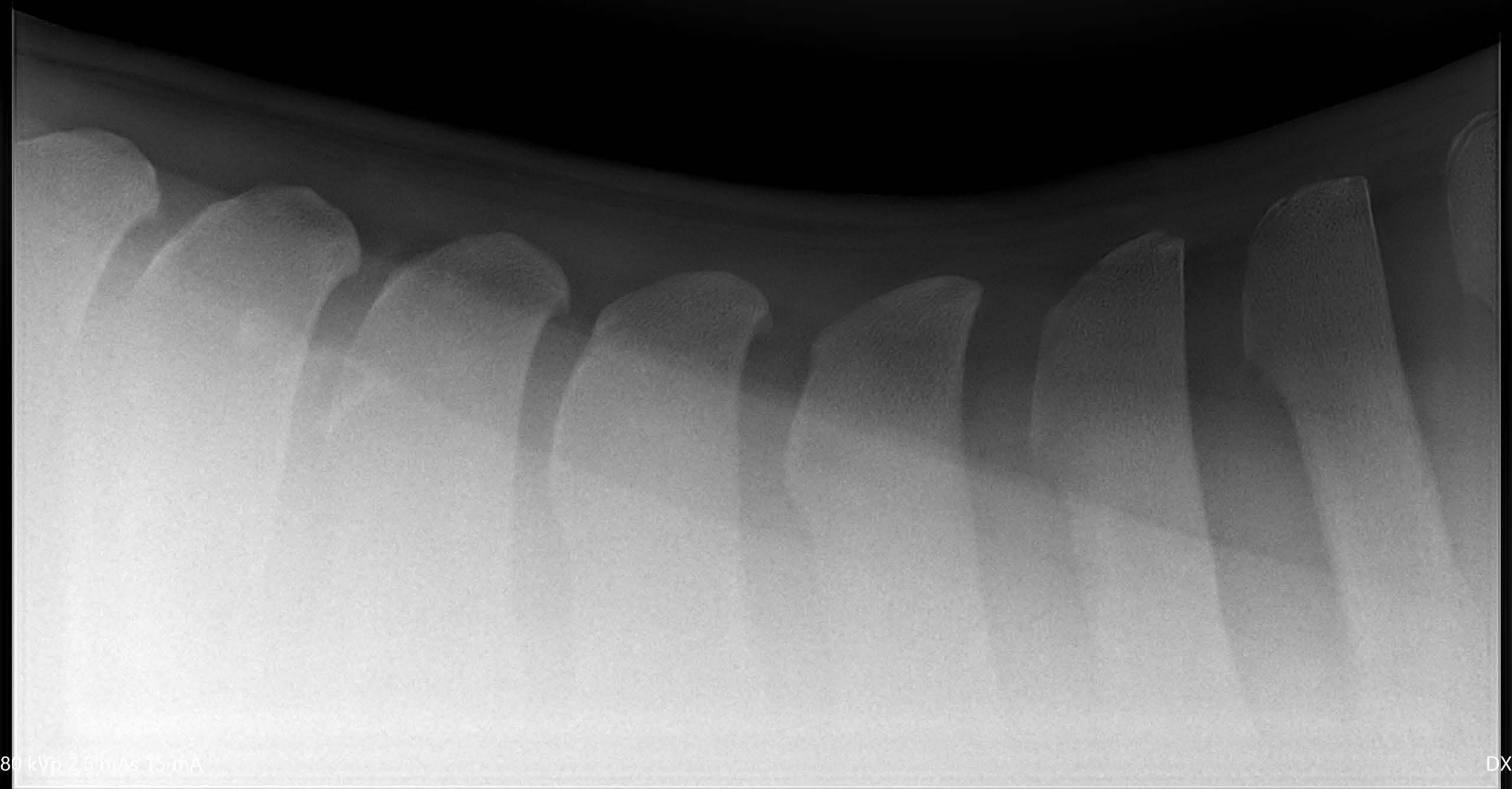

80 kVp 2.5mA 15mA

DX

Img: 29
Anatomy: Rachis Cervical Ant
View: Latéral droit
Lat: U

Vet Rec:
LITTLEDREAM DU CORDEL
Cheval
Acq Dt: 09/06/2025
Acq Tm: 09:45



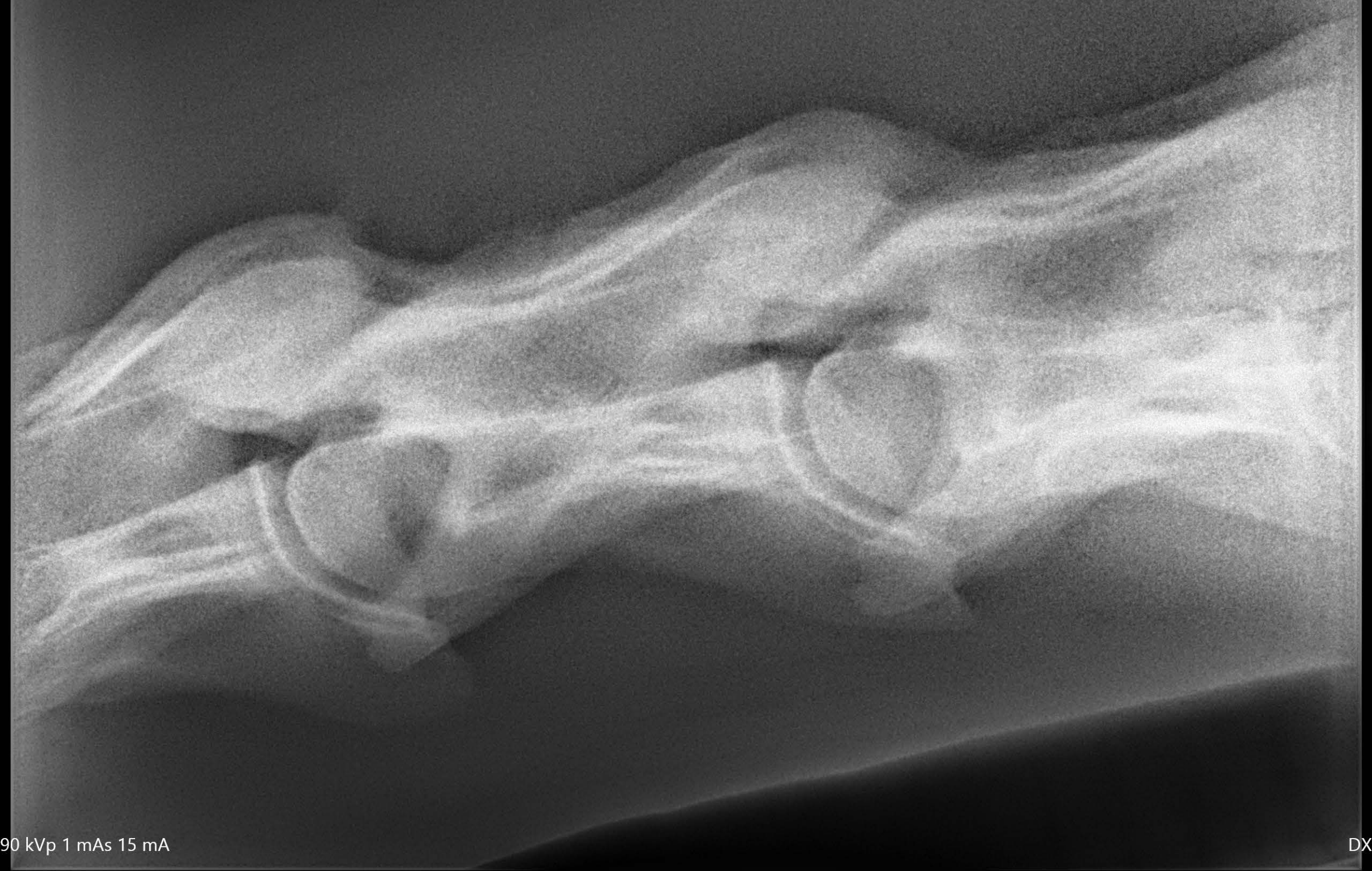

90 kVp 1 mAs 15 mA

DX

Img: 30
Anatomy: Rachis Cervical Ant
View: Latéral droit
Lat: U

Vet Rec:
LITTLEDREAM DU CORDEL
Cheval
Acq Dt: 09/06/2025
Acq Tm: 09:45



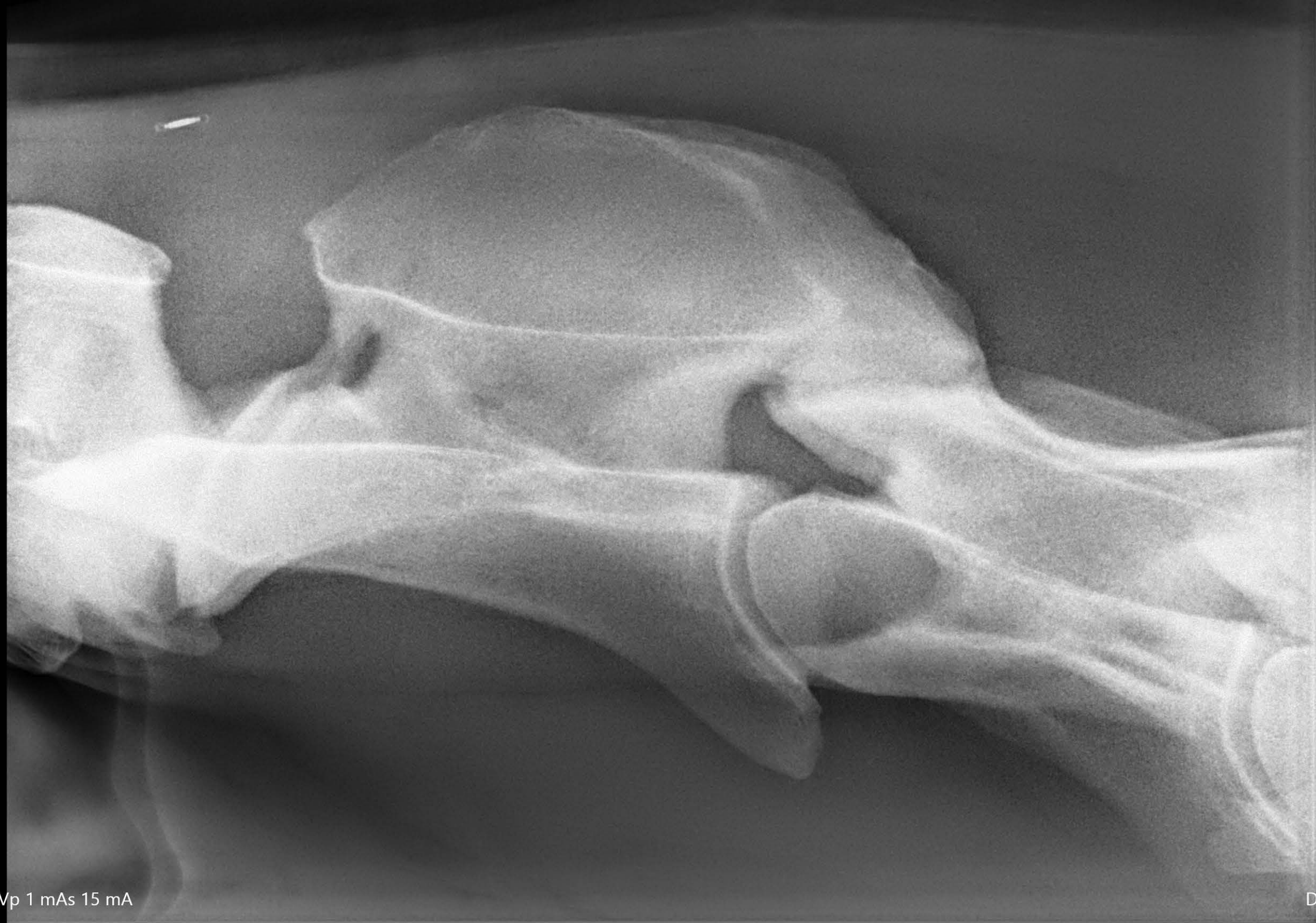

90 kVp 1 mAs 15 mA

DX

Img: 31
Anatomy: Rachis Cervical Ant
View: Latéral droit
Lat: U

Vet Rec:
LITTLEDREAM DU CORDEL
Cheval
Acq Dt: 09/06/2025
Acq Tm: 09:46

90 kVp 1 mAs 15 mA

DX



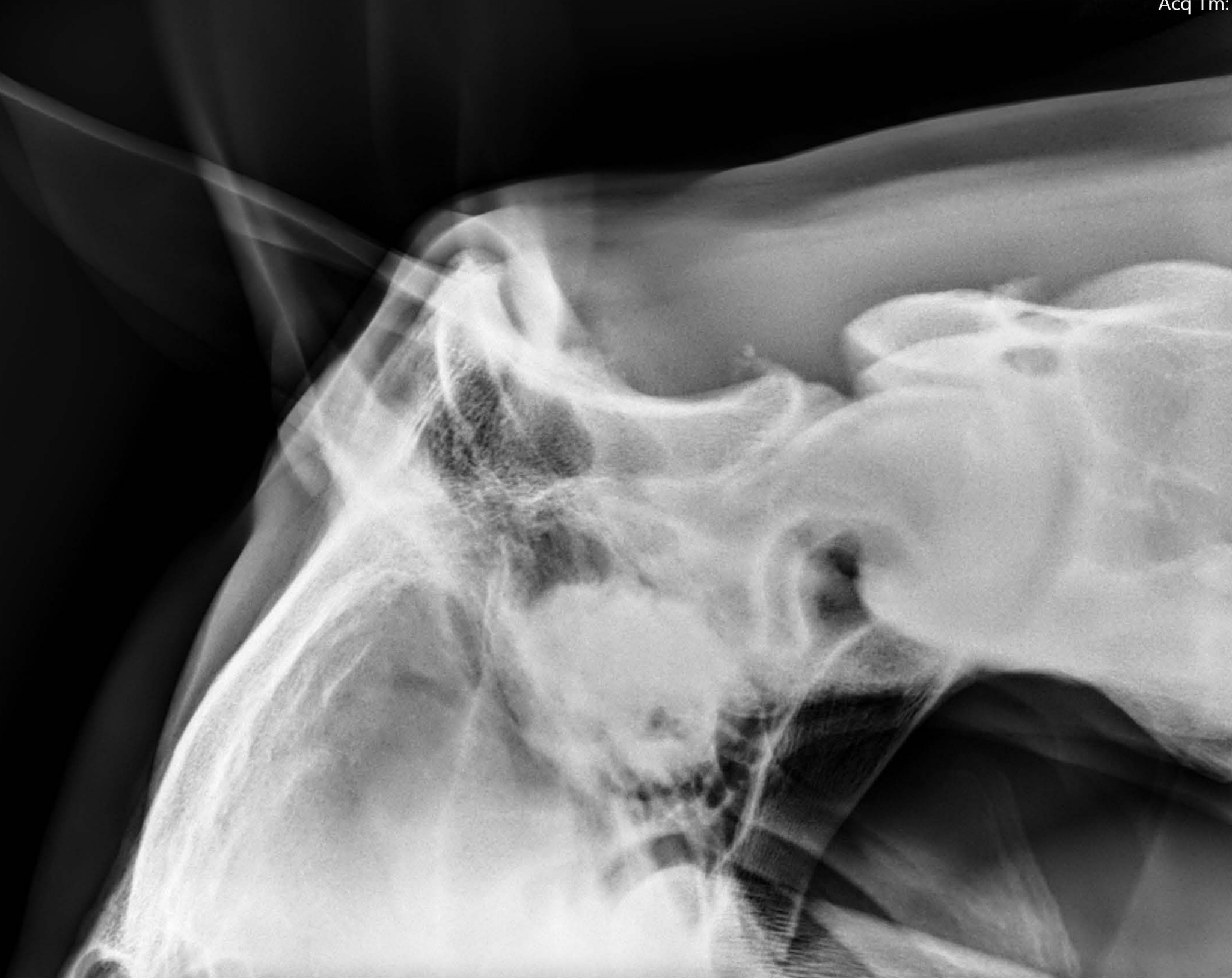

Img: 3
Anatomy: Pied
View: Latéral
Lat: LF

Vet Rec:
LITTLEDREAM DU CORDEL
Cheval
Acq Dt: 09/06/2025
Acq Tm: 09:34

76 kVp 1,6 mAs 15 mA

DX



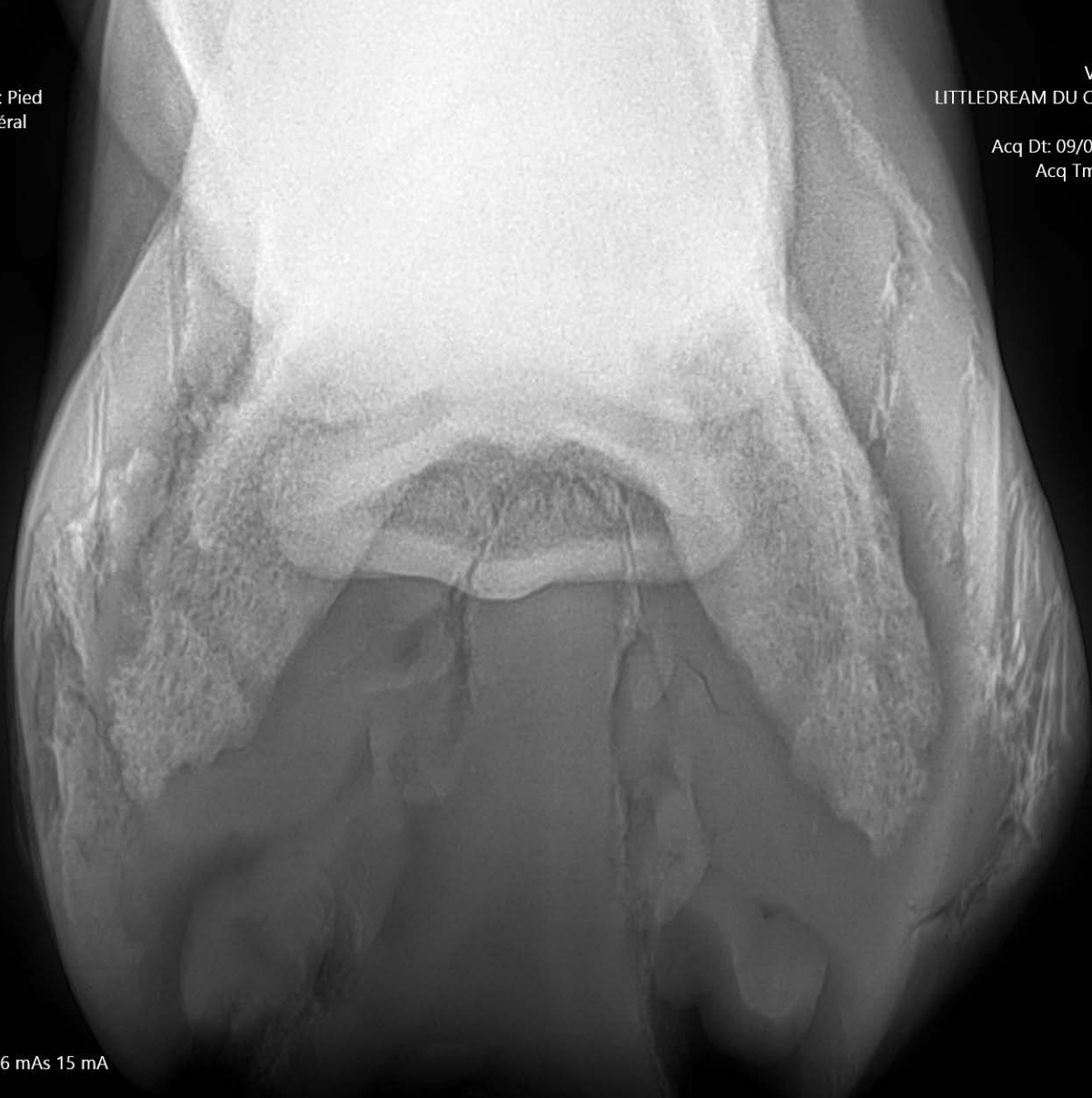

Img: 9
Anatomy: Boulet
View: Latéral
Lat: LH

Vet Rec:
LITTLEDREAM DU CORDEL
Cheval
Acq Dt: 09/06/2025
Acq Tm: 09:36



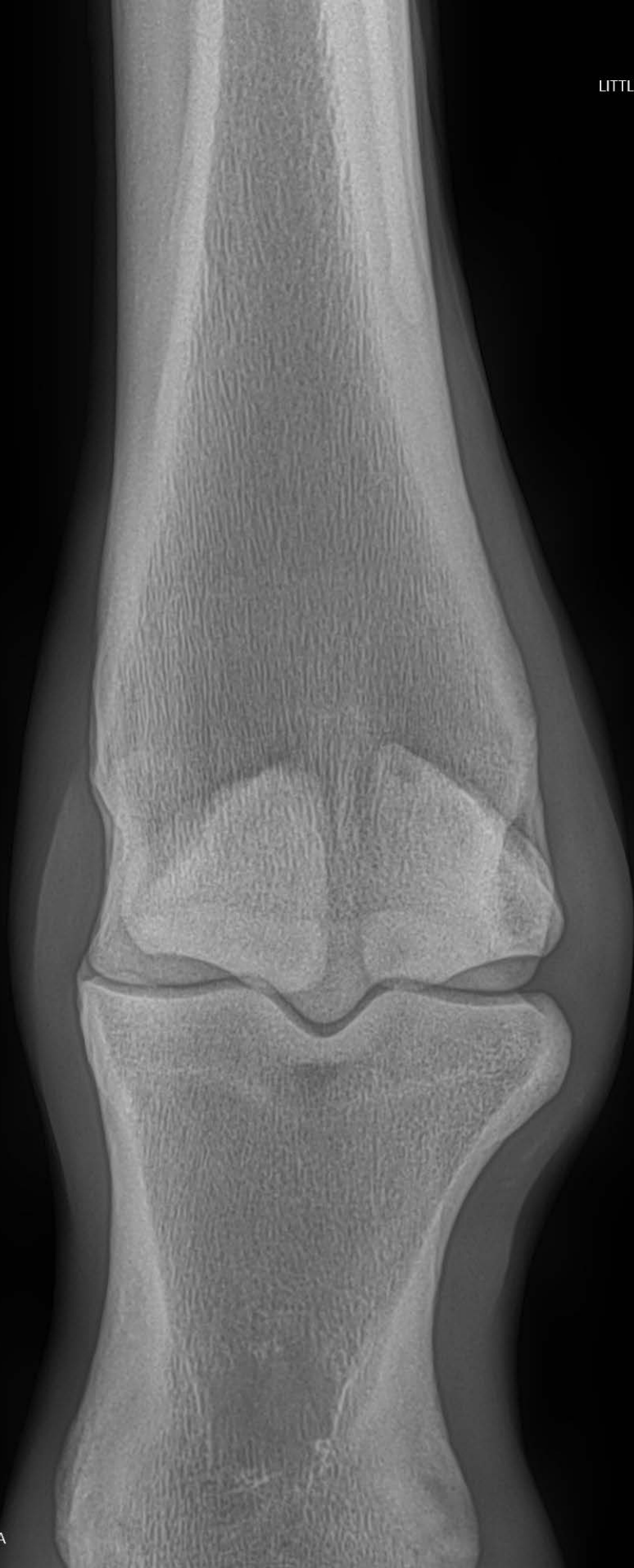

Img: 10
Anatomy: Tarse
View: Latéral
Lat: LH

Vet Rec:
LITTLEDREAM DU CORDEL
Cheval
Acq Dt: 09/06/2025
Acq Tm: 09:36

Img: 11
Anatomy: Tarse
View: Latéral
Lat: LH

Vet Rec:
LITTLEDREAM DU CORDEL
Cheval
Acq Dt: 09/06/2025
Acq Tm: 09:37



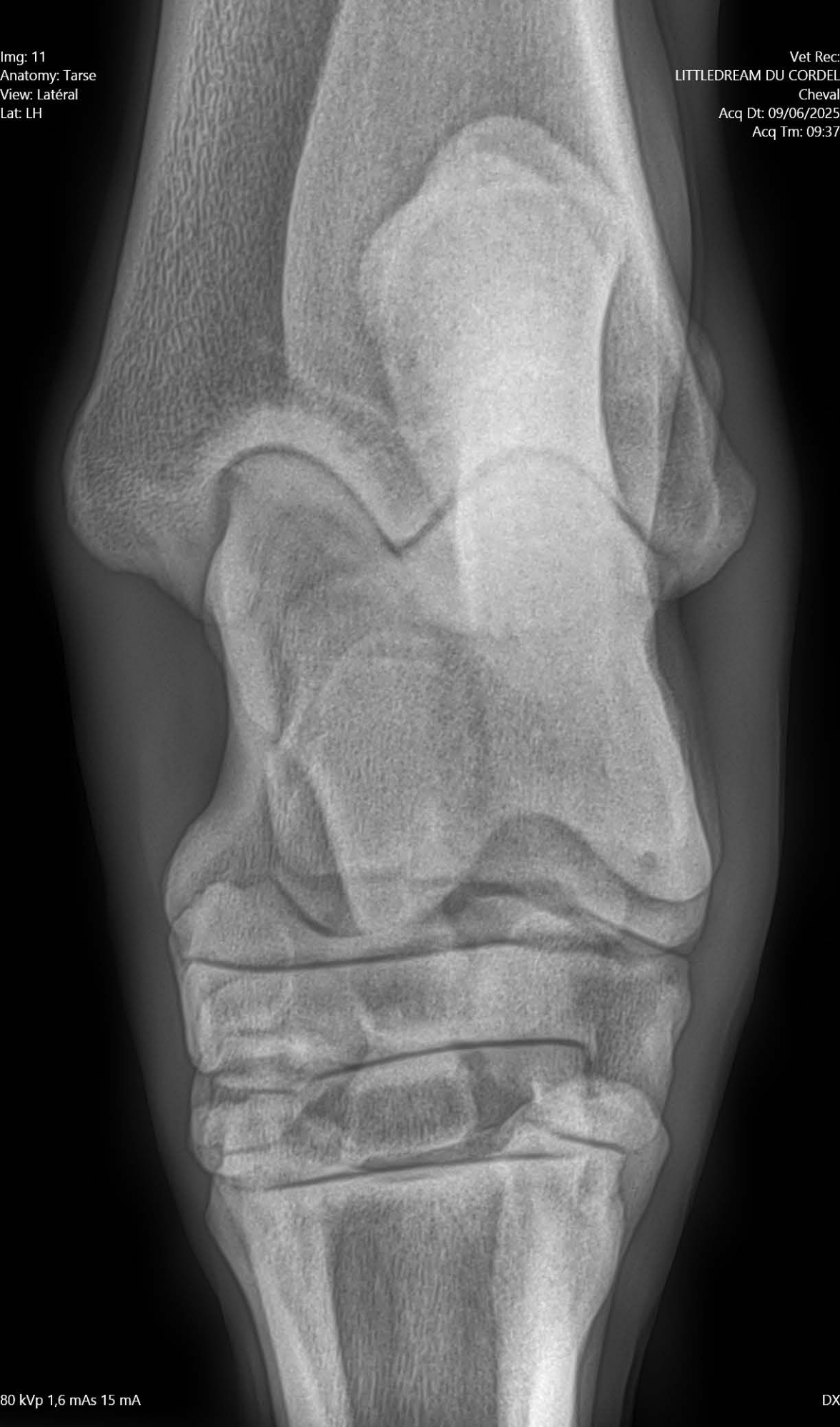

Img: 12
Anatomy: Grasset
View: Latéral
Lat: LH

Vet Rec:
LITTLEDREAM DU CORDEL
Cheval
Acq Dt: 09/06/2025
Acq Tm: 09:37

Img: T3
Anatomy: Grasset
View: Caudo-crânial
Lat: LH

Vet Rec:
LITTLEDREAM DU CORDEL
Cheval
Acq Dt: 09/06/2025
Acq Tm: 09:38

90 kVp 5 mAs 15 mA

DX



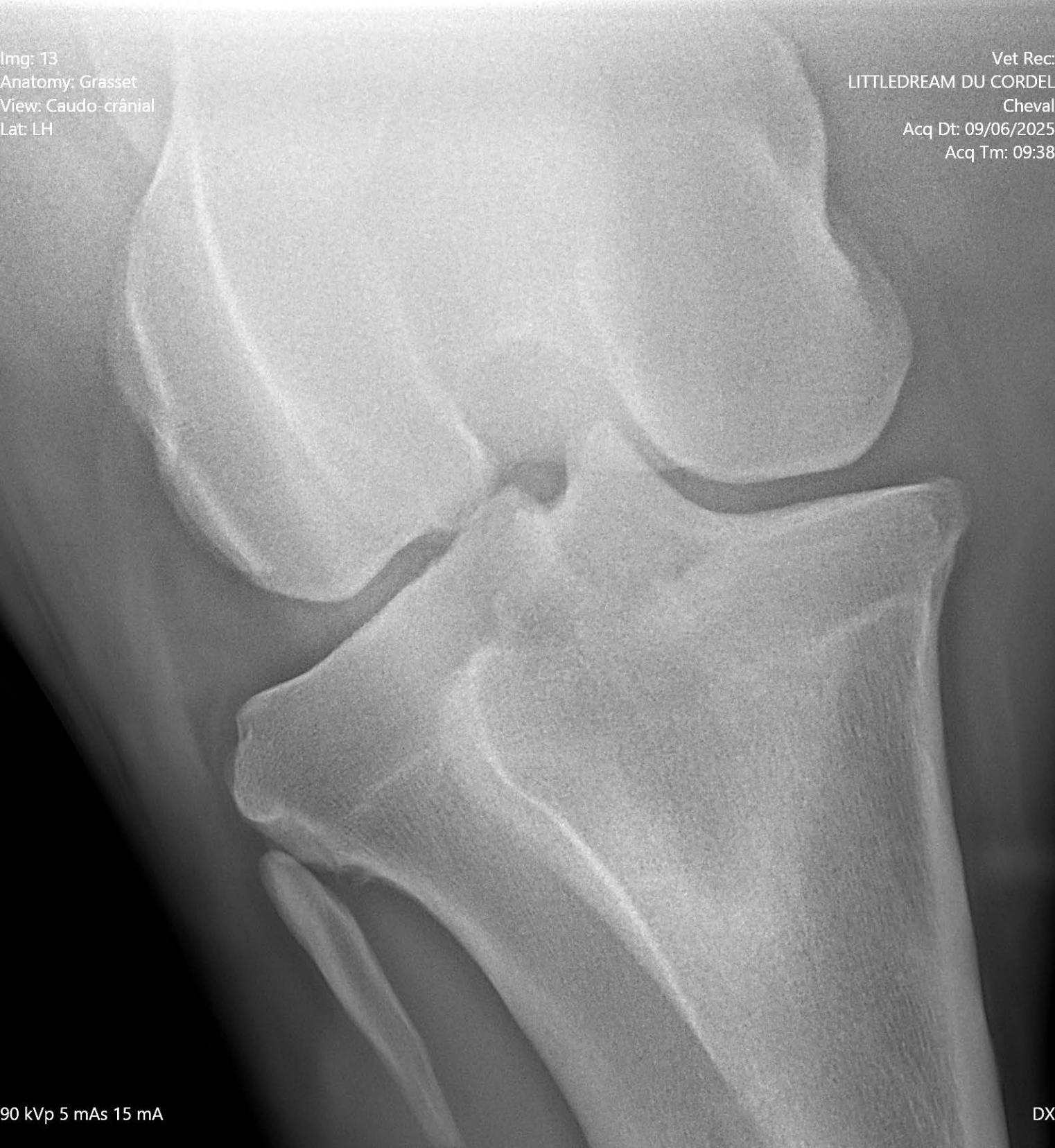

Img: 14
Anatomy: Grasset
View: Caudo-crânial
Lat: RH

Vet Rec:
LITTLEDREAM DU CORDEL
Cheval
Acq Dt: 09/06/2025
Acq Tm: 09:38

90 kVp 5 mAs 15 mA

DX



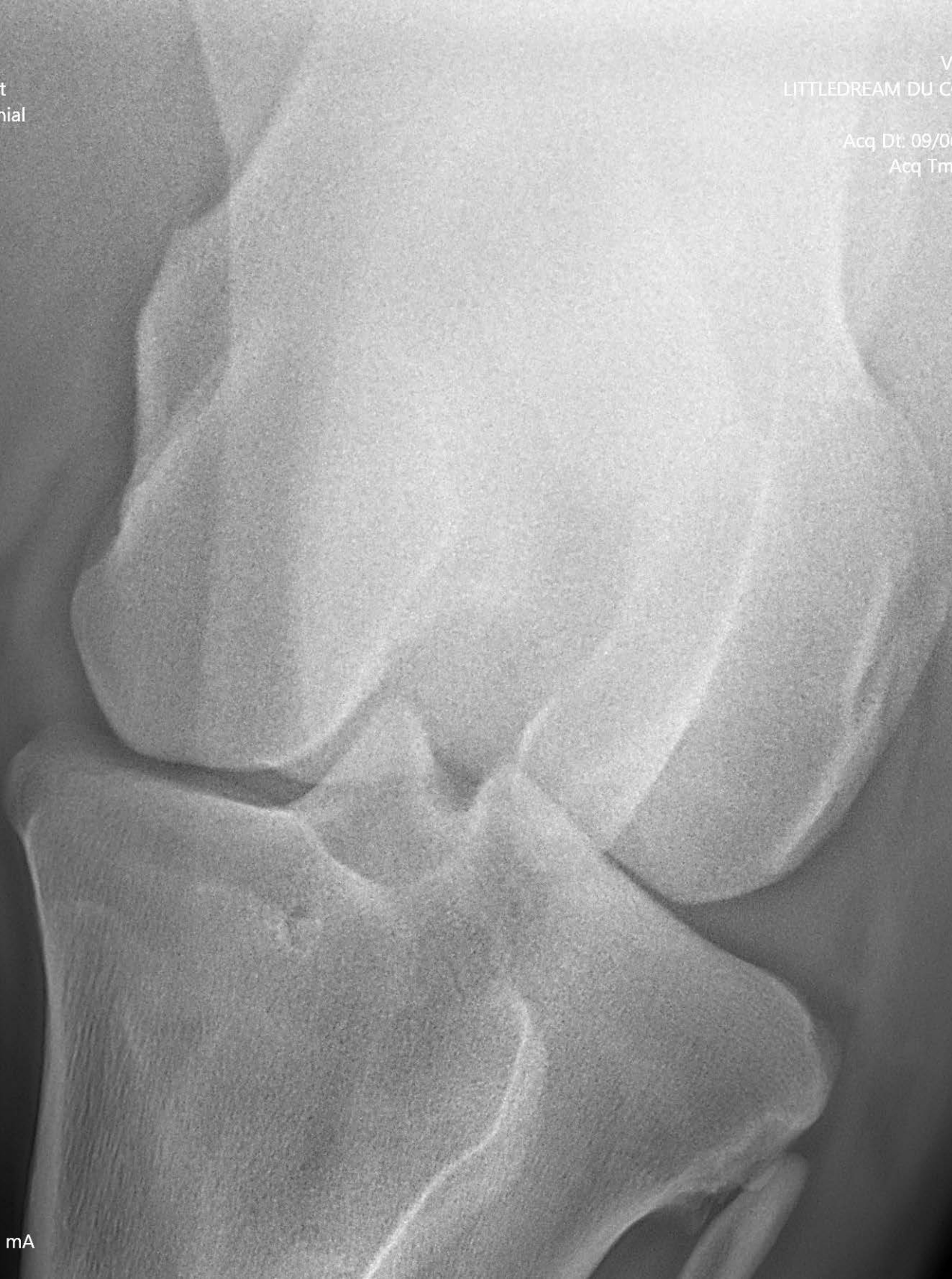

Img: 15
Anatomy: Grasset
View: Latéral
Lat: RH

Vet Rec:
LITTLEDREAM DU CORDEL
Cheval
Acq Dt: 09/06/2025
Acq Tm: 09:39

Img: 16
Anatomy: Tarse
View: Latéral
Lat: RH

Vet Rec:
LITTLEDREAM DU CORDEL
Cheval
Acq Dt: 09/06/2025
Acq Tm: 09:39



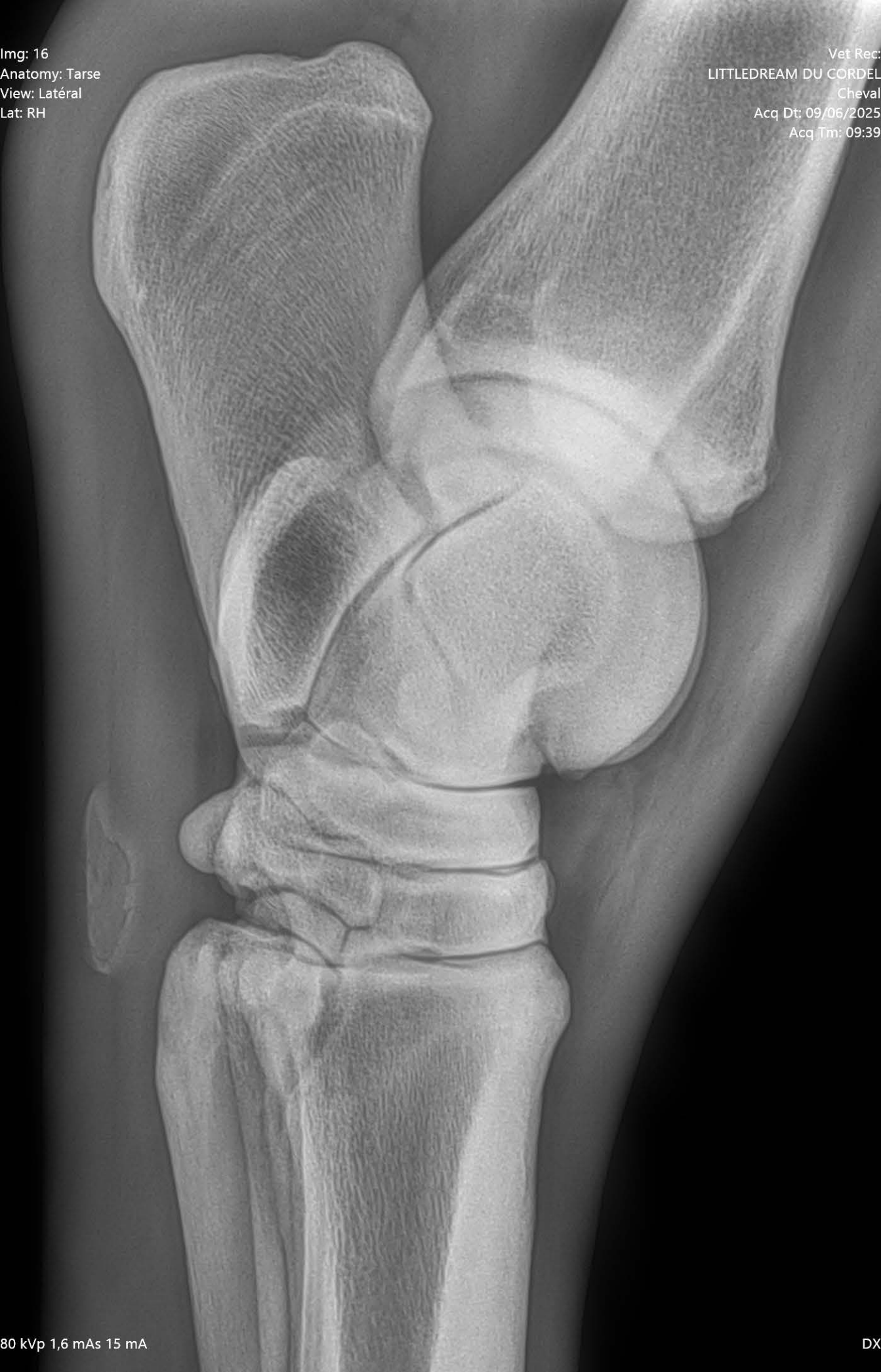

Img: 17
Anatomy: Tarse
View: Latéral
Lat: RH

Vet Rec:
LITTLEDREAM DU CORDEL
Cheval
Acq Dt: 09/06/2025
Acq Tm: 09:39

Img: 18
Anatomy: Boulet
View: Latéral
Lat: RH

Vet Rec:
LITTLEDREAM DU CORDEL
Cheval
Acq Dt: 09/06/2025
Acq Tm: 09:40

76 kVp 1,6 mAs 15 mA

DX



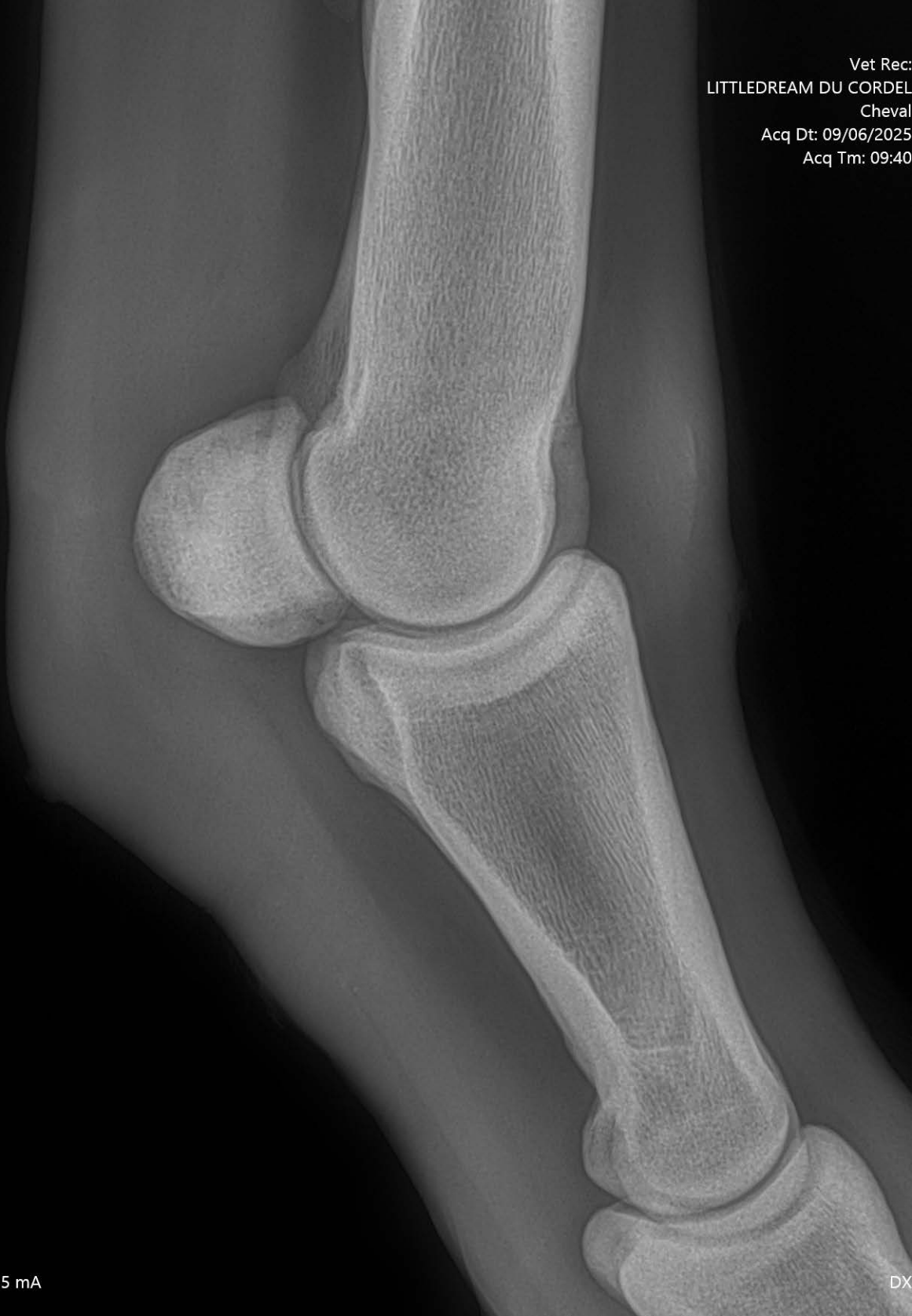

Img: 19
Anatomy: Boulet
View: Latéral
Lat: RH

Vet Rec:
LITTLEDREAM DU CORDEL
Cheval
Acq Dt: 09/06/2025
Acq Tm: 09:40

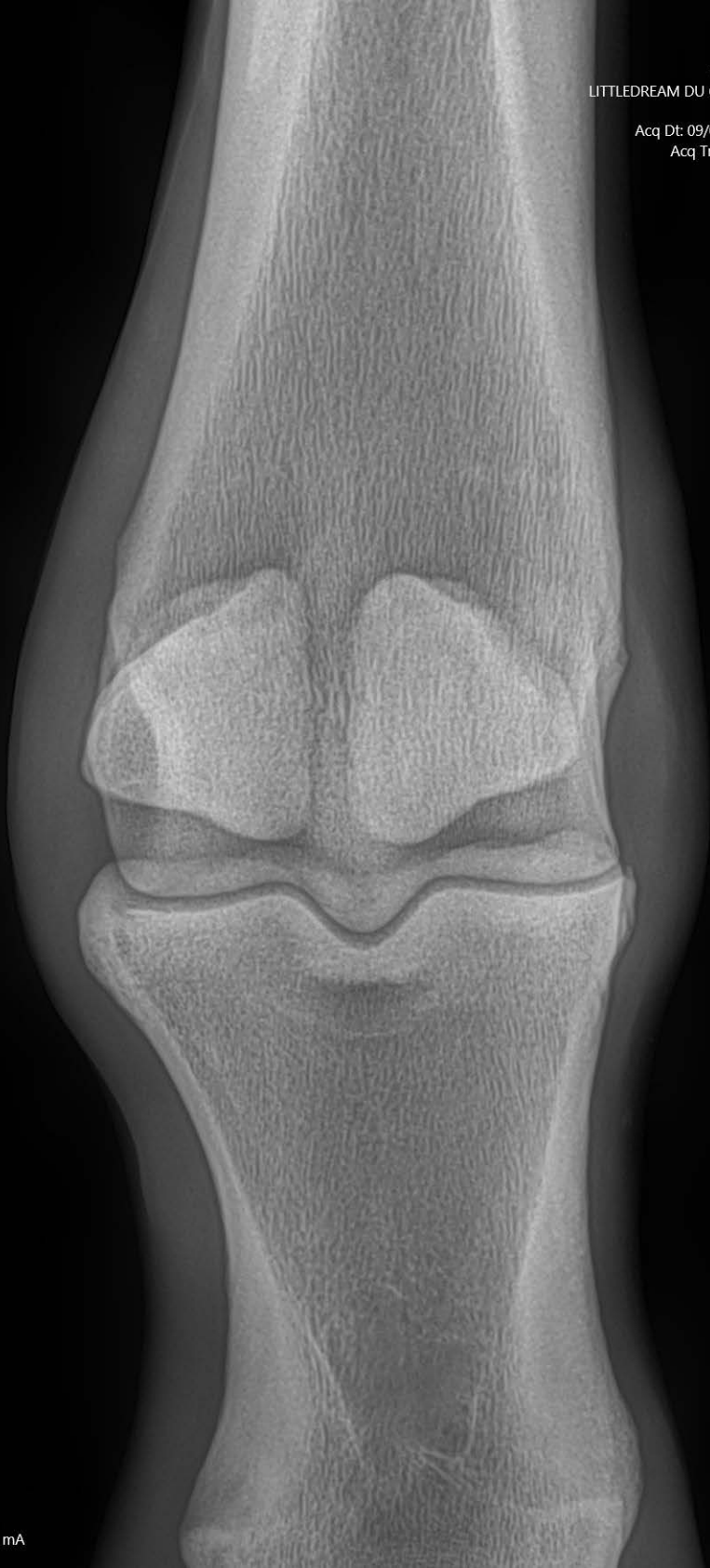

Img: 20
Anatomy: Boulet
View: Latéral
Lat: RF

Vet Rec:
LITTLEDREAM DU CORDEL
Cheval
Acq Dt: 09/06/2025
Acq Tm: 09:40

76 kVp 1,6 mAs 15 mA

DX



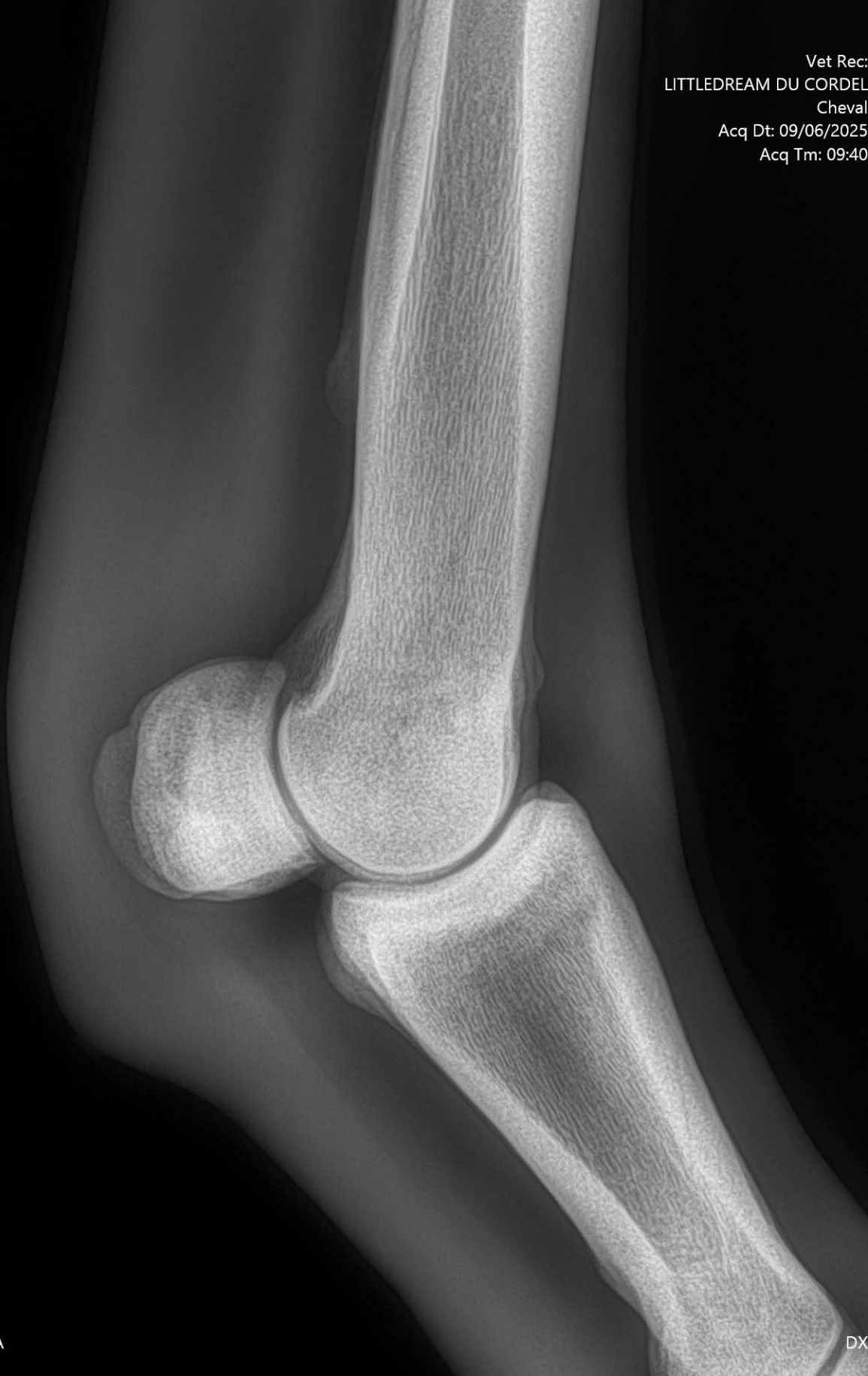

Img: 21
Anatomy: Boulet
View: Latéral
Lat: RF

Vet Rec:
LITTLEDREAM DU CORDEL
Cheval
Acq Dt: 09/06/2025
Acq Tm: 09:41



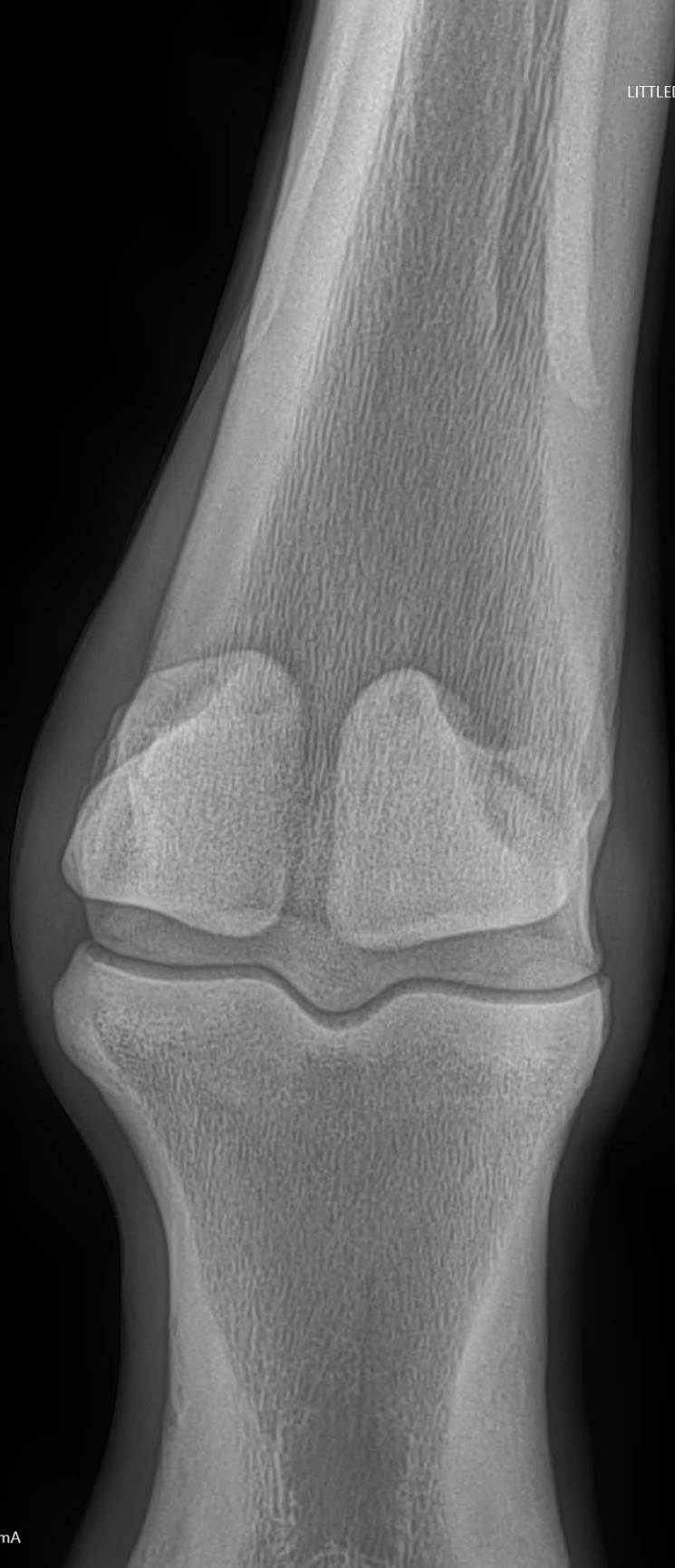

Img: 22
Anatomy: Boulet
View: Latéral
Lat: RF

Vet Rec:
LITTLEDREAM DU CORDEL
Cheval
Acq Dt: 09/06/2025
Acq Tm: 09:41



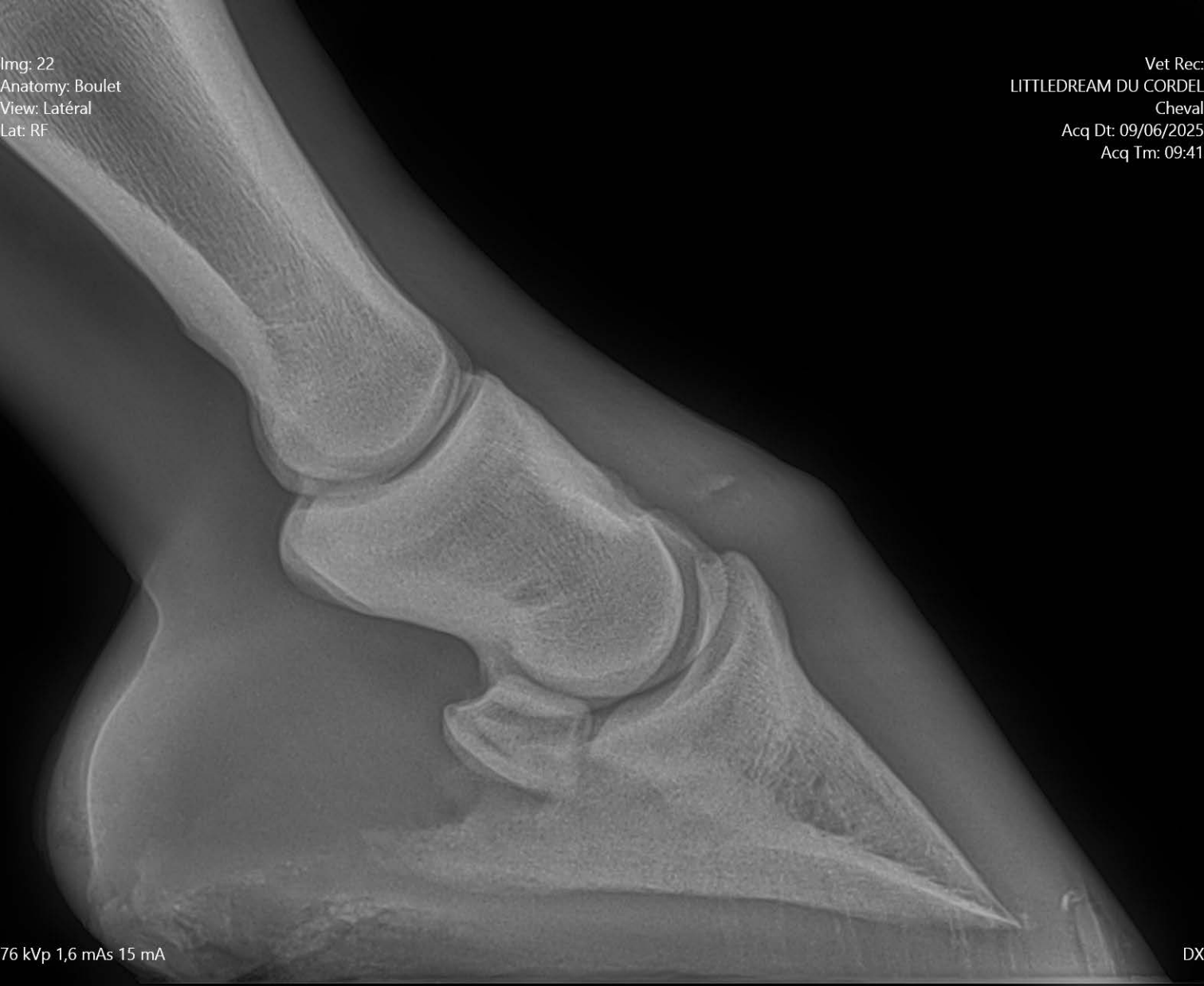

76 kVp 1,6 mAs 15 mA

DX

Img: 23
Anatomy: Boulet
View: Latéral
Lat: RF

Vet Rec:
LITTLEDREAM DU CORDEL
Cheval
Acq Dt: 09/06/2025
Acq Tm: 09:42



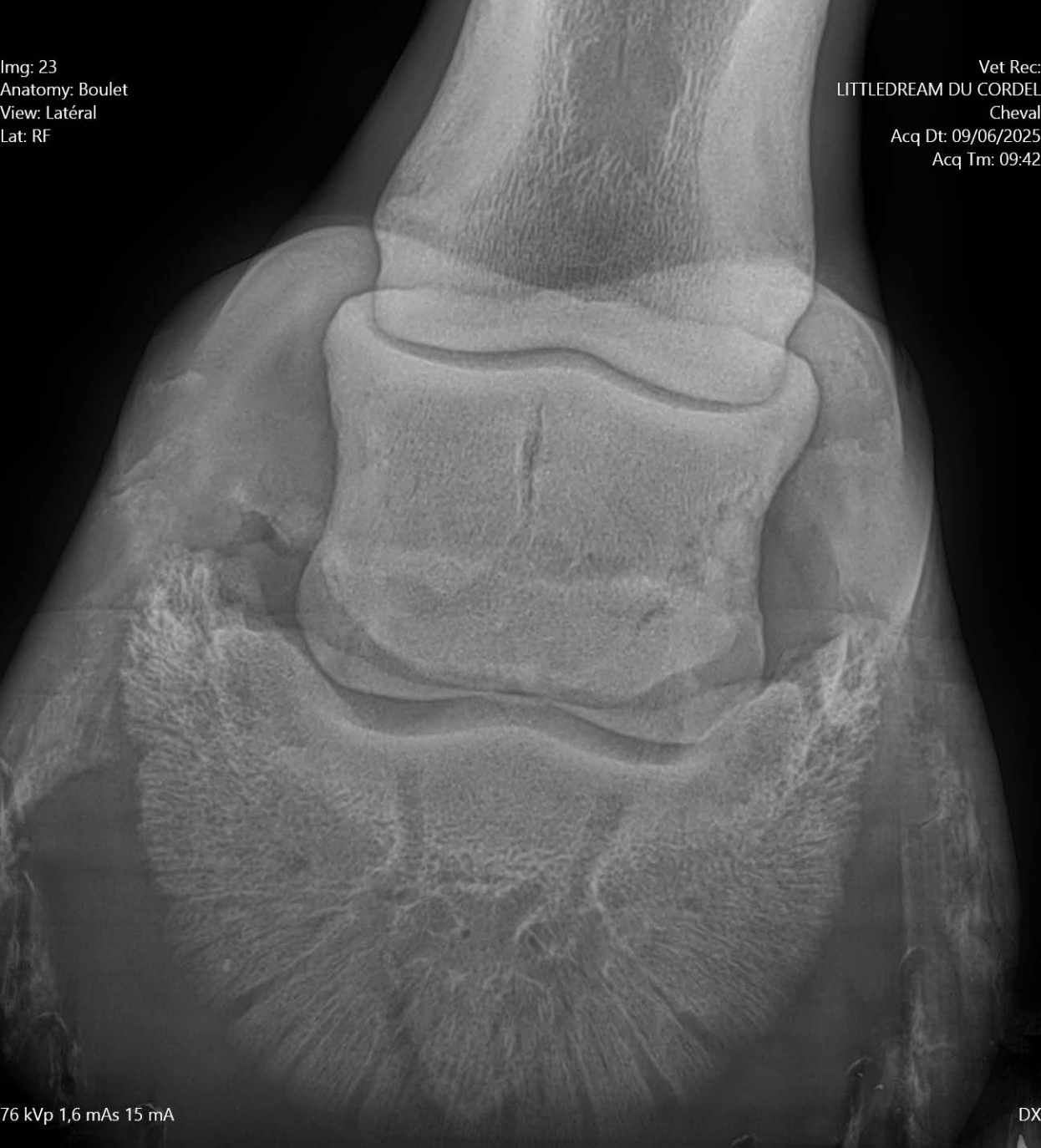

76 kVp 1,6 mAs 15 mA

DX

Img: 24
Anatomy: Boulet
View: Latéral
Lat: RF

Vet Rec:
LITTLEDREAM DU CORDEL
Cheval
Acq Dt: 09/06/2025
Acq Tm: 09:43

Img: 28
Anatomy: Rachis Cervical Ant
View: Latéral droit
Lat: U

Vet Rec:
LITTLEDREAM DU CORDEL
Cheval
Acq Dt: 09/06/2025
Acq Tm: 09:45

90 kVp 1 mAs 15 mA

DX

