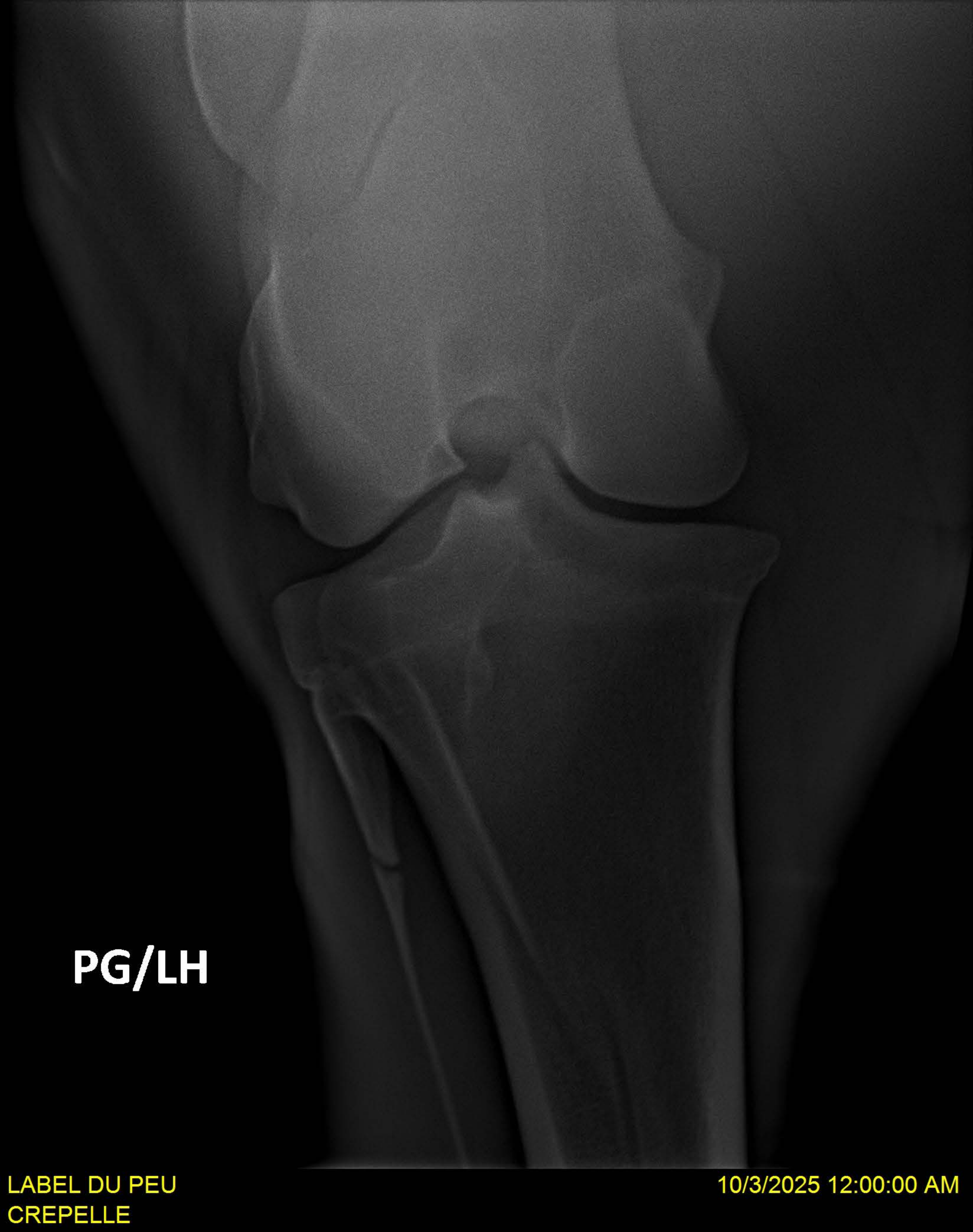
PG/LH



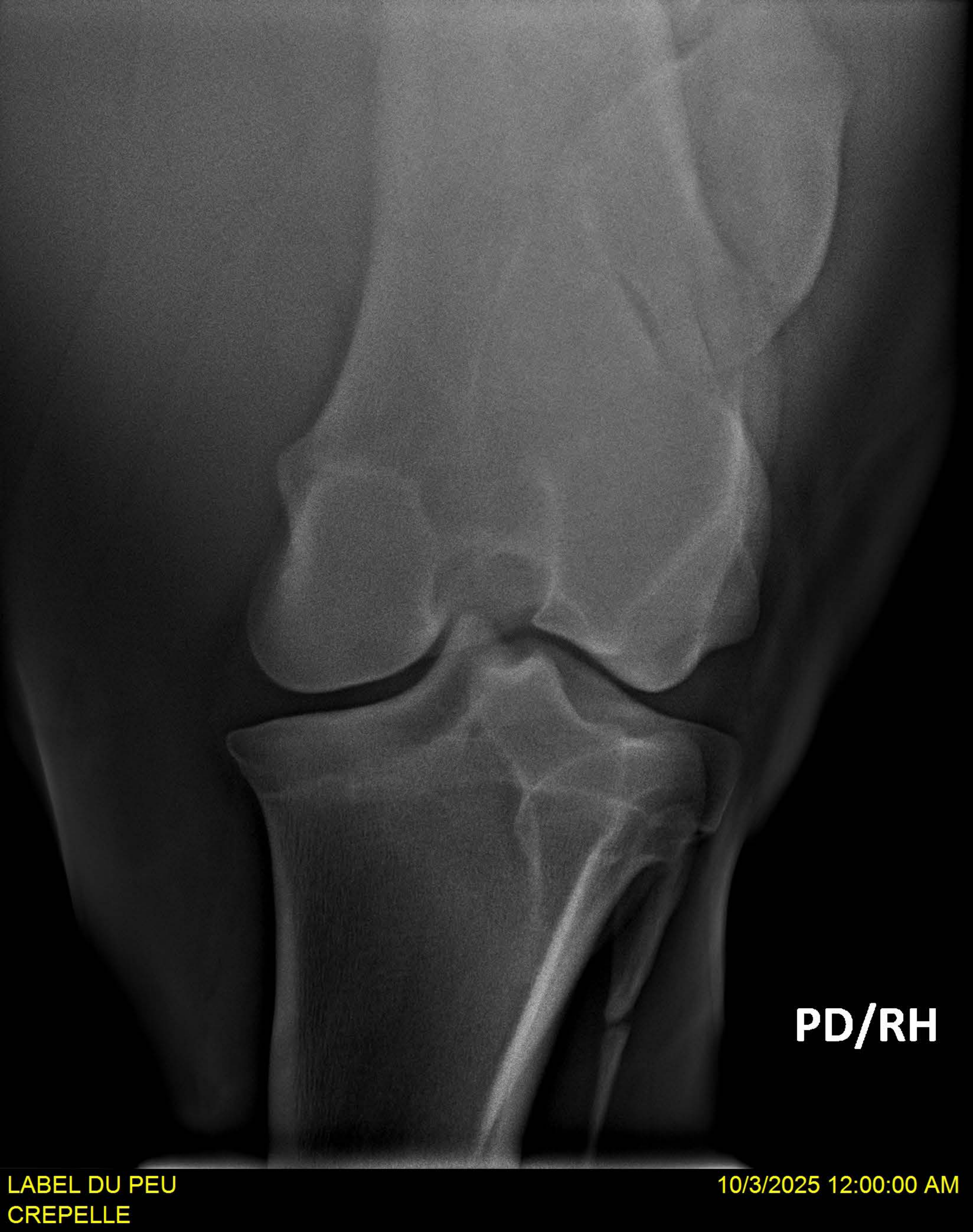

PD/RH

**LABEL DU PEU
CREPELLE**

10/3/2025 12:00:00 AM

AG/LF



AD/RF

AG/LF

AG/LF

AG/LF



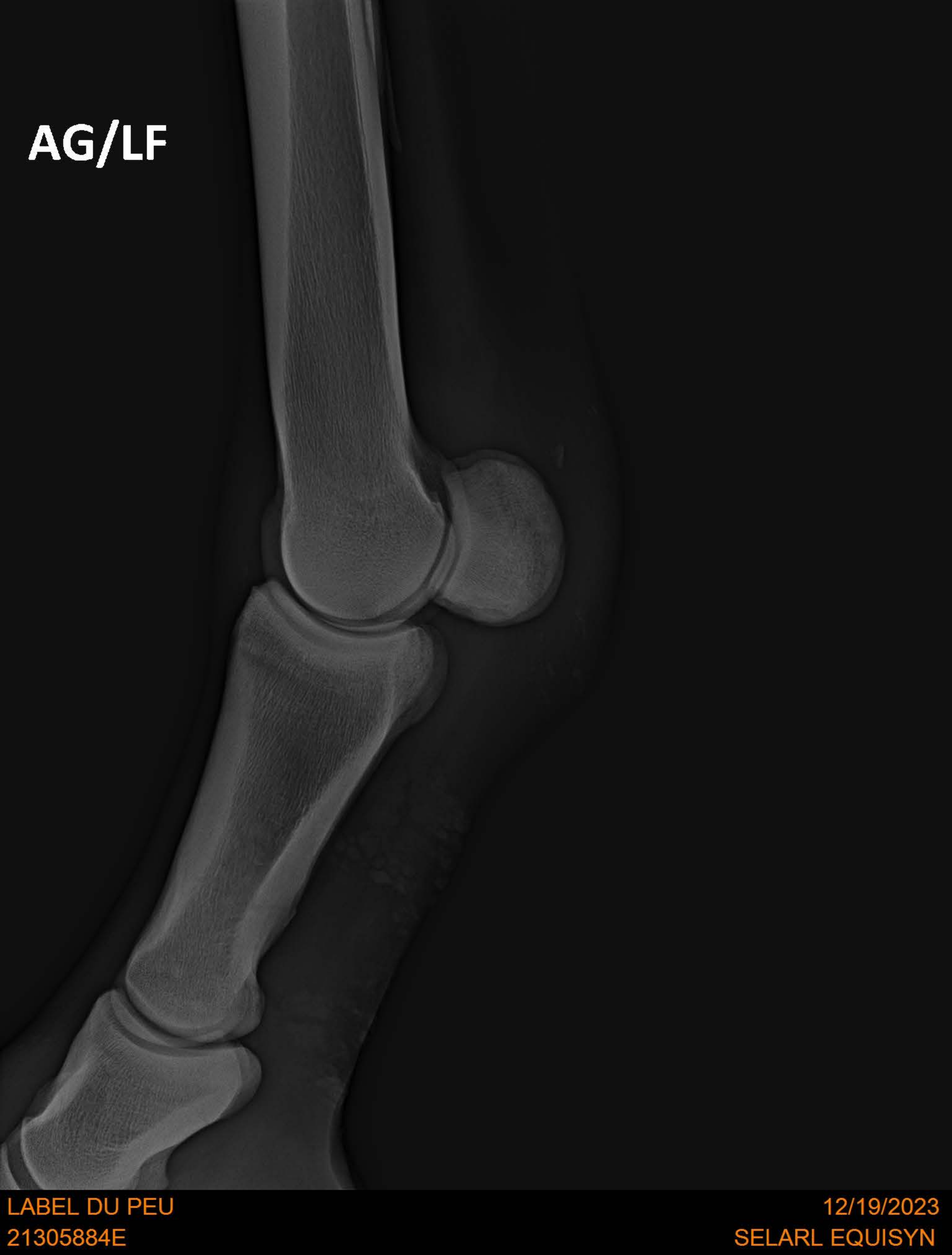

AG/LF

PG/LH



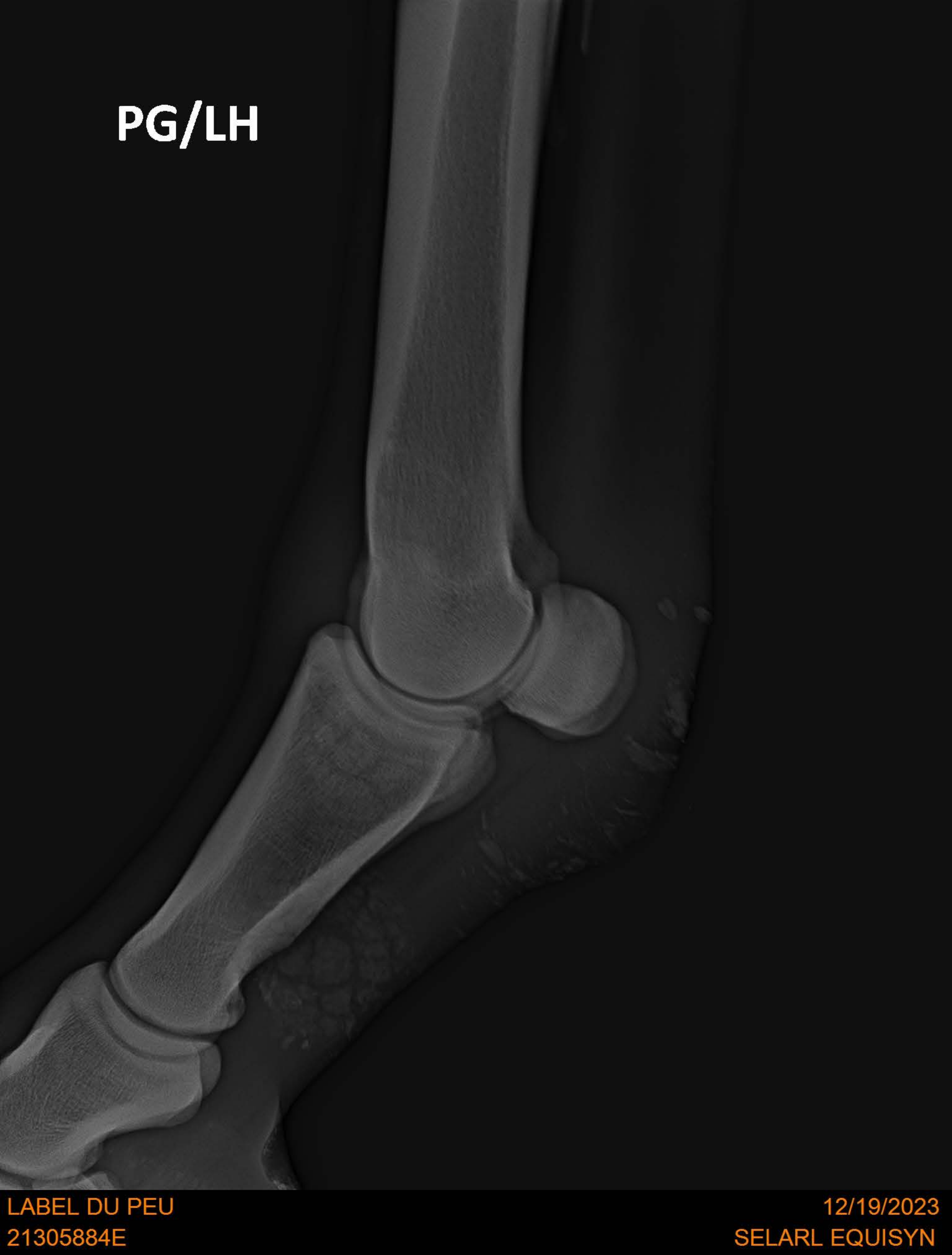

PG/LH



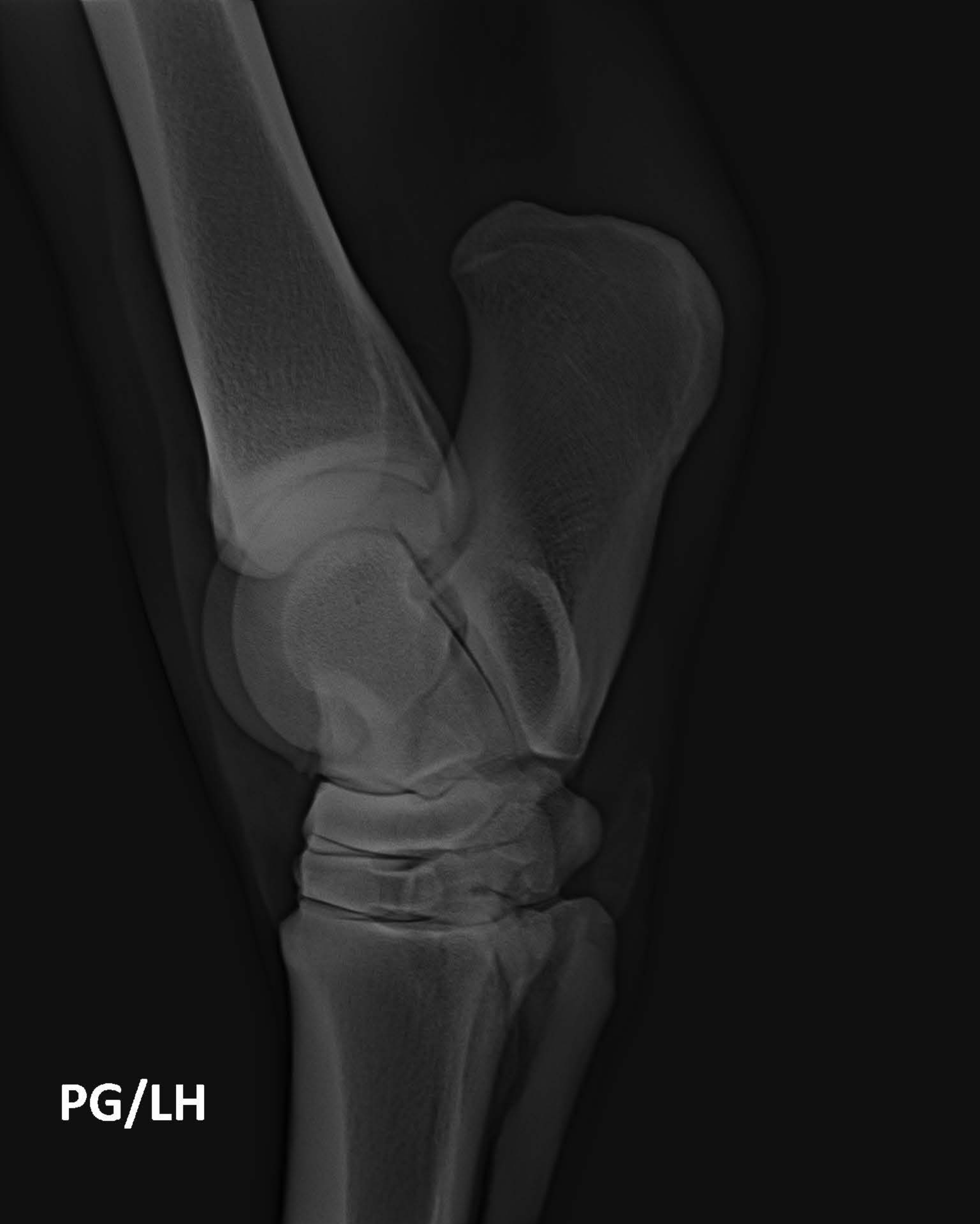

PG/LH

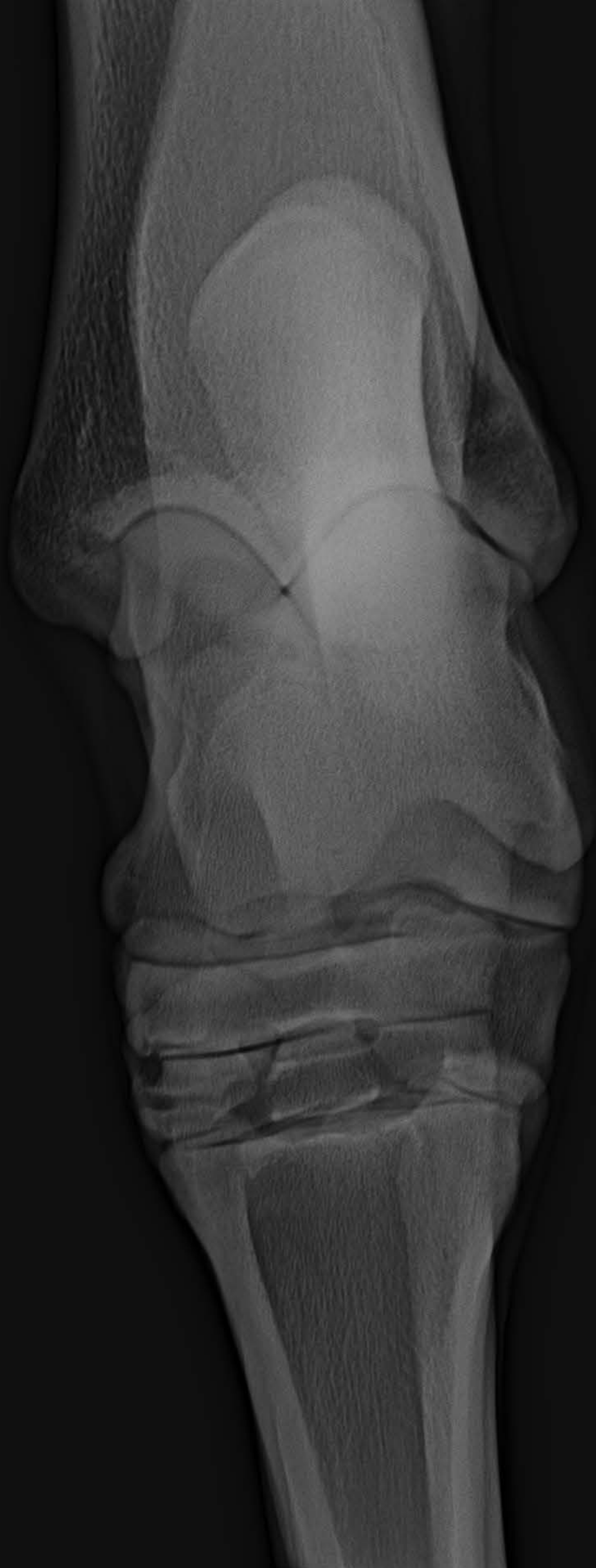

PG/LH



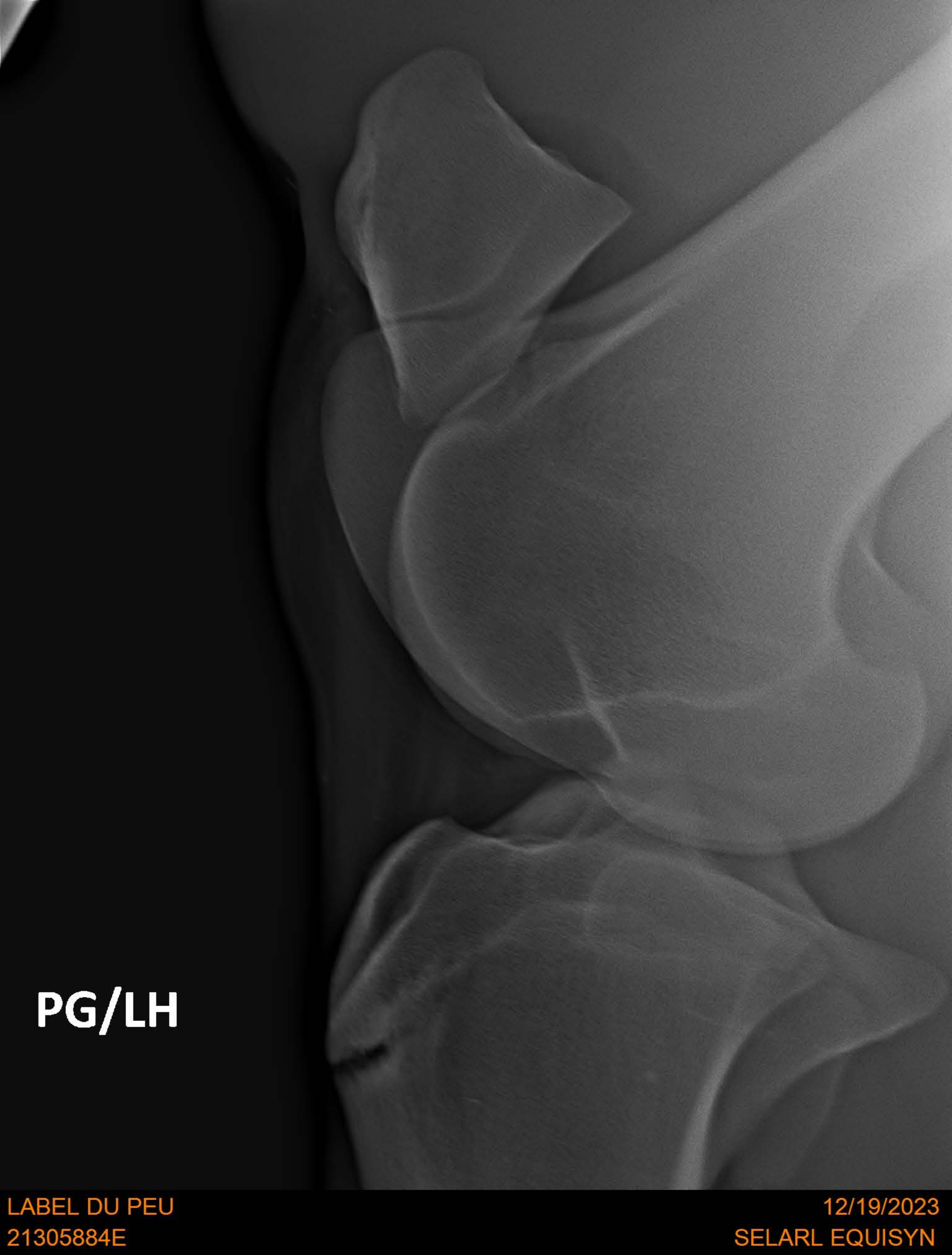

PG/LH

PG/LH

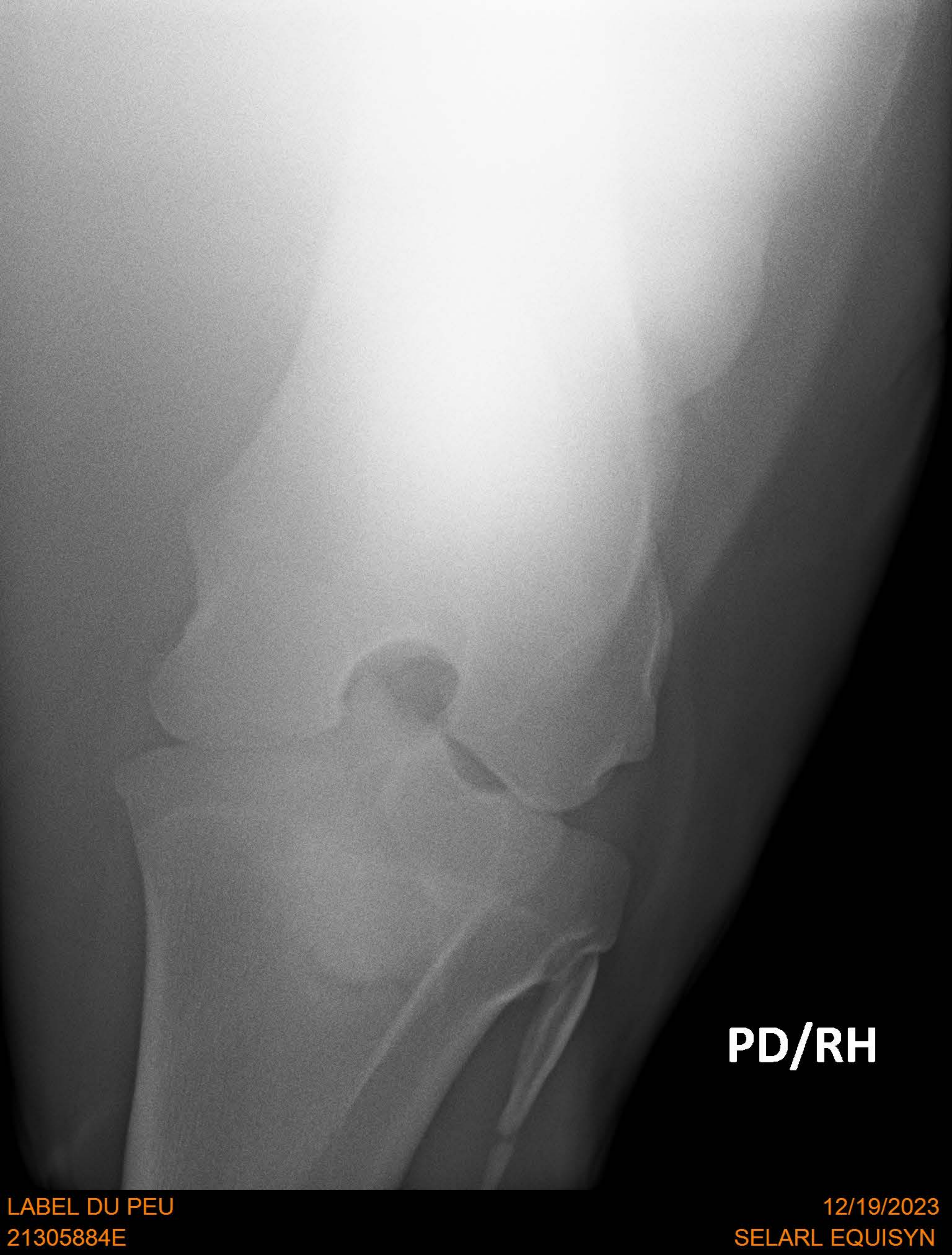

PD/RH



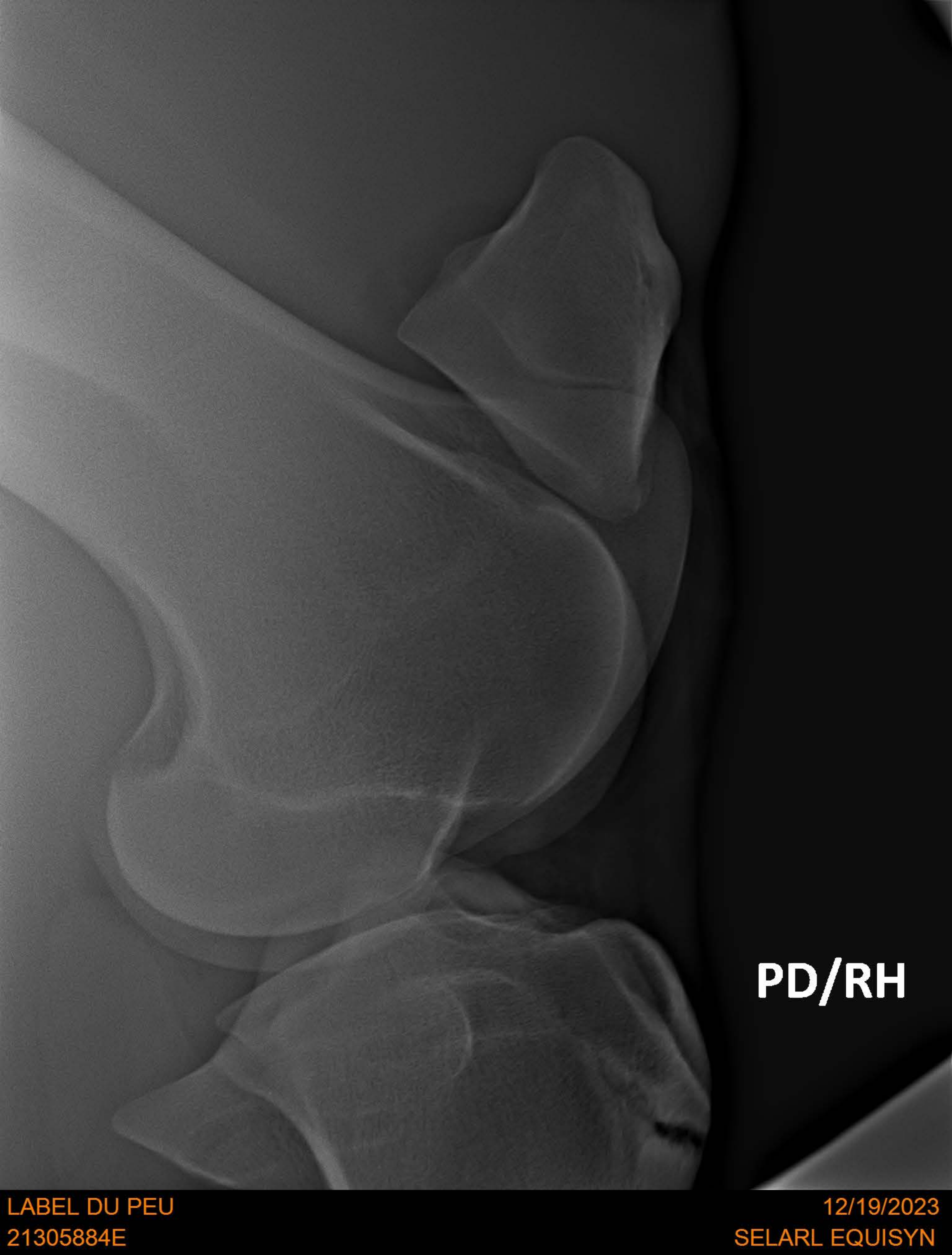

PD/RH







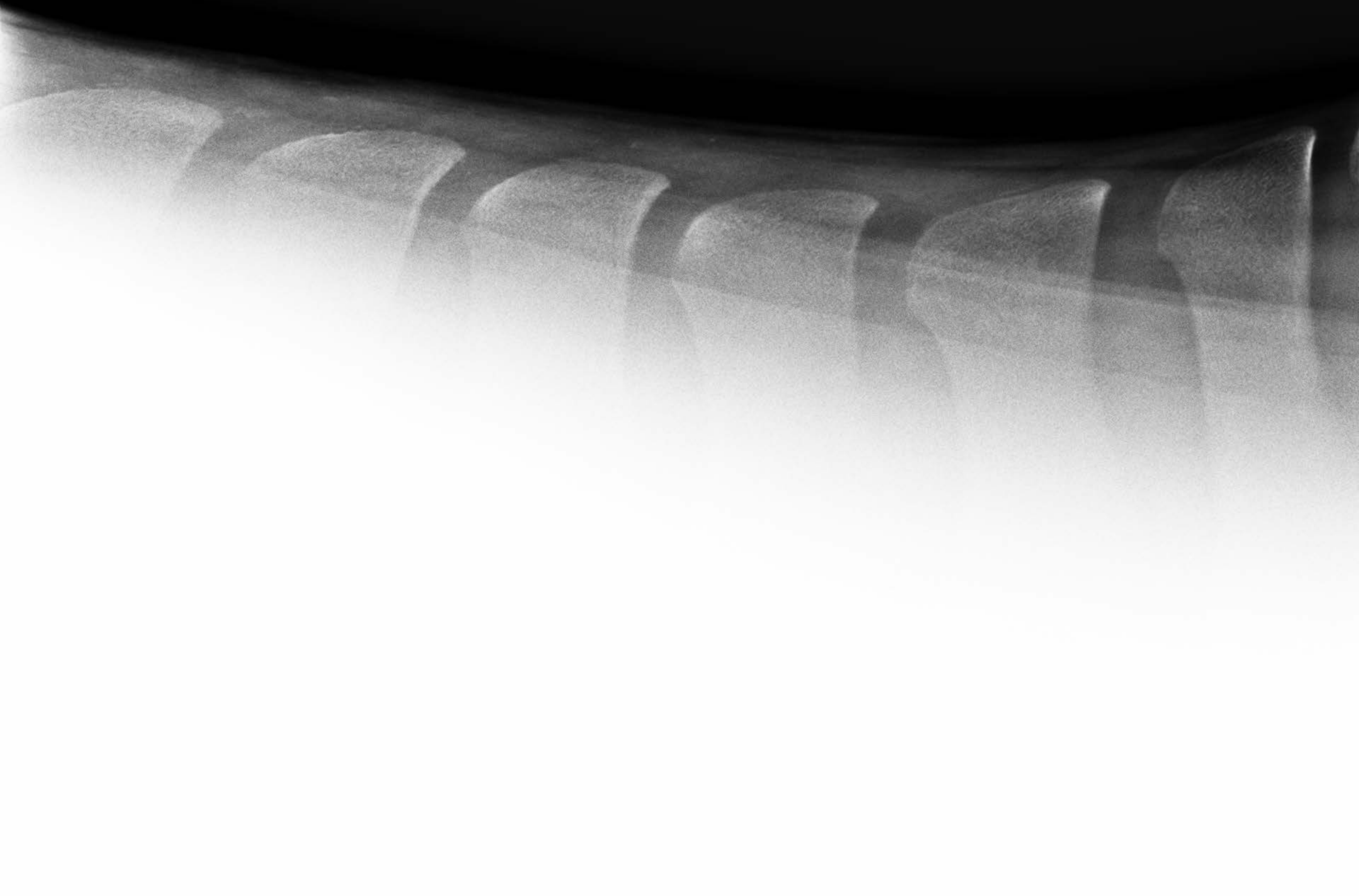

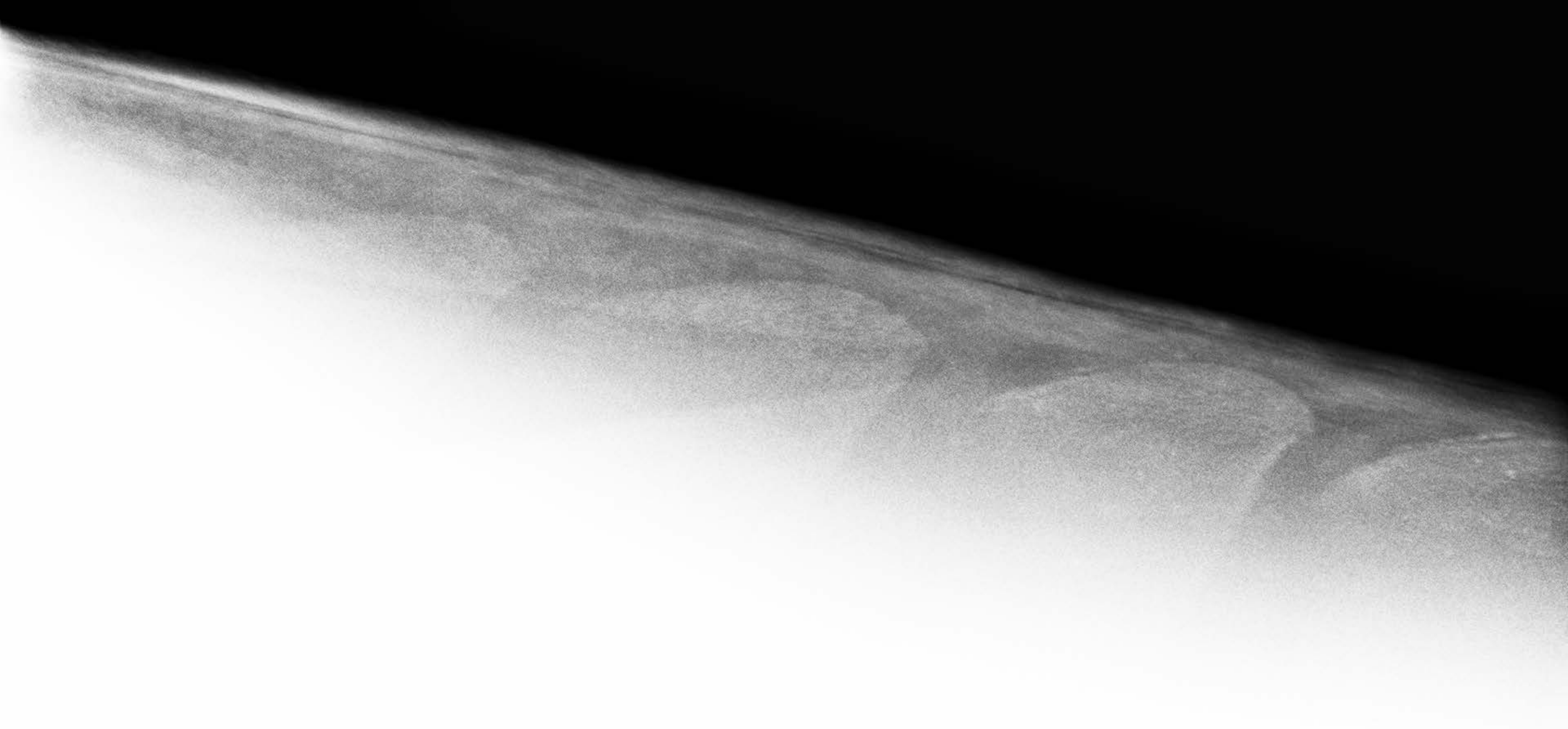

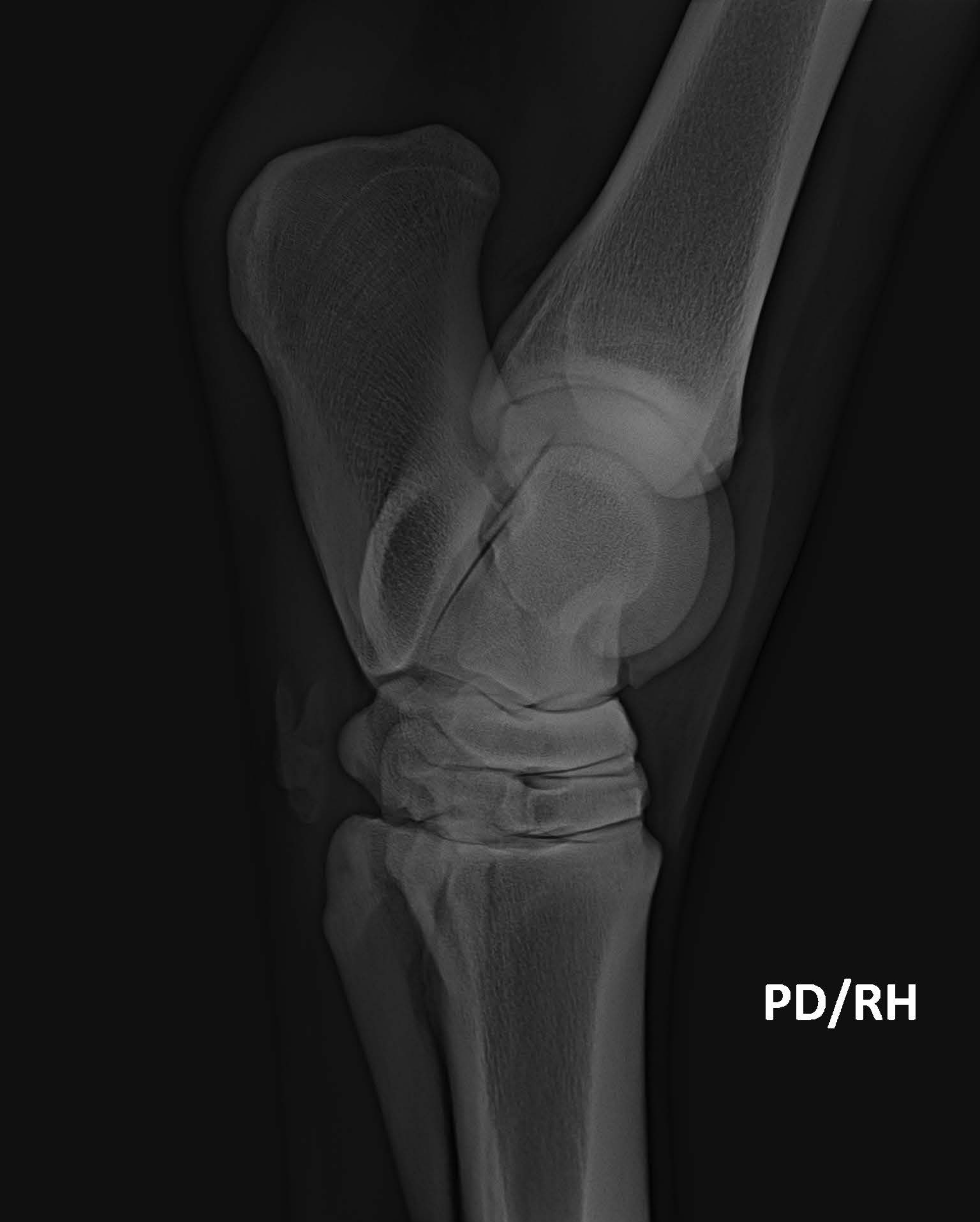

PD/RH

PD/RH



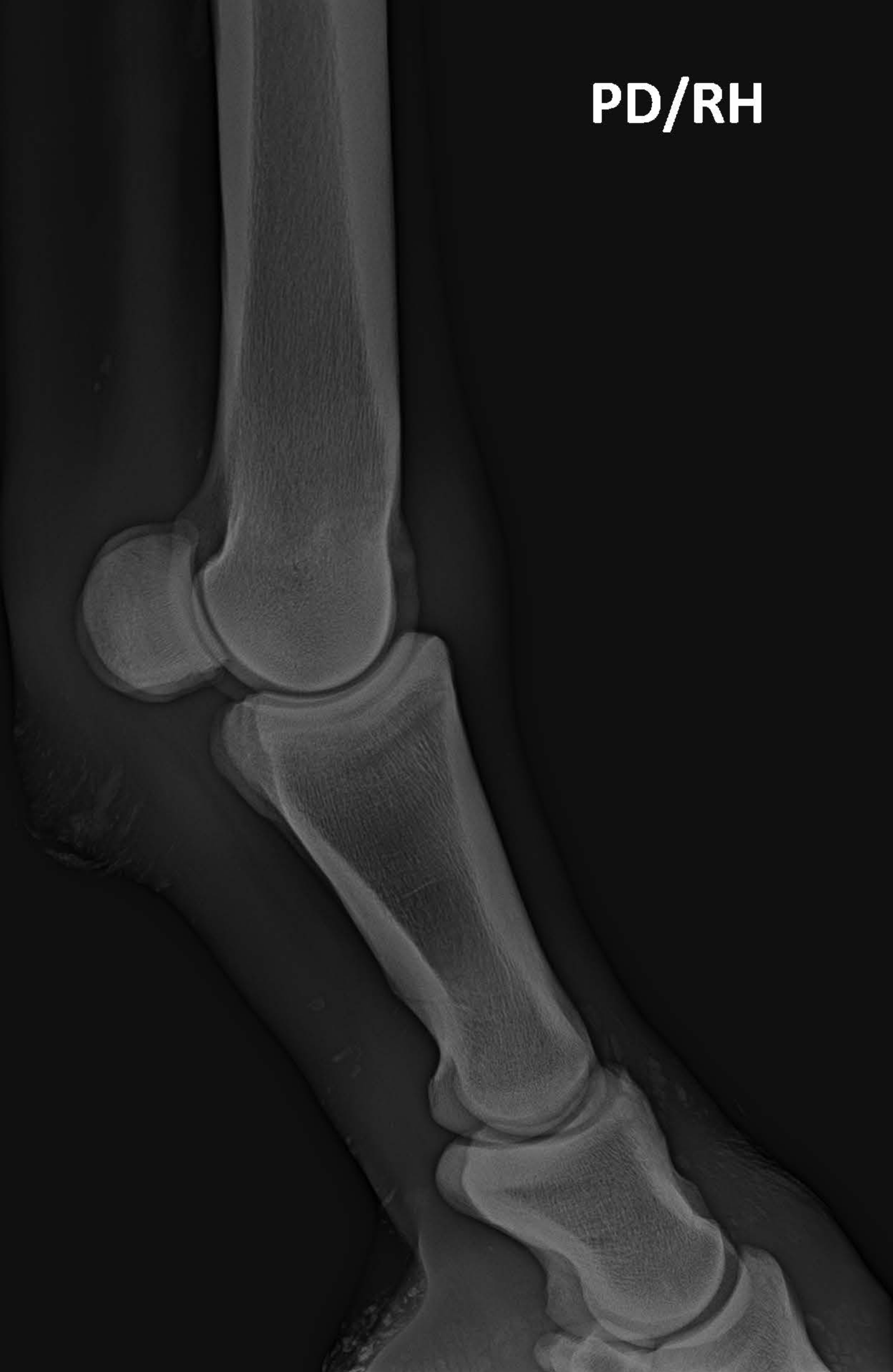

PD/RH





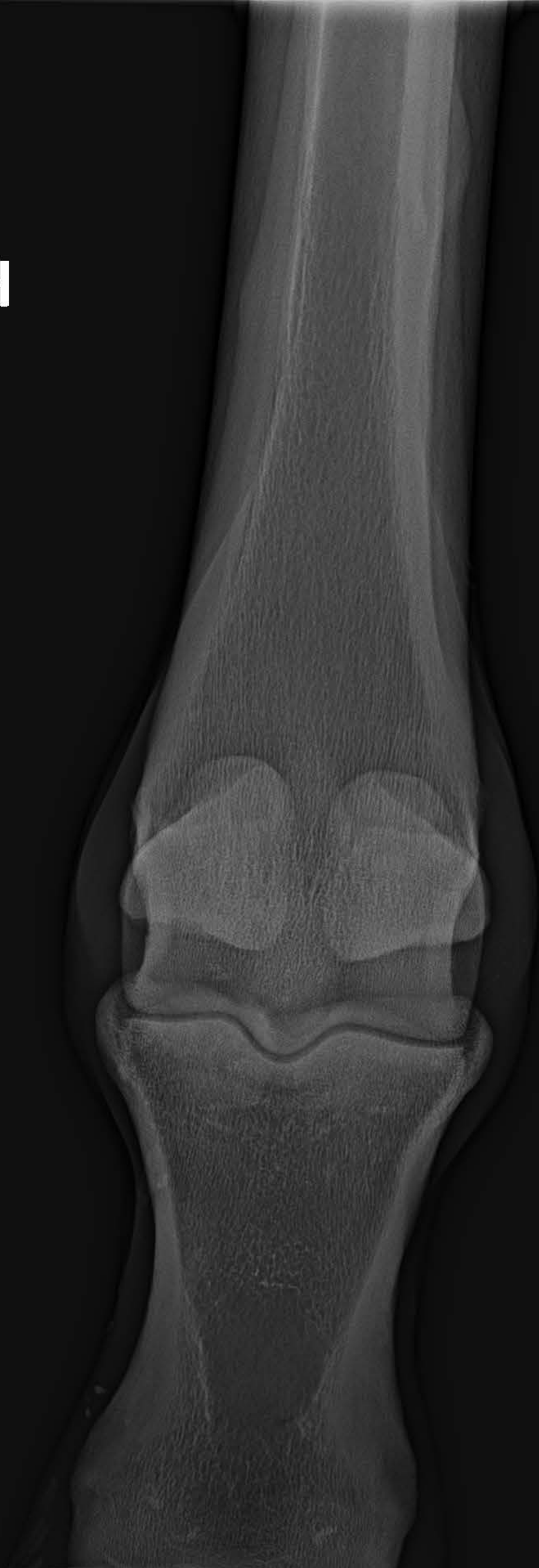

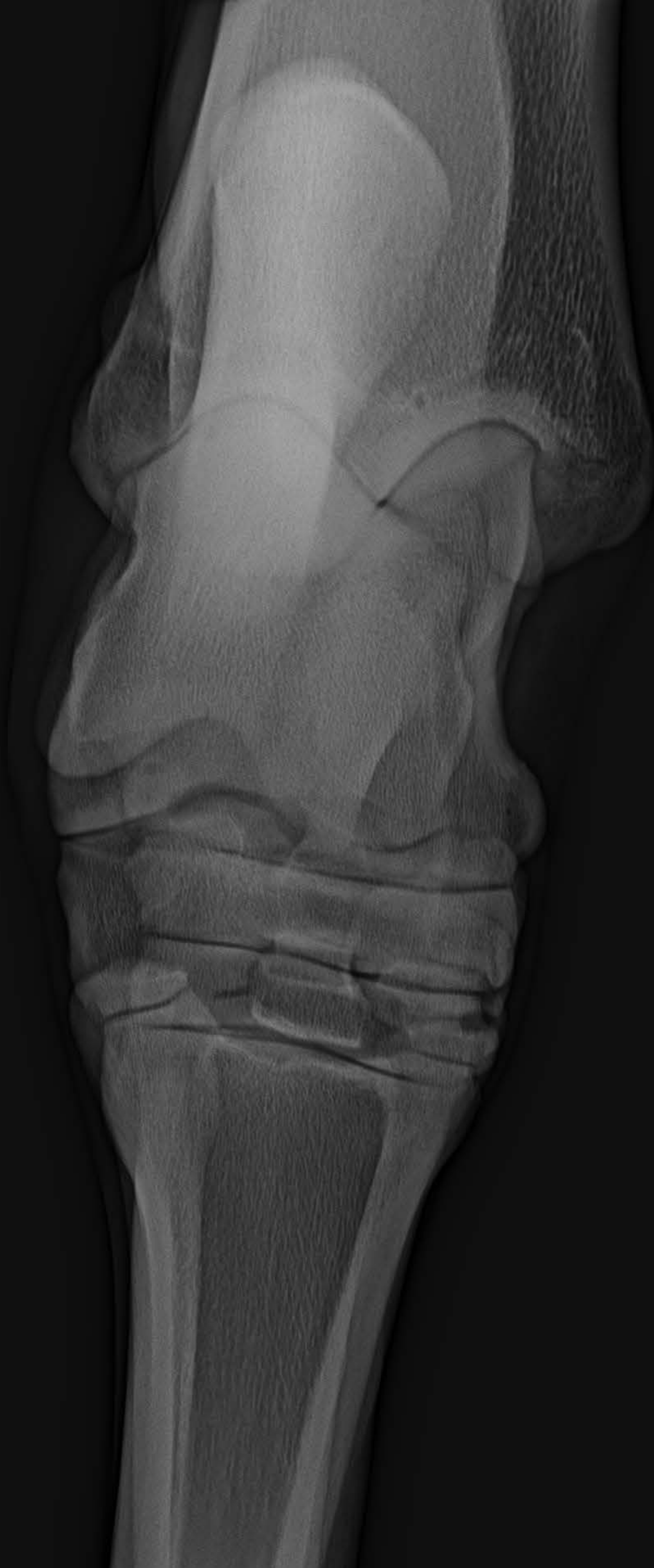

PD/RH

AD/RF

AD/RF



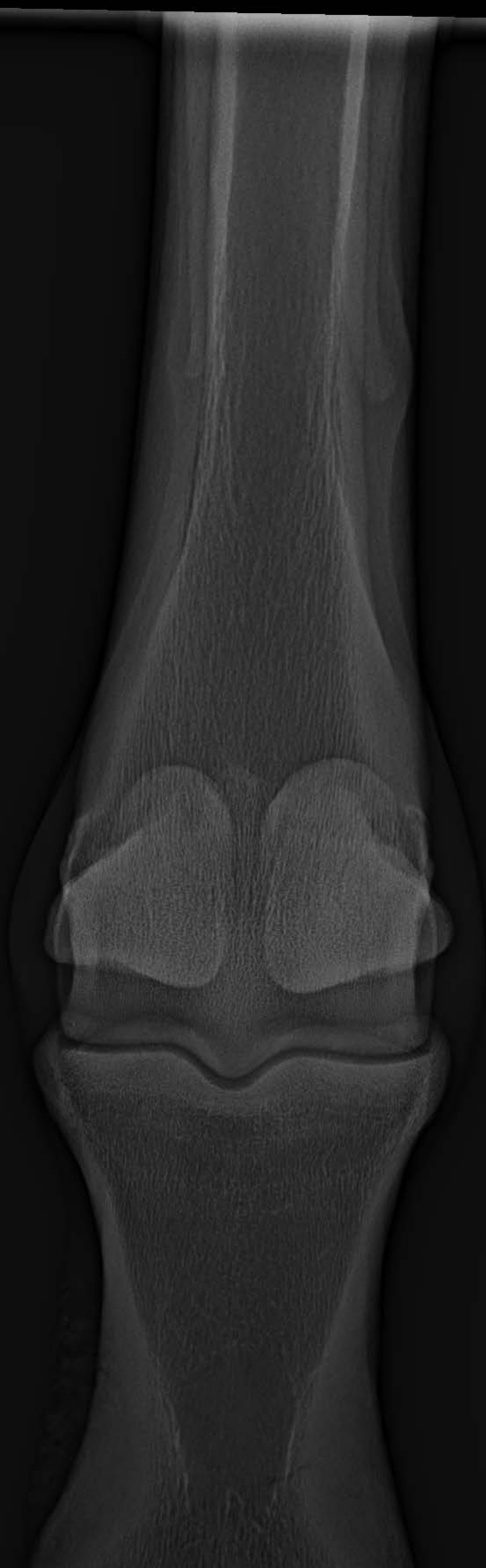

AD/RF





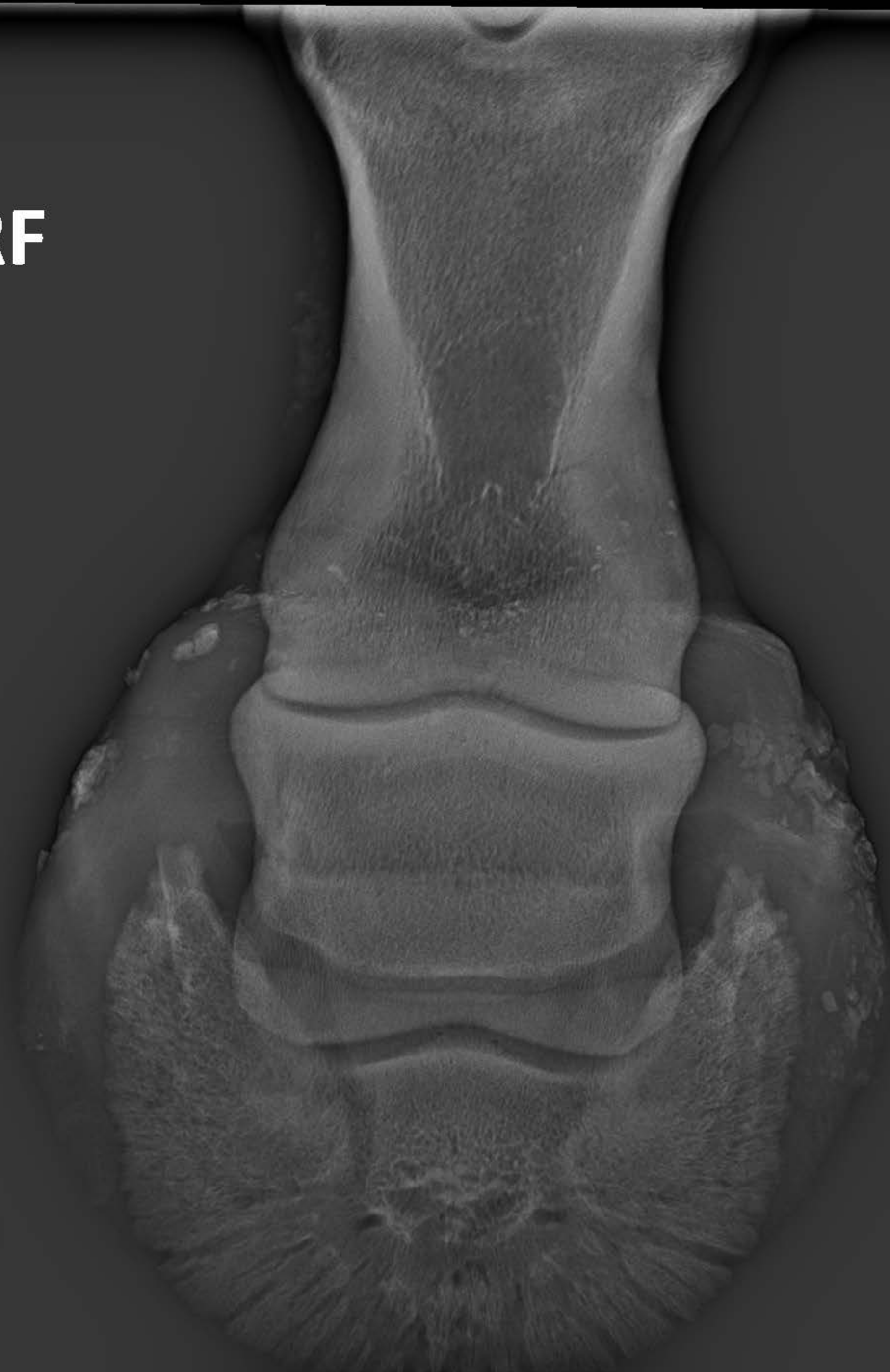

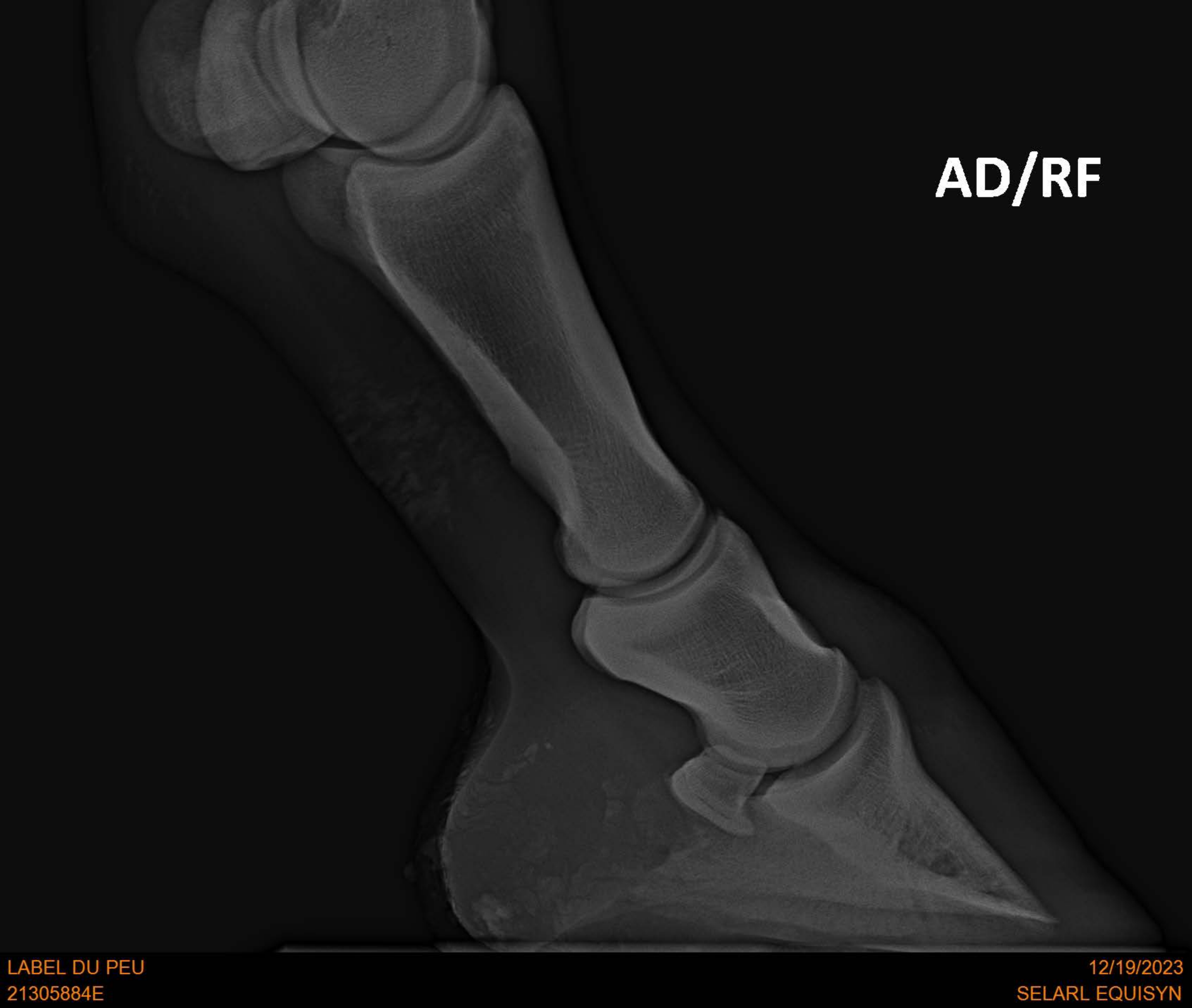

AD/RF

This is a grayscale radiograph showing the bones of a right equine forelimb in an anteroposterior (AD) view. The image displays the humerus, radius, and ulna, with the carpal bones visible at the base of the limb. The bones are well-defined against a dark background.